



Get Clarity On Generics

Cost-Effective CT & MRI Contrast Agents



**FRESENIUS
KABI**

WATCH VIDEO

AJNR

β -Trace Protein as a Potential Biomarker for CSF-Venous Fistulas

Ian T. Mark, Waleed Brinjikji, Jeremy Cutsforth-Gregory, Jared T. Verdoorn, John C. Benson, Ajay A. Madhavan and Jeff W. Meeusen

This information is current as of August 25, 2025.

AJNR Am J Neuroradiol published online 24 August 2024
<http://www.ajnr.org/content/early/2025/01/16/ajnr.A8476>

β -Trace Protein as a Potential Biomarker for CSF-Venous Fistulas

Ian T. Mark, Waleed Brinjikji, Jeremy Cutsforth-Gregory, Jared T. Verdoorn, John C. Benson, Ajay A. Madhavan, and Jeff W. Meeusen



ABSTRACT

BACKGROUND AND PURPOSE: Accurately identifying patients with CSF-venous fistulas (CVF) causing spontaneous intracranial hypotension, is a diagnostic dilemma. This conundrum underscores the need for a CVF biomarker to help select who should undergo an invasive myelogram for further diagnostic work-up. β -trace protein (BTP) is the most abundant CNS-derived protein in the CSF and, therefore, is a potential venous biomarker for CVF detection. The purpose of our study was to measure venous BTP levels as a potential CVF biomarker.

MATERIALS AND METHODS: We prospectively enrolled 14 patients with CVFs and measured the BTP in venous blood samples from the paraspinal veins near the CVF and compared those levels with those in the peripheral blood. Myelograms used initially to identify the CVF were evaluated for technique, CVF laterality, CVF level, and the venous drainage pattern. Patient sex and age and symptom duration were also collected. Brain MR images were reviewed for Bern scores. We also measured the peripheral blood BTP levels in 20 healthy controls.

RESULTS: In patients with CVF, the mean BTP level near the CVF was 54.5% higher (0.760 [SD, 0.673] mg/L versus 0.492 [SD, 0.095] mg/L; $P = .069$) compared with peripheral blood. Nine (64.3%) patients with CVFs had a higher paraspinal BTP level than peripheral BTP level. The 20 control patients had a higher mean peripheral BTP level of 0.720 (SD, 0.191) mg/L compared with patients with CVF ($P < .001$).

CONCLUSIONS: We found that venous blood at the site of the CVF had higher BTP values compared with peripheral blood in most but not all patients with CVF. This finding may reflect the intermittent leaking nature of CVF. Additionally, we found that patients with CVF had a lower peripheral blood BTP level compared with healthy controls. BTP requires further evaluation as a potential CVF biomarker.

ABBREVIATIONS: BTP = β -trace protein; CTM = CT myelogram; CVF = CSF-venous fistula; DSM = digital subtraction myelography; SIH = spontaneous intracranial hypotension

Spontaneous intracranial hypotension (SIH) can present with debilitating-but-nonspecific symptoms such as headaches, dizziness, and behavioral changes overlapping with frontotemporal dementia.¹ While numerous brain MR imaging findings are associated with SIH,^{2,3} up to 20% of patients with SIH can have normal brain MR imaging findings.⁴ CSF-venous fistulas (CVFs),

abnormal connections between the spinal CSF and a paraspinal vein, are now recognized as a major cause of SIH. Unfortunately, CVFs are occult on conventional CT and MR imaging and require specialized myelography for detection.⁵⁻⁹

The absence of a reliable SIH biomarker presents 2 main diagnostic dilemmas. First, given the nonspecific symptoms and oftentimes subtle brain MR imaging findings, many patients with SIH are undiagnosed. Conversely, invasive myelography is performed in many patients who do not have a CVF or CSF leak found on the study. While myelography is a safe procedure, there is a risk of post-dural puncture headache¹⁰ and iatrogenic abnormal brain MR imaging findings.¹¹

The underlying pathophysiology of a CVF dictates that CSF, normally contained within the thecal sac or nerve sheath diverticulum, escapes across an abnormal connection into the paraspinal venous system. A potential CVF biomarker would need to have the ability to detect CSF in the venous blood. β -trace protein (BTP) is the second most common protein in the CSF after albumin and is the most abundant CNS-derived protein in the CSF.¹²

Received May 15, 2024; accepted after revision August 14.

From the Departments of Radiology (I.T.M., W.B., J.T.V., J.C.B., A.A.M.), Neurology (J.C.-G.), and Laboratory Medicine and Pathology (J.W.M.), Mayo Clinic, Rochester, Minnesota.

Each of the authors contributed to all categories established by the International Committee of Medical Journal Editors including conception and design or acquisition of data or analysis and interpretation of data, drafting the article or revising it critically for important intellectual content, final approval of the version to be published, and agreement to be accountable for all aspects of the work in ensuring that questions related to the accuracy or integrity of any part of the work are appropriately investigated and resolved.

Please address correspondence to Ian Mark, MD, Department of Radiology, Mayo Building, 2-50W, Rochester, MN 55905; e-mail: Mark.Ian@mayo.edu; @iantmark; @mayoradiology; @mayoclinicneuro

Indicates open access to non-subscribers at www.ajnr.org

<http://dx.doi.org/10.3174/ajnr.A8476>

SUMMARY

PREVIOUS LITERATURE: CVFs are occult on conventional CT and MRI and require an invasive myelogram for diagnosis. While clinical symptoms and brain MRI findings can suggest a spinal CSF leak, further development of objective data to help guide patient management is needed.

KEY FINDINGS: We found that most but not all patients with CVFs had higher BTP levels in the venous blood at the site of the CVF compared with peripheral blood. This finding may reflect the intermittent leaking nature of CVF. Additionally, we found that peripheral blood BTP levels were lower in patients with CVF compared with healthy controls.

KNOWLEDGE ADVANCEMENT: This study presents the use of BTP as a potential biomarker for CVF.

The purpose of this study was to measure venous BTP level as a potential biomarker for CVF.

MATERIALS AND METHODS

Following institutional review board approval, we prospectively enrolled (May to September, 2023) patients with CVF identified on myelography. All myelograms were obtained and read by a neuroradiologist in our spine intervention group who focuses on SIH. Each CVF was subsequently confirmed by an additional neuroradiologist who specializes in SIH (I.T.M.). Myelogram details were recorded including technique, CVF laterality, CVF level, and venous drainage pattern. The electronic health record was reviewed for the patient's sex and age and symptom duration. Pre-embolization brain MR imaging was reviewed for Bern scores.² All patients underwent transvenous catheter embolization for treatment of their CVFs (Fig 1).¹³ During the procedure, but before embolization, we attempted to obtain 2 venous blood samples (1–2 mL each) near the CVF. The first sample of venous blood was taken from a radicular vein at the level of the CVF. Given the complex paraspinal venous anatomy and CVF drainage, the azygos vein 1–2 vertebral bodies downstream from the CVF was sampled. Generally, venous blood was collected from a radicular vein first, followed by the azygos vein,

followed by the peripheral blood. The higher BTP value between the paraspinal vein and azygos vein samples was used as the CVF blood sample.

A sample of venous blood was collected from the groin access site as the peripheral blood sample. All venous samples were tested for levels of BTP using nephelometry.¹² Venous BTP gradients (BTP level of the blood near the CVF divided by the BTP level in the peripheral blood) were compared by CVF laterality (right versus left) and by level (upper cervicothoracic versus lower thoracic spine).

Peripheral venous blood samples were also tested for BTP in 20 healthy controls. In addition to BTP, age and sex were recorded for the control population. Descriptive statistics in addition to basic analysis (mean, median, SD) including *P* value cutoffs of .05 were used for analysis.

RESULTS

Fourteen patients with CVFs were enrolled and had venous blood tested for BTP. Eight (57%) were women. The mean age was 58 years (range, 40–71 years). Patient-specific data including CVF laterality and level, as well as individual Bern scores, are listed in the Table. The mean Bern score was 6 (range, 0–9; median, 8). The mean symptom duration was 29 months (range, 1–168

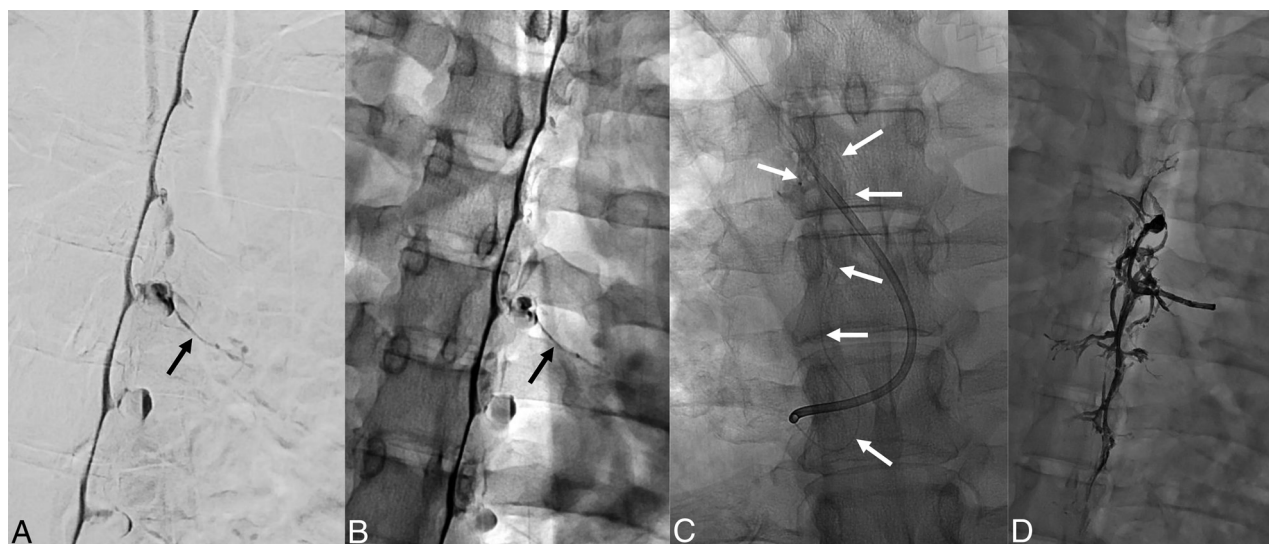

FIG 1. Patient with a right T5 CVF (black arrows) shown on DSM images (subtracted, A, and unsubtracted, B). Procedural image during transvenous embolization (C) shows a guiding catheter in the superior vena cava and azygos vein with a microcatheter (arrows) accessing the veins draining the CVF. Postembolization image (D) shows the hyperdense Onyx (Medtronic) cast.

Patient-specific data organized by ascending BTP gradients

CVF Side	CVF Level	Bern Score	Imaging Technique	CVF BTP (mg/L)	Peripheral BTP (mg/L)	BTP Gradient	Symptom Duration (mo)
L	T8	8	PCD-CTM	0.367	0.459	0.80	6
R	T6	0	DSM	0.571	0.631	0.90	4
L	T7	2	DSM/CB-CTM	0.496	0.544	0.91	24
L	T12	8	PCD-CTM	0.461	0.472	0.98	4
R	T4	4	PCD-CTM	0.397	0.397	1.00	60
R	T6	8	CB-CTM	0.534	0.503	1.06	21
R	T5	6	DSM	0.531	0.489	1.09	168
R	T7	6	EID-CTM	0.615	0.551	1.12	8
L	T9	1	PCD-CTM	0.476	0.414	1.15	36
L	C8	9	PCD-CTM	0.593	0.417	1.42	36
R	T7	9	PCD-CTM	0.480	0.291	1.65	1
R	T9	3	DSM	0.914	0.496	1.84	12
R	T8	8	DSM	1.240	0.627	1.98	8
L	T11	8	DSM/EID-CTM	2.960	0.595	4.97	12

Note:—CB indicates conebeam; PCD, photon-counting detector; EID, energy-integrating detector; L, left; R, right.

months). Excluding 1 patient who had 14 years of symptoms, the mean symptom duration was 18 months.

The mean CVF BTP level was 0.760 mg/L (SD, 0.673 mg/L), which was 54.5% higher than the mean peripheral BTP level of 0.492 mg/L (SD, 0.095 mg/L) but not a statistically significant difference ($P = .069$). Nine (64.3%) patients had a higher CVF than peripheral BTP level. We were unable to collect paraspinal venous blood in 3 patients secondary to slow flow. Azygos blood was collected in all patients. In the 11 patients with venous samples from both radicular and azygos veins, the azygos vein had a higher BTP level in 6 patients (54.5%). This likely reflects the normal complexity of the paraspinal venous drainage system. One patient with a negative BTP gradient (peripheral BTP > CVF BTP) had complex CVF drainage, including to a lateral muscular branch that was not sampled in addition to drainage to the radicular veins and azygos system. The CVF drainage patterns were predominantly the external vertebral venous plexus in 10 patients (71.4%) and predominantly the internal vertebral venous plexus in 2 patients (14.3%). Two patients (14.3%) had mixed internal vertebral venous plexus and external vertebral venous plexus drainage, one of which also involved a lateral muscular venous branch. Our sample size was too limited to draw conclusions regarding the venous drainage patterns and venous BTP levels.

There was no significant difference in BTP gradients between CVFs that occurred at T6 and above and below T6 (mean, 1.63 versus 1.35 mg/L; $P = .64$) nor was there a difference between left- and right-sided CVF (mean, 1.71 versus 1.33 mg/L; $P = .60$). Patients with low-probability brain MR imaging findings (Bern score ≤ 2) had a lower mean BTP gradient compared with high probability brain MR imaging findings (Bern score ≥ 5), 0.99 and 1.67 mg/L, respectively, but this was not statistically significant ($P = .15$).

Of the 20 control patients, 9 (45%) were men. The mean age was 47.9 years (SD, 21.4 years). The mean serum BTP level was 0.720 mg/L (SD, 0.191 mg/L). The difference between the peripheral blood samples in the patients with CVF and the control patients was statistically significant ($P < .001$).

DISCUSSION

We measured venous BTP levels in patients with CVF and found that most but not all patients had higher BTP levels in veins near

the CVF compared with the peripheral blood. Additionally, we measured peripheral venous blood in patients with CVF and found that they had lower BTP levels compared with healthy controls. BTP is the most common CNS-derived protein in the CSF and was, therefore, assessed as a biomarker for the presence of CSF in venous blood. Our work evaluated the venous BTP level as a potential biomarker for CVF.

β -2 transferrin is the most common test used in the United States to confirm the presence of CSF in nasal or ear secretions in patients suspected of having a skull base CSF leak. There are several limitations that prohibit β -2 transferrin from serving as a blood test for CVF. First, available β -2 transferrin assays are not reliable in the presence of blood.¹⁴ Additionally, the commonly used test for β -2 transferrin cannot detect low concentrations and is not quantitative.¹⁵ BTP, in contrast, is measured with nephelometry, which can assess blood samples and quantify even low levels of the target analyte and has been previously used to evaluate fluid for CSF otorrhea and rhinorrhea.^{12,15} While BTP is primarily a CNS-derived protein, other organs including the heart, testes, and prostate have also been found to produce BTP.¹⁶ Therefore, low levels of BTP in the peripheral blood are expected in patients who do not have a CVF. BTP can be systemically elevated in other conditions, including end-stage renal disease,¹⁷ which none of our patients had.

The first purpose of our study was to evaluate venous BTP levels at multiple sites. We hypothesized that BTP, originating in the CSF, should be higher near the CVF compared with the peripheral blood, where it is less concentrated. Our study found that blood near CVF had a higher BTP concentration compared with peripheral blood in 64.3% of patients. The negative BTP gradient (higher BTP in peripheral blood) in the remaining patients could be due to slow or intermittent leakage of CSF. Our group has previously studied CVF temporal characteristics and found that CVFs are intermittently seen on digital subtraction myelography (DSM).¹⁸ Callen et al¹⁹ performed a similar study using CT myelogram (CTM) and also found that CVFs are intermittently seen. Therefore, the 35.7% of patients whose CVF BTP level was lower compared with peripheral blood could be due to lack of CSF leakage at the time of venous sampling. Resisted inspiration

simultaneously increases CSF pressure while decreasing venous pressure²⁰ and has been shown to help visualize CVF on myelography,²¹ but we did not provide patients with consistent breathing instructions during our study.

The second aim of our study was to determine if peripheral venous BTP levels in patients with CVFs are different compared with those in healthy controls. We anticipated that venous BTP, a CNS-derived protein, would be elevated in patients with CVF compared with healthy controls. We found that peripheral venous BTP levels had a statistically significant difference; however, patients with CVF had lower BTP levels compared with healthy controls. The reason is unknown. Recent work by Wolf et al^{22,23} has shown that patients with SIH have altered CSF flow at the level of C2–C3, with increased downward velocities. Our recent work²⁴ has also highlighted the downward craniocaudal CSF flow in spinal CSF leaks causing SIH as a possible differentiating factor from skull base CSF leaks. The altered CSF flow in SIH could conceivably pool BTP in the dependent lumbosacral spine. The CSF escaping through the CVF, most commonly in the thoracic spine, could have lower BTP levels than normal states.

Our study had limitations, most notable being the small sample size. Our study measured BTP in only 14 patients with CVF and should be expanded in future studies. We included 20 control patients; however, our mean BTP level of 0.720 (SD 0.19) mg/L was similar to that in previous studies that measured peripheral blood BTP: 0.69 (SD, 0.33) mg/L,²⁵ 0.59 (SD, 0.23) mg/L,²⁶ and 0.59 (SD, 0.11) mg/L.²⁷ Our study had additional limitations in that the healthy controls did not have MR imaging or myelography to assess findings of SIH or CVF; however, they did not have a medical history to suggest SIH. A final limitation of the study includes the complex venous anatomy of the paraspinal veins. We cannot be certain that the radicular vein used for sampling was the primary drainage pathway for the CVF; therefore, we accounted for this uncertainty by collecting blood from the azygos vein as well. Future directions to study would not only include a larger number of patients but also assess the clinical significance of BTP levels related to patient symptoms, myelogram findings, and patient outcomes.

CONCLUSIONS

Our study measured venous blood BTP levels as a potential CVF biomarker. We found that 64.3% of patients had higher venous BTP levels near the CVF relative to the peripheral blood. The intermittent leaking nature of a CVF may explain the lack of elevated BTP in blood near the CVF in one-third of patients. Additionally, we found that patients with CVFs had lower peripheral blood BTP levels compared with healthy controls. BTP requires further evaluation as a potential CVF biomarker.

Disclosure forms provided by the authors are available with the full text and PDF of this article at www.ajnr.org.

REFERENCES

- Callen AL, Timpone VM, Schwertner A, et al. **Algorithmic multimodality approach to diagnosis and treatment of spinal CSF leak and venous fistula in patients with spontaneous intracranial hypotension.** *AJR Am J Roentgenol* 2022;219:292–301 [CrossRef Medline](#)
- Dobrocky T, Grunder L, Breiding PS, et al. **Assessing spinal cerebrospinal fluid leaks in spontaneous intracranial hypotension with a scoring system based on brain magnetic resonance imaging findings.** *JAMA Neurol* 2019;76:580–87 [CrossRef Medline](#)
- Benson JC, Madhavan AA, Mark IT, et al. **Likelihood of discovering a CSF leak based on intracranial MRI findings in patients without a spinal longitudinal extradural collection: a new probabilistic scoring system.** *AJNR Am J Neuroradiol* 2023;44:1339–44 [CrossRef Medline](#)
- D'Antona L, Jaime Merchan MA, Vassiliou A, et al. **Clinical presentation, investigation findings, and treatment outcomes of spontaneous intracranial hypotension syndrome: a systematic review and meta-analysis.** *JAMA Neurol* 2021;78:329–37 [CrossRef Medline](#)
- Schievink WI, Moser FG, Maya MM. **CSF-venous fistula in spontaneous intracranial hypotension.** *Neurology* 2014;83:472–73 [CrossRef Medline](#)
- Kim DK, Brinjikji W, Morris PP, et al. **Lateral decubitus digital subtraction myelography: tips, tricks, and pitfalls.** *AJNR Am J Neuroradiol* 2020;41:21–28 [CrossRef Medline](#)
- Madhavan AA, Cutsforth-Gregory JK, Brinjikji W, et al. **Diagnostic performance of decubitus photon-counting detector CT myelography for the detection of CSF-venous fistulas.** *AJNR Am J Neuroradiol* 2023;44:1445–50 [CrossRef Medline](#)
- Madhavan AA, Cutsforth-Gregory JK, Benson JC, et al. **Conebeam CT as an adjunct to digital subtraction myelography for detection of CSF-venous fistulas.** *AJNR Am J Neuroradiol* 2023;44:347–50 [CrossRef Medline](#)
- Cordeiro de Macedo Pontes Í, Leão Edelmuth DG, Takahara S, et al. **CT myelography: how to do it.** *Radiographics* 2024;44:e230088 [CrossRef Medline](#)
- Kapan A, Waldhör T, Schiffler T, et al. **Health-related quality of life, work ability and disability among individuals with persistent post-dural puncture headache.** *J Headache Pain* 2024;25:64 [CrossRef Medline](#)
- Mark IT, Dillon WP, Richie MB, et al. **MRI findings after recent image-guided lumbar puncture: the rate of dural enhancement and subdural collections.** *AJNR Am J Neuroradiol* 2022;43:784–88 [CrossRef Medline](#)
- Meco C, Oberascher G, Arrer E, et al. **Beta-trace protein test: new guidelines for the reliable diagnosis of cerebrospinal fluid fistula.** *Otolaryngol Head Neck Surg* 2003;129:508–17 [CrossRef Medline](#)
- Brinjikji W, Madhavan A, Garza I, et al. **Clinical and imaging outcomes of 100 patients with cerebrospinal fluid-venous fistulas treated by transvenous embolization.** *J Neurointerv Surg* 2024 June 27. [Epub ahead of print] [CrossRef Medline](#)
- Görögh T, Rudolph P, Meyer JE, et al. **Separation of beta2-transferrin by denaturing gel electrophoresis to detect cerebrospinal fluid in ear and nasal fluids.** *Clin Chem* 2005;51:1704–10 [CrossRef Medline](#)
- Schnabel C, Di Martino E, Gilsbach JM, et al. **Comparison of beta2-transferrin and beta-trace protein for detection of cerebrospinal fluid in nasal and ear fluids.** *Clin Chem* 2004;50:661–63 [CrossRef Medline](#)
- White CA, Ghazan-Shahi S, Adams MA. **β -Trace protein: a marker of GFR and other biological pathways.** *Am J Kidney Dis* 2015;65:131–46 [CrossRef Medline](#)
- Lousa I, Reis F, Beirão I, et al. **New potential biomarkers for chronic kidney disease management: a review of the literature.** *Int J Mol Sci* 2020;22:43 [CrossRef Medline](#)
- Mark I, Madhavan A, Oien M, et al. **Temporal characteristics of CSF-venous fistulas on digital subtraction myelography.** *AJNR Am J Neuroradiol* 2023;44:492–95 [CrossRef Medline](#)
- Callen AL, Fakhri M, Timpone VM, et al. **Temporal characteristics of CSF-venous fistulas on dynamic decubitus CT myelography: a retrospective multi-institution cohort study.** *AJNR Am J Neuroradiol* 2023;45:100–04 [CrossRef Medline](#)

20. Mark IT, Amans MR, Shah VN, et al. **Resisted inspiration: a new technique to aid in the detection of CSF-venous fistulas.** *AJNR Am J Neuroradiol* 2022;43:1544–47 [CrossRef Medline](#)
21. Kranz PG, Malinzak MD, Gray L, et al. **Resisted inspiration improves visualization of CSF-venous fistulas in spontaneous intracranial hypotension.** *AJNR Am J Neuroradiol* 2023;44:994–98 [CrossRef Medline](#)
22. Wolf K, Luetzen N, Mast H, et al. **CSF flow and spinal cord motion in patients with spontaneous intracranial hypotension: a phase contrast MRI study.** *Neurology* 2023;100:e651–60 [CrossRef Medline](#)
23. Wolf K, Volz F, Lützen N, et al. **Non-invasive biomarkers for spontaneous intracranial hypotension (SIH) through phase-contrast MRI.** *J Neurol* 2024;271:4336–47 [CrossRef Medline](#)
24. Mark IT, Cutsforth-Gregory J, Luetmer PH, et al. **Skull base CSF leaks: potential underlying pathophysiology and evaluation of brain MR imaging findings associated with spontaneous intracranial hypotension.** *AJNR Am J Neuroradiol* 2024 Aug 5. [Epub ahead of print] [CrossRef Medline](#)
25. Bachmann G, Djenabi U, Jungehülsing M, et al. **Incidence of occult cerebrospinal fluid fistula during paranasal sinus surgery.** *Arch Otolaryngol Head Neck Surg* 2002;128:1299–302 [CrossRef Medline](#)
26. Arrer E, Meco C, Oberascher G, et al. **Beta-trace protein as a marker for cerebrospinal fluid rhinorrhea.** *Clin Chem* 2002;48:939–41
27. Reiber H, Walther K, Althaus H. **Beta-trace protein as sensitive marker for CSF rhinorrhea and CSF otorrhea.** *Acta Neurol Scand* 2003;108:359–62 [CrossRef Medline](#)