



Get Clarity On Generics

Cost-Effective CT & MRI Contrast Agents



FRESENIUS
KABI

WATCH VIDEO

AJNR

CT of acquired immunodeficiency syndrome.

E M Bursztyn, B C Lee and J Bauman

AJNR Am J Neuroradiol 1984, 5 (6) 711-714

<http://www.ajnr.org/content/5/6/711>

This information is current as
of August 14, 2025.

CT of Acquired Immunodeficiency Syndrome

Enrique M. Bursztyn¹
 Benjamin C. P. Lee
 James Bauman

Thirty patients with acquired immunodeficiency syndrome were examined by computed tomography. In addition to systemic disease, these patients had a variety of neurologic symptoms and signs. Cerebral toxoplasmosis (six cases) was generally manifested by ring-enhancing lesions with surrounding decreased attenuation. Lymphoma (one case) exhibited a solid enhancing nodule, and progressive multifocal leukoencephalopathy (two cases) showed periventricular decreased attenuation. Atrophy (15 cases) was very common and invariably indicated a poor prognosis; the autopsy examinations of the latter cases showed degeneration of gray and white matter with features similar to cytomegalic inclusion encephalitis and subacute sclerosing encephalopathy of measles.

In the spring of 1981, the Centers for Disease Control began to report in alarming numbers healthy homosexual men with infections and Kaposi sarcoma [1-3]. The etiology of this acquired immunodeficiency syndrome (AIDS) is unknown, but has since been reported increasingly outside the homosexual community, in intravenous drug abusers [4-6], Haitians [7], women who are not themselves drug abusers but have sexual contact with addicts [8], and hemophiliacs and other recipients of blood products [9]. Only pulmonary and gastrointestinal changes have been reported in the radiologic literature [10-26]. We are unaware of a comprehensive review of the central nervous system (CNS) manifestations in AIDS. Over the past 2 years we have had the opportunity to study computed tomographic (CT) scans of a number of such patients. It appears that, although a wide spectrum of changes is seen, certain appearances may be characteristic of this disorder. Our study is a report of such changes.

Materials and Methods

Thirty patients with the diagnosis of AIDS admitted to the New York Hospital and Memorial Sloan-Kettering Cancer Center were scanned on a GE 8800 or Technicare 2020 scanner; intravenous contrast material was administered in all cases. Patients were from 26-50 years of age: 22 were sexually active homosexuals, two were intravenous drug abusers who denied homosexuality, and six did not state sexual orientation. Most were admitted for evaluation of underlying malignancy and for overwhelming systemic *Pneumocystis carinii* and cytomegalic viral infections. The indications for CT evaluation were decreased mental status in 18 cases and confusion and changes in the level of consciousness in 12. CT lesions were confirmed by biopsy, autopsy, or clinical response to therapy (table 1).

Results

Six different types of CT abnormalities were observed (table 1):

1. Ring-enhancing lesions with surrounding low attenuation were seen in four cases; three cases had single lesions, one multiple. There was slight mass effect or mass effect disproportional to the size of the area of decreased attenuation

Received August 10, 1983; accepted after revision July 9, 1984.

¹ All authors: Department of Radiology, Memorial Sloan-Kettering Cancer Institute, and New York Hospital-Cornell Medical Center, 525 E. 68th St., New York, NY 10021. Address reprint requests to B. C. P. Lee.

AJNR 5:711-714, November/December 1984
 0195-6108/84/0506-0711
 © American Roentgen Ray Society

TABLE 1: Central Nervous System Findings in CT of AIDS

CNS Pathology (No. of Cases)	CT Findings (No.)	Confirmation by (No.):
Toxoplasmosis (6)	Enhancing lesion(s): single (3) and multiple (1) rings; solid (1); multiple, nonenhancing (1) White-matter low density: marked (3), moderate (2) Mass effect: relatively slight (3), none (2) Enhancing lesion: solid, single	Biopsy (4); autopsy (1)
Lymphoma (1)	No white-matter low density or mass effect	Biopsy*
Progressive multifocal leukoencephalopathy (2)	No enhancing lesions Periventricular white-matter low density No mass effect	Autopsy (2)
Atrophy (15)	Severe (3), moderate (8), and mild (4) cortical atrophy Dilated ventricles: slight (12), moderate (3)	Autopsy (6)†

* Combined toxoplasmosis and candidiasis on biopsy.

† One case showed features of subacute sclerosing parencephalitis.

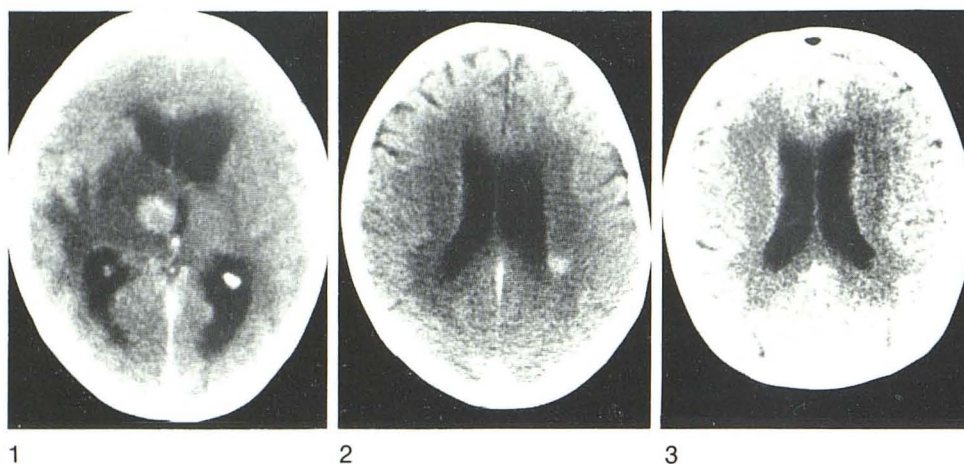

Fig. 1.—Toxoplasmosis (biopsy). CT scan with contrast enhancement. Deep, contrast-enhancing lesion with large surrounding low-density area and disproportionately slight compression of lateral and third ventricles.

Fig. 2.—Lymphoma (biopsy). CT scan with contrast enhancement. Periventricular enhancing lesion.

Fig. 3.—Progressive multifocal leukoencephalopathy (autopsy). CT scan without contrast enhancement. Extensive periventricular decreased density (80 H window width; 45 H level).

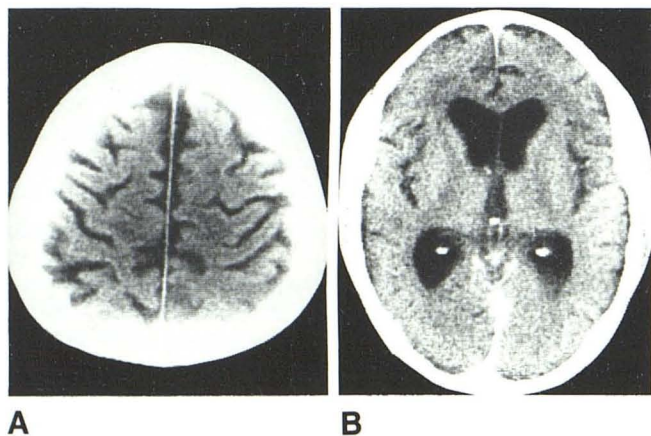

Fig. 4.—CT scans of cortical atrophy without contrast enhancement. A, Moderate cortical atrophy. B, Moderately dilated lateral ventricles.

(fig. 1). Biopsy confirmed toxoplasmosis in all cases.

2. Homogeneous enhancing nodular lesions were shown in two cases; biopsy confirmed lymphoma in one and *Toxoplasma* in the other (fig. 2).

3. Irregular low-density areas without enhancement were

shown in two cases; progressive multifocal leukoencephalopathy was confirmed by biopsy in one and by autopsy in the other (fig. 3).

4. Disseminated, small, multiple, low-density areas without enhancement were shown in one case, confirmed to be combined toxoplasmosis and candidiasis by biopsy.

5. Generalized cortical atrophy was seen in 15 cases. Five of these cases revealed atrophy at autopsy. One case showed massive degeneration of white and gray matter similar to that seen in subacute sclerosing encephalitis of measles encephalitis (fig. 4).

6. Other abnormalities: Subarachnoid hemorrhage was shown in one case with autoimmune thrombocytopenia. Cerebral arteriography showed a basilar artery aneurysm. A focal low-density area with dilation of the ventricle, probably secondary to an infarct, was shown in another case.

Discussion

Toxoplasmosis

AIDS patients are selectively immunocompromised, which renders them susceptible to numerous opportunistic pulmonary infections, such as *Pneumocystis carinii*, cytomegalovi-

rus, and toxoplasmosis. This is because of selective inhibition of T cell-mediated immunity, in which the inducer or helper subset of T lymphocytes is selectively impaired [12, 15, 18]. The ratio of inducer T cells to suppression (cytotoxic) T cells is reversed [15]. The cause of this phenomenon is unknown, but several causative agents have been postulated. There are current reports of other factors, such as haplotype HLA-DR5, that may be important in this disorder [18].

Pneumocystis carinii and *Toxoplasma gondii* infections are seldom reported in immunosuppressed patients with lymphoma, organ transplants, solid tumors, and collagen vascular disease [27–34]. In the brain the latter pathogen forms a necrotic mass lesion with encysted *T. gondii* within. Infection can be either from reactivation of the latent form when immunosuppression occurs or from introduction after eating raw or undercooked meat. Infection may also occur with oral administration of material contaminated with oocysts from cat feces. Regardless of the route of infection, toxoplasmic encephalitis in the immunocompromised host is debilitating and often fatal. All neurologic symptoms in all our cases included changes in mental status, and right-sided body neglect occurred in one.

Most biopsy-proved *Toxoplasma* in our series showed "ring-enhancing" lesions with associated low-density areas (fig. 1). Although this appearance is nonspecific [35] and may be from other lesions such as abscesses or tumors, slight or insignificant mass effect suggests that the low density is not from edema but from demyelination. We believe that this combination of well defined contrast-enhancing lesion with low attenuation and relatively slight mass effect may be characteristic of *Toxoplasma* in AIDS.

Progressive Multifocal Leukoencephalopathy

Progressive multifocal leukoencephalopathy has been reported in AIDS patients [36]. The clinical presentation is that of multiple neurologic disturbances such as mental changes, progressive dementia, clouding of consciousness, localized motor weakness, and visual impairment. Death usually occurs 1–18 months after the beginning of symptoms. This disease is from a papovavirus demonstrable by electron microscopy or specific immunofluorescent antibody studies [36]. In our cases poorly defined periventricular low density with ventricular dilation was observed (fig. 3), which is similar to the descriptions of this disorder in the literature. We did not observe changes in the pontocerebellar regions similar to those reported previously [36].

Lymphoma and Other Lesions

Lymphoma of the brain has been reported in AIDS [21]. The CT appearance in our case was that of a nonspecific enhancing nodule indistinguishable from tumors, infections, or multiple sclerosis (fig. 2) [19–21]. Subarachnoid hemorrhage found in our patient was nonspecific, although it could be postulated that the concurrent thrombocytopenia might have initiated the hemorrhage from an otherwise asymptomatic basilar artery aneurysm [37].

Atrophy

One of our most perplexing findings, and not reported before, was cortical atrophy, present in nearly one-half of our patients (fig. 4). All of our patients with this CT appearance were under the age of 30, were previously healthy, and had no reported predisposing factors, such as alcoholism, drug abuse, or repeated head trauma. The most common clinical symptom of rapidly progressive changes in mental status, dementia with occasional focal deficit, was indistinguishable from symptoms of progressive multifocal leukoencephalopathy or disseminated infections. The mechanism of this cerebral atrophy is unknown. On pathologic examinations, there was extensive involvement of both gray and white matter that consisted of sclerosis and demyelination, with no evidence of an inflammatory response. These appearances are similar to those found in cytomegalovirus encephalitis, but no such virus has been isolated to date. In addition, there is some similarity to subacute sclerosing encephalopathy of measles (Nielsen S, personal communication). The autopsies, all performed 2 weeks to 3 months after the CT examination, showed considerably more severe changes than the degree of atrophy seen on CT.

Conclusions

Clinical manifestations of CNS lesions in AIDS are nonspecific. CT determines not only the degree of such involvement but can often suggest the etiology. These CT changes may be extremely valuable in assisting in prognosis, in that cerebral atrophy is usually indicative of a fatal outcome within a few months.

Three CT appearances were apparent: (1) ring-enhancing lesions with surrounding low density and slight or disproportionately small mass effect are common with *Toxoplasma*; (2) poorly defined periventricular low density without mass effect is characteristic of progressive multifocal leukoencephalopathy; and (3) severe cortical atrophy in relatively young patients is common, reflects severe brain damage, and suggests an extremely poor prognosis.

ACKNOWLEDGMENTS

We thank the Neurology Service of New York Hospital and Memorial Sloan-Kettering Cancer Institute, in particular, David Sampson and William Snider for providing the clinical data of the patients; and Surl Nielsen and Carol Petito for biopsy and autopsy examinations.

REFERENCES

- Centers for Disease Control. *Pneumocystis pneumonia*—Los Angeles. *Morbidity and Mortality Weekly Report* 1981;30:250–252
- Centers for Disease Control. Kaposi sarcoma and *Pneumocystis pneumonia* among homosexual men—NYC and Calif. *Morbidity and Mortality Weekly Report* 1981;30:305–308
- Centers for Disease Control. A cluster of Kaposi sarcoma and *Pneumocystis carinii pneumonia* among homosexual male residents of LA and Orange counties, Calif. *Morbidity and Mortality Weekly Report* 1982;31:305–307
- Greene JB, Gurdip S, Lewin S, et al. *Mycobacterium avium intracellulare*: a cause of disseminated life threatening infection

- in homosexuals and drug abusers. *Ann Intern Med* 1982;97:539-546
5. Gold KD, Thomas L, Garret TJ. Aggressive Kaposi sarcoma in a heterosexual drug addict (correspondence). *N Engl J Med* 1982;37:498
 6. Auerbach DM, Bennett JV, Brachman PS, et al. Epidemiologic aspects of the current outbreak of Kaposi sarcoma in and opportunistic infections. *N Engl J Med* 1982;306:248-252
 7. Centers for Disease Control. Opportunistic infections and Kaposi sarcoma among Haitians in the U.S. *Morbidity and Mortality Weekly Report* 1982;31:353-361
 8. Masur H, Michelis MA, Wormser GP, Greene JB. Opportunistic infections in previously healthy women. *Ann Intern Med* 1982;97:533-539
 9. Desforges JF. AIDS and preventive treatment in hemophilia. *N Engl J Med* 1983;308:94-95
 10. Gottlieb MS, Schroff R, Schanker HM, et al. *Pneumocystis carinii* pneumonia and mucosal candidates in previously healthy homosexual men. *N Engl J Med* 1981;305:1427-1430
 11. Masur H, Michelis MA, Greene JB, et al. An outbreak of community acquired *Pneumocystis carinii* pneumonia. *N Engl J Med* 1981;305:1431-1437
 12. Siegal DP, Carlos-Lopez, Hammer GS, et al. Severe acquired immunodeficiency in male homosexuals manifested by chronic perianal ulcerative herpes simplex lesions. *N Engl J Med* 1981;305:1439-1443
 13. Friedman-Klein AE, Laubenstein LJ, Rubinstein P, et al. Disseminated Kaposi sarcoma in homosexual men. *Ann Intern Med* 1982;96:693-700
 14. Mildvan D, Mathur UL, Enlow RW, et al. Opportunistic infections and immune deficiency in homosexual men. *Ann Intern Med* 1982;96:700-704
 15. Kornfeld H, Vandestowe RA, Lange M, Reddy MM, Grieco MH. T-lymphocyte subpopulations in homosexual men. *N Engl J Med* 1982;307:729-731
 16. Durack DT. Opportunistic infections and Kaposi's sarcoma in homosexual men (editorial). *N Engl J Med* 1981;305:1465-1467
 17. Follansbee SE, Busch DF, Wofsy CB, et al. An outbreak of *Pneumocystis carinii* pneumonia in homosexual men. *Ann Intern Med* 1982;96:705-713
 18. The syndrome of Kaposi sarcoma and opportunistic infections: an epidemiologically restricted disorder of immunoregulation. (editorial). *Ann Intern Med* 1982;96:777-779
 19. Centers for Disease Control. Diffuse, undifferentiated non-Hodgkin's lymphoma among homosexual males—U.S. *Morbidity and Mortality Weekly Report* 1982;31:277-279
 20. Ziegler JL, Miner R, Rosenbaum E. Outbreak of Burkitt's-like lymphoma in homosexual men. *Lancet* 1982;2:631-633
 21. Snider WD, Simpson DM, Aronky KE, Nielsen SL. Primary lymphoma syndrome (correspondence). *N Engl J Med* 1982;308:45
 22. Gamsu G, Hecht ST, Birnberg FA. *Pneumocystis carinii* pneumonia in homosexual men. *AJR* 1982;139:647-653
 23. McCauley DI, Naidich DP, Leitman BS, Reede DI, Laubenstein L. Radiographic patterns of opportunistic lung infections and Kaposi sarcoma in homosexual men. *AJR* 1982;139:653-659
 24. Brown RK, Huberman RP, Vanley G. Pulmonary features of Kaposi sarcoma. *AJR* 1982;139:659-661
 25. Rose HS, Balthazar EJ, Megibow AJ, Horowitz L, Laubenstein LJ. Alimentary tract involvement in Kaposi sarcoma. *AJR* 1982;139:661-667
 26. Sider L, Mintzer RA, Mendelson EB. Radiographic findings of infectious proctitis in homosexual men. *AJR* 1982;139:667-673
 27. Vietzke WM, Gelderman AH, Grimley PM, Valsamis MP. Toxoplasmosis complicating malignancy. Experience at the National Cancer Institute. *Cancer* 1968;21:816-827
 28. Carey RM, Kimball AC, Armstrong D, Lieberman PH. Toxoplasmosis. Clinical experiences in a cancer hospital. *Am J Med* 1973;54:30-38
 29. Greene JA, Spruance SL, Cheson BD. Favorable outcome of CNS toxoplasmosis occurring in a patient with untreated Hodgkin's disease. *Cancer* 1980;45:808-810
 30. Emerson RG, Jardine DS, Milvenan ES. Toxoplasmosis: a treatable neurologic disease in the immunologically compromised patient. *Pediatrics* 1981;67:653-655
 31. McLeod R, Berry PF, Marshall WH, Hunt SA, Rynning FW, Remington JS. Toxoplasmosis presenting as a brain abscess. Diagnosis by computerized tomography and cytology of aspirated purulent material. *Am J Med* 1979;67:711-714
 32. Enzmann DR, Brant-Zawadzki M, Britt RH. CT of central nervous system infections in immunocompromised patients. *AJNR* 1980;1:239-243, *AJR* 1980;135:263-267
 33. Hauser WE, Luft BJ, Conley FK, Remington JS. Central nervous system toxoplasmosis in homosexual and heterosexual adults. *N Engl J Med* 1982;307:498-499
 34. Rynning FW, Mills J. *Pneumocystis carinii*, *Toxoplasma gondii* cytomegalovirus and the compromised host. *West J Med* 1979;130:18-34
 35. Post MJD, Chan JC, Hensley GT, Hoffman TA, Moskowitz LB, Lippmann S. Toxoplasma encephalitis in Haitian adults with acquired immunodeficiency syndrome: a clinical-pathologic-CT correlation. *AJNR* 1983;4:155-162, *AJR* 1983;140:861-868
 36. Miller JR, Barrett RE, Tapper ML, Bahr GS, Bruno PJ, Marquardt MD. Progressive multifocal leukoencephalopathy in a male homosexual with T-cell immune deficiency. *N Engl J Med* 1982;307:1436-1438
 37. Morris L, Distenfeld A, Amorosi E, Karparkin S. Autoimmune thrombocytopenic purpura in homosexual men. *Ann Intern Med* 1982;96:714-717