



Providing Choice & Value
Generic CT and MRI Contrast Agents

**FRESENIUS
KABI**

CONTACT REP

AJNR

Comprehensive Review of Inner Ear Anatomy on Photon-Counting CT

Dinesh Rao, John V. Murray, Amit K. Agarwal, Sukhwinder
Johnny Sandhu and Pat A. Rhyner

AJNR Am J Neuroradiol 2025, 46 (5) 862-867

doi: <https://doi.org/10.3174/ajnr.A8410>

<http://www.ajnr.org/content/46/5/862>

This information is current as
of July 23, 2025.

Comprehensive Review of Inner Ear Anatomy on Photon-Counting CT

 Dinesh Rao,  John V. Murray,  Amit K. Agarwal,  Sukhwinder Johnny Sandhu, and  Pat A. Rhyner



ABSTRACT

SUMMARY: The inner ear contains many fissures and canals that can mimic pathology. Photon-counting CT allows greater spatial and contrast resolution of these structures over traditional energy-integrating CT detectors. Small channels containing nerves, arteries, and normal anatomy such as the cochlear cleft and cochlear and vestibular aqueducts are commonly encountered on temporal bone imaging. The improved visualization of these structures poses challenges for radiologists who are new to photon-counting CT. This article updates the existing temporal bone anatomy literature with a detailed anatomic review of the inner ear and major nerves frequently encountered when reviewing temporal bone imaging.

ABBREVIATIONS: EID = energy-integrating detector; FAF = fissula ante fenestram; IAC = internal auditory canal; PCT = photon-counting CT

The inner ear contains many intrinsic and extrinsic fissures and multiple channels that contain important anatomic structures. These structures have been described previously, and their recognition by radiologists is important to accurately interpret temporal bone imaging and to advise otologists for proper management of disease.^{1–3} Because of their linear appearance, these structures have been confused with fractures, and a lack of knowledge can lead to ignoring their presence altogether. With recent advances in photon-counting CT (PCT), the resolution of temporal bone anatomy has become far greater than what was previously afforded by energy-integrating detector (EID) CT scanners. The technical aspects of PCT have been described earlier and are beyond the scope of this anatomic review.^{4,5} The superiority of PCT over EID CT has been demonstrated, particularly for small structures encountered in routine temporal bone imaging.^{6,7} Previously, the full extent of these structures was not visible, leaving portions of anatomy to be theoretical and visible only on pathologic sectioning. As PCT has emerged, their fine detail is now routinely encountered. This review serves as an update to the existing literature by redefining these structures in greater resolution. All images contained in this review were acquired on a NAEOTOM α PCT scanner (Siemens) at 0.2-mm slice thickness.

The Inner Ear

The inner ear is located within the petrous bone. The otic capsule is the dense bone that surrounds the membranous labyrinth. The

osseous labyrinth consists of the cochlea, vestibule, and semicircular canals (Figs 1 and 2). The perilymphatic and membranous labyrinths are enclosed by the osseous labyrinth. The cochlea has 2.5–2.75 turns and spirals around the thin osseous modiolus from the wider base to the narrow apex. The basal turn of the cochlea is separated from the middle ear by the cochlear promontory. The spiral lamina projects from the modiolus into the cochlear canal and divides it into the scala vestibuli and scala tympani. The scala vestibuli and tympani contain perilymph. The scala media, also called the cochlear duct, contains endolymph and is separated from the scala vestibuli by the Reissner membrane. The scala vestibuli and tympani communicate with each other at the apex of the modiolus called the helicotrema. Vibration from sound enters the scala vestibuli via the oval window and exits the scala tympani via the round window. The round window and scala tympani are typically the sites for cochlear implant insertion.

The perilymph cavity of the cochlea is continuous with the vestibule posteriorly. The vestibule is an ovoid structure posterolateral to the cochlea connecting to the superior, posterior, and lateral semicircular canals. The oval window is located at the anterolateral aspect of the vestibule. The semicircular canals are oriented orthogonal to each other. Each canal has a bulbous dilation called an ampulla, which houses the vestibular sense organ containing hair cells. The nonampullary superior end of the posterior semicircular canal and the posterior end of the superior semicircular canal are fused into a common crus. The arcuate eminence is an osseous ridge above the superior semicircular canal on the anterior surface of the petrous bone and serves as the posterior boundary of the middle cranial fossa. A wide range of symptoms including sound-induced vertigo, or the Tullio phenomenon, can

Received May 17, 2024; accepted after revision July 1.

From the Department of Radiology, Mayo Clinic, Jacksonville, Florida.

Please address correspondence to Dinesh Rao MD, Department of Radiology, Mayo Clinic, 6500 San Pablo Blvd, Jacksonville, FL 32224; e-mail: Rao.dinesh@mayo.edu

<http://dx.doi.org/10.3174/ajnr.A8410>

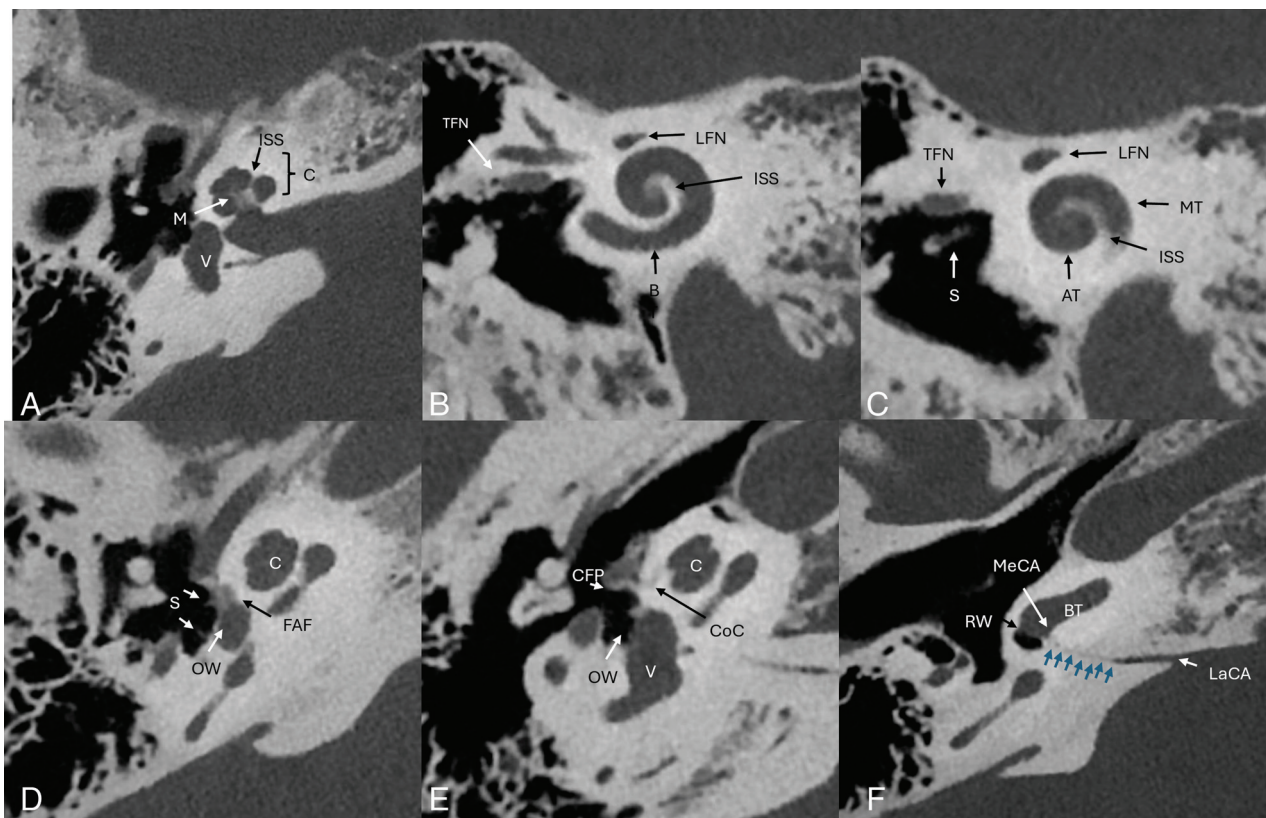

FIG 1. A, Axial image of the cochlea and vestibule. B and C, Stenver projection reconstructed images. D, Axial CT image demonstrating demineralized appearance of the FAF anterior to the oval window (OW). The FAF is only visible in patients with otosclerosis. Note the expansile appearance and relative posterior position to the cochlear cleft (CoC) in figure E. E, Axial image of the cochlea and vestibule. F, Axial image of the cochlear aqueduct. The cochlear aqueduct (blue arrows) is visible extending from the medial petrous ridge to the basal turn of the cochlea near the round window (RW). LaCA indicates lateral cochlear aqueduct orifice; MeCA, medial cochlear aqueduct orifice; M, modiolus; V, vestibule; S, stapes; C, cochlea; CFP, cochleariform process; LFN, labyrinthine segment facial nerve; BT, basal turn of the cochlea; ISS, interscalar septum; AT, apical turn of the cochlea; MT, middle turn of the cochlea; TFN, tympanic segment facial nerve.

be caused by dehiscence of the superior semicircular canal or, less commonly, other third window abnormalities.⁸

The fissula ante fenestram (FAF) is a small extension of the perilymphatic space that is obliterated with connective tissue. Histopathologically, the FAF appears as a cleft located anterior to the oval window and medial to the cochleariform process. In our experience, the normal FAF is not well-visualized on PCT. The area around the FAF is believed to be the usual origin of fenestral otosclerosis (Fig 1D). The cochlear cleft is located anterior to the FAF and should not be confused with otosclerosis.^{3,9} The cochlear cleft is hypothesized to be related to incomplete ossification of development of the otic capsule, containing bone marrow and fat lobules, accounting for the low density. The cochlear cleft is thinner and linear and can follow the curvature of the medial aspect of the cochlea (Fig 1E).

The cochlear aqueduct, containing perilymph, is funnel-shaped and located just inferior to the internal auditory canal (IAC) and extends from the basal turn of the cochlea as a narrow slit and widens to the medial surface of the petrous bone where it drains into the subarachnoid space. The lateral orifice is near the round window, traditionally beyond the resolution of EID CT though it may be visible on PCT images (Fig 1F).

The vestibular aqueduct, which contains the endolymphatic duct and sac, originates along the posterolateral border of the vestibule and passes posterior and superior to the common crus, turns inferior and posterior to the posterior semicircular canal, finally opening into the posterior aspect of the petrous bone. While the larger posterior part of the vestibular aqueduct is visible on EID CT scans, the more anterior origin is visible on PCT (Fig 2E).

Major Nerves

There are 5 intratemporal segments of the facial nerve: canalicular, labyrinthine, geniculate, tympanic, and mastoid (Fig 3 A–F). The canalicular segment is contained within the anterior-superior part of the IAC. The labyrinthine segment enters the temporal bone just above the cochlear nerve. The labyrinthine segment is the shortest segment, measuring 3–4 mm in length.

The geniculate segment contains the geniculate ganglion, which gives off 3 major branches. The greater superficial petrosal nerve contains preganglionic parasympathetic fibers, providing innervation to the lacrimal gland, nasopharynx, soft palate, and some sensory taste fibers from the soft palate (Fig 3B). The external petrosal nerve courses on the anterior surface of the petrous

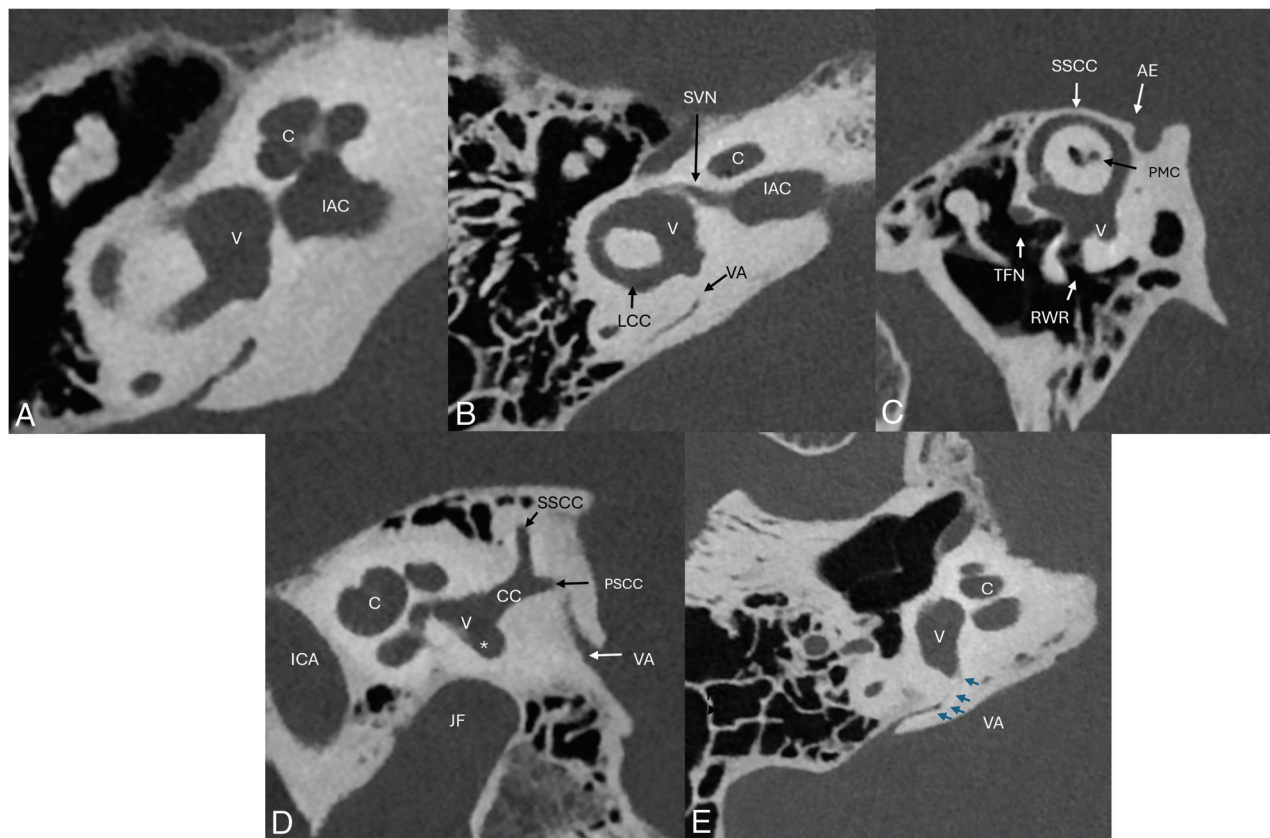

FIG 2. A, Axial image of the cochlea and vestibule. B, Axial image of the vestibular structures. C, Poschl reconstructed image of the superior semicircular canal (SSCC). D, Sagittal image of the vestibular structures. E, Axial image of the VA (blue arrows). PCT can demonstrate the anterior orifice in the vestibule. CC indicates common crus of the superior and posterior semicircular canal; PMC, petromastoid canal; RWR, round window recess; TFN, tympanic segment facial nerve; LCC, lateral semicircular canal; VA, vestibular aqueduct; JF, jugular fossa; PSSC, posterior semicircular canal; asterisk, the PSC ampulla; SVN, superior vestibular nerve; C, cochlea; V, vestibule; AE, arcuate eminence.

ridge.¹⁰ It carries sympathetic fibers surrounding the middle meningeal artery. In our experience, this cannot be visualized on PCT. The lesser petrosal nerve, a branch of the glossopharyngeal nerve also called the small superficial petrosal nerve, contains a small branch from the geniculate ganglion. The nerve passes from the geniculate ganglion to the floor of the middle cranial fossa and exits through the foramen ovale to provide parasympathetic fibers to the parotid gland.

From the geniculate segment, the facial nerve turns posteriorly and laterally, forming the first genu. The facial nerve is situated superior to the cochlear promontory and travels posteriorly as the tympanic segment. The tympanic segment runs inferior to the lateral semicircular canal and superior to the oval window and stapes footplate. Very thin bone encapsulating the tympanic portion of the facial nerve may be variably present or absent. When present, the thin bone is more often visualized with PCT due to higher spatial resolution.⁶ The facial nerve then enters the mastoid bone and turns inferiorly at the second genu, exiting the skull base through the stylomastoid foramen, and enters the parotid gland. The nerve to the stapedius muscle is given off by the facial nerve behind the pyramidal eminence. The chorda tympani originates from the lateral border of the descending mastoid segment and ascends through a recurrent course into the middle ear cavity through the canaliculus of the chorda tympani (Fig 4A, -B,

and -C). The nerve passes along the inner surface of the tympanic membrane, and in between the long process of the incus and manubrium above the tensor tympani tendon. The chorda tympani leaves the tympanic cavity in the medial aspect of the petrotympanic fissure and exits the skull base through the anterior tympanic aperture (Fig 4D).

The vestibulocochlear nerve arises from the lateral aspect of the pons, travels through the cerebellopontine angle, enters the IAC, and divides into the cochlear nerve anteriorly and posteriorly into the vestibular nerve, which is further subdivided into superior and inferior divisions.¹¹ The cochlear nerve enters the basal turn of the cochlea through the cochlear aperture, providing sensory innervation to the organ of Corti. The superior vestibular nerve division travels through the superior-posterior aspect of the IAC and extends through a narrow osseous channel to innervate the superior and lateral semicircular canals and their respective ampullae, as well as the utricle and saccule. The inferior division passes through the inferior-posterior IAC and subdivides into the singular (Fig 5) and saccular nerves, which provide innervation to the ampulla of the posterior semicircular canal and saccule, respectively. Singular neurectomy has been used to treat intractable benign positional vertigo.¹²

Arnold's nerve, also known as the auricular branch of the vagus nerve, arises from the lateral margin of the pars vascularis

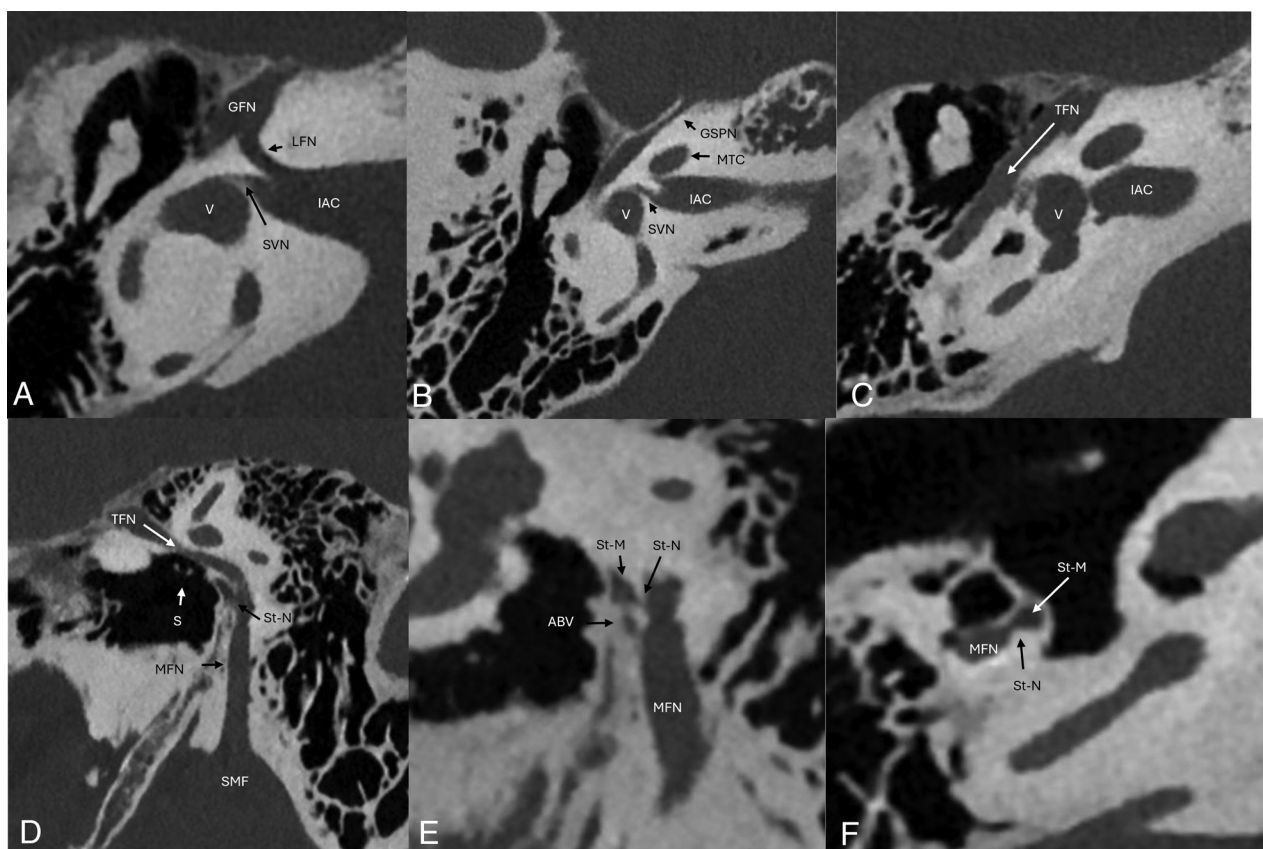

FIG 3. A, Axial image of the facial nerve (FN) including the labyrinthine segment of the facial nerve (LFN), facial nerve geniculate segment (GFN), which contains the geniculate ganglion. Note the superior vestibular nerve (SVN), which exits the posterior IAC to innervate the vestibular structures (V). B, Axial image of the greater superficial petrosal nerve (GSPN). C, Axial oblique image of the tympanic segment of the facial nerve (TFN). D, Sagittal oblique image demonstrates the relationship of the TFN and mastoid segments of the facial nerve (MFN) with adjacent structures. Note the nerve to the stapedius muscle (St-N) and the TFN position superior to the stapes (S). E, Sagittal oblique image demonstrating the relationship of the MFN, the auricular branch of the vagus nerve (Arnold's nerve, [ABV]), and the stapedial nerve (St-N) and muscle (St-M). F, Axial oblique image demonstrates the St-N exiting the mastoid segment of the facial nerve (MFN) and entering the St-M. MTC indicates the middle turn of the cochlea; SMF, stylomastoid foramen.

of the jugular foramen, travels through the mastoid canaliculus, and joins the facial nerve mastoid segment inferior to the nerve to stapedius (Fig 6). It supplies pain fibers to the posterior external auditory meatus and auricle and is one of the potential etiologies of referred otalgia. Arnold's nerve is formed primarily from the superior ganglion of the vagus nerve, with a small contribution from the glossopharyngeal nerve. Arnold's nerve contains paraganglia and is the site of paragangliomas, which occur within the jugular foramen and can erode the skull base. It is also considered the origin for the rare primary paraganglioma of the facial canal.^{13,14}

Jacobson's nerve is the tympanic branch of the glossopharyngeal nerve. It arises from the inferior glossopharyngeal ganglion and enters the skull base at the inferior tympanic canaliculus (Fig 7).¹⁵ It courses within the inferior tympanic canaliculus in a coronal oblique fashion to the cochlear promontory, where it forms the tympanic plexus. Tympanic paragangliomas (glomus tympanicum) originate from paraganglia along the tympanic nerve (Jacobson's nerve) at the cochlear promontory. Paragangliomas may spread along Jacobson's nerve, involving the jugular fossa and posterior wall of the carotid canal. Aberrant ICAs course

through an expanded inferior tympanic canaliculus and must be differentiated from glomus tympanicum tumors, which can appear similarly as a red pulsatile mass on otoscopic examination and they can both be causes of pulsatile tinnitus.

The petromastoid canal, also called the subarcuate canaliculus, contains the subarcuate artery and vein, providing the vascular supply to the vestibule, semicircular canals, and facial nerve.¹⁶ The artery arises from the anterior inferior cerebellar artery, and the vein drains into the superior petrosal sinus. The canal is in the superior portion of the petrous bone and passes between the anterior and posterior crura of the superior semicircular canal, extending between the posterior fossa and mastoid air cells (Fig 8).

CONCLUSIONS

Visualization of inner ear anatomy is much improved due to the advantages of PCT over EID CT. This allows better characterization of many structures, such as the full extent of the vestibular and cochlear aqueducts and the cochlear cleft, as well as many nerves and their anatomic relationships. This review serves as a

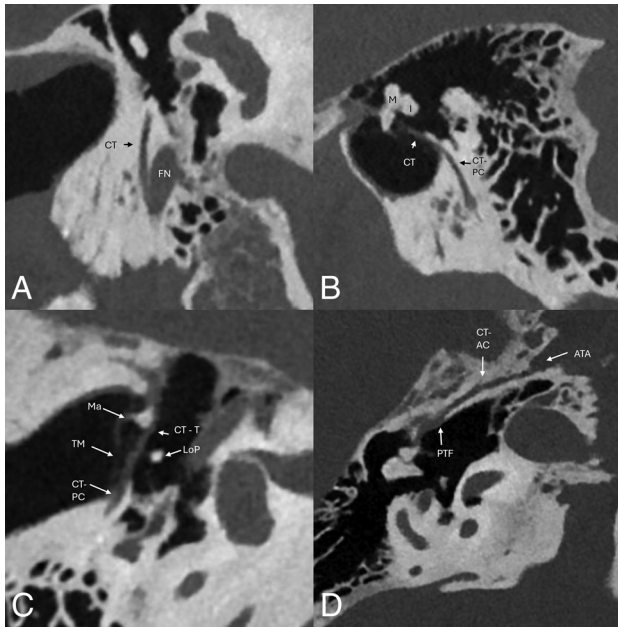

FIG 4. A, Coronal oblique image of the chorda tympani origin (CT) from the mastoid segment of the facial nerve (FN). B, Sagittal oblique image of the posterior canaliculus of the CT (CT-PC) extending through the mastoid bone and entering the middle ear cavity. Note the course adjacent to the malleus (M) and incus (I). C, Axial oblique image of the CT tympanic segment (CT-T) medial to the tympanic membrane (TM). The nerve passes between the manubrium of the malleus (Ma) and long process of the incus (LoP). D, The anterior aspect of the CT exits the middle ear cavity through the medial aspect of the petrotympanic fissure (PTF), traveling through the anterior canaliculus (CT-AC), and then exits the skull base at the anterior tympanic aperture (ATA) to join the lingual nerve.

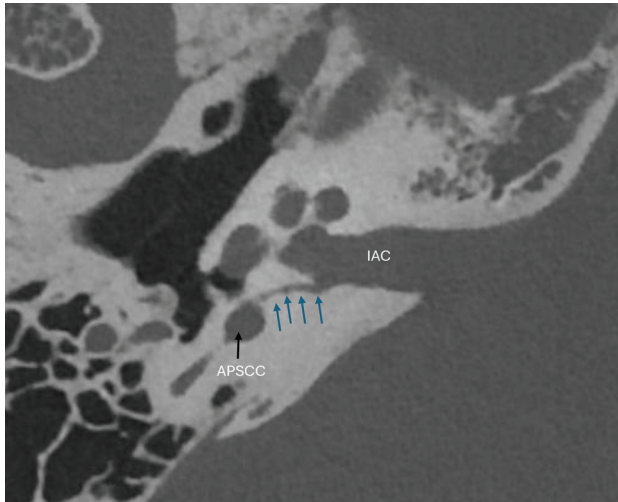

FIG 5. Axial image demonstrating the singular nerve (blue arrows) arising from the inferior IAC and extending through the otic capsule into the ampulla of the posterior semicircular canal (APSCC).

new resource that we hope subspecialty and general radiologists will find helpful as PCT becomes more available to the radiology community.

Disclosure forms provided by the authors are available with the full text and PDF of this article at www.ajnr.org.

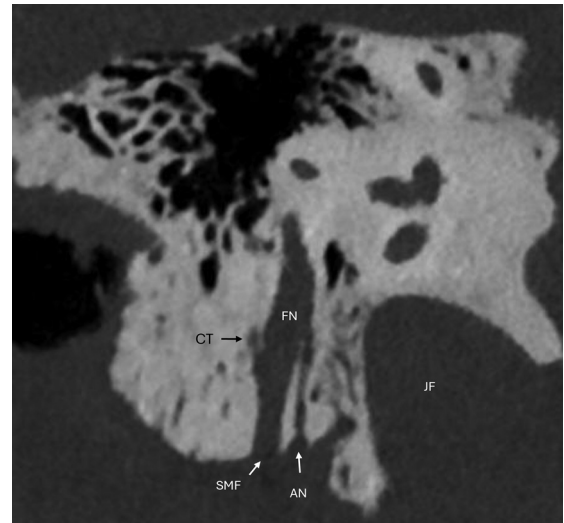

FIG 6. Coronal oblique image demonstrating the Arnold's nerve (AN) as it originates from the lateral aspect of the jugular fossa (JF). AN enters the facial nerve canal (FN) mastoid segment. Note the origin of the posterior canaliculus of the chorda tympani (CT) and the stylomastoid foramen (SMF).

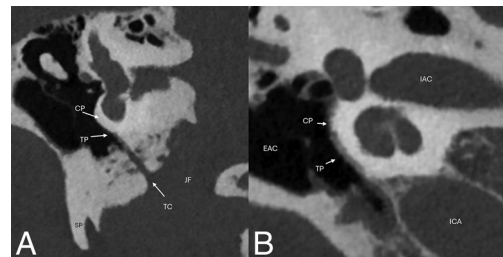

FIG 7. A, Coronal oblique image of the course of Jacobson's nerve through the inferior tympanic canaliculus (TC) along the undersurface of the cochlear promontory (CP), where it forms the tympanic plexus (TP). B, Coronal oblique image demonstrates the TP along the CP. Note the position of the external auditory canal (EAC), IAC, and ICA for orientation. JF indicates jugular foramen, SP, styloid process.

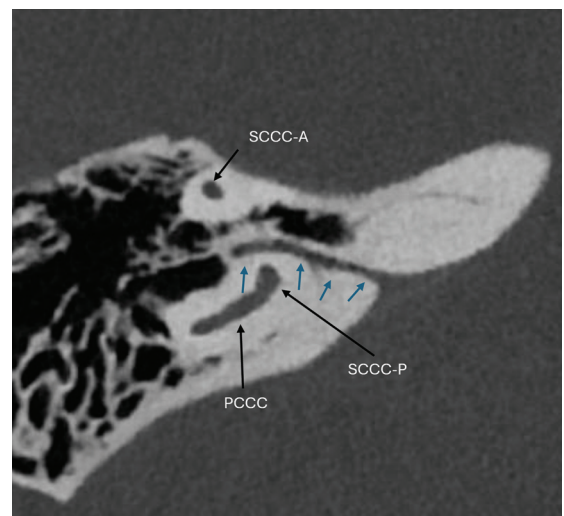

FIG 8. Axial image demonstrating the petromastoid canal (blue arrows), which contains the subarcuate artery and vein. The canal passes between the superior semicircular canal anterior (SCCA-A) and posterior (SCCA-P) crura. Note the position to the posterior semicircular canal (PCCC).

REFERENCES

1. Moonis G, Ginat DT. **Normal anatomic structures, variants, and mimics of the temporal bone.** *Neuroimaging Clin N Am* 2022;32:345–61 [CrossRef Medline](#)
2. Koesling S, Kunkel P, Schul T. **Vascular anomalies, sutures and small canals of the temporal bone on axial CT.** *Eur J Radiol* 2005;54:335–43 [CrossRef Medline](#)
3. Chadwell JB, Halsted MJ, Choo DI, et al. **The cochlear cleft.** *AJNR Am J Neuroradiol* 2004;25:21–24 [Medline](#)
4. Leng S, Bruesewitz M, Tao S, et al. **Photon-counting detector CT: system design and clinical applications of an emerging technology.** *Radiographics* 2019;39:729–43 [CrossRef Medline](#)
5. Ferda J, Vendiš T, Flohr T, et al. **Computed tomography with a full FOV photon-counting detector in a clinical setting, the first experience.** *Eur J Radiol* 2021;137:109614 [CrossRef Medline](#)
6. Hermans R, Boomgaert L, Cockmartin L, et al. **Photon-counting CT allows better visualization of temporal bone structures in comparison with current generation multi-detector CT.** *Insights Imaging* 2023;14:112 [CrossRef Medline](#)
7. Zhou W, Lane JJ, Carlson ML, et al. **Comparison of a photon-counting-detector CT with an energy-integrating-detector CT for temporal bone imaging: a cadaveric study.** *AJNR Am J Neuroradiol* 2018;39:1733–38 [CrossRef Medline](#)
8. Wackym PA, Agrawal Y, Ikezono T, et al. **Editorial: third window syndrome.** *Front Neurol* 2021;12:704095 [CrossRef Medline](#)
9. Pucetaite M, Quesnel AM, Juliano AF, et al. **The cochlear cleft: ct correlation with histopathology.** *Otol Neurotol* 2020;41:745–49 [CrossRef Medline](#)
10. Nageris B, Braverman I, Kalmanowitz M, et al. **Connections of the facial and vestibular nerves: an anatomic study.** *J Otolaryngol* 2000;29:159–61 [Medline](#)
11. Anthony Z, Tubbs RS, Marios L. **Chapter 25: Anatomy of the Vestibulocochlear Nerve.** Tubbs RS, Rizk E, Shoja MM, et al, eds. *Nerves and Nerve Injuries*. Vol 1. Academic Press; 2015:365–70
12. Corvera Behar G, García de la Cruz MA. **Surgical treatment for recurrent benign paroxysmal positional vertigo.** *Int Arch Otorhinolaryngol* 2017;21:191–94 [CrossRef Medline](#)
13. Nadimi S, Leonetti JP, Marzo SJ, et al. **Glomus faciale tumors: a report of 3 cases and literature review.** *Ear Nose Throat J* 2017;96:E7–12 [CrossRef Medline](#)
14. Mafee MF, Raofi B, Kumar A, et al. **Glomus faciale, glomus jugulare, glomus tympanicum, glomus vagale, carotid body tumors, and simulating lesions: role of MR imaging.** *Radiol Clin North Am* 2000;38:1059–76 [CrossRef Medline](#)
15. Kanzara T, Hall A, Virk JS, et al. **Clinical anatomy of the tympanic nerve: a review.** *World J Otorhinolaryngol* 2014;4:17–22 [CrossRef](#)
16. Akyol Y, Galheigo D, Massimore M, et al. **Subarcuate artery and canal: an important anatomic variant.** *J Comput Assist Tomogr* 2011;35:688–89 [CrossRef Medline](#)