



Get Clarity On Generics

Cost-Effective CT & MRI Contrast Agents

  FRESENIUS
KABI

[WATCH VIDEO](#)

AJNR

Doing More with Less: Diagnostic Accuracy of CT in Suspected Cauda Equina Syndrome

J.G. Peacock and V.M. Timpone

AJNR Am J Neuroradiol 2017, 38 (2) 391-397

doi: <https://doi.org/10.3174/ajnr.A4974>

<http://www.ajnr.org/content/38/2/391>

This information is current as
of August 14, 2025.

Doing More with Less: Diagnostic Accuracy of CT in Suspected Cauda Equina Syndrome

J.G. Peacock and V.M. Timpone

ABSTRACT

BACKGROUND AND PURPOSE: Cauda equina syndrome typically requires emergent MR imaging to detect compressive lesions on the cauda equina, which may require surgical decompression. While CT is sometimes performed as a complementary imaging technique to evaluate osseous integrity in patients with cauda equina syndrome, the accuracy of CT in detecting significant spinal stenosis and cauda equina impingement is not well-defined in the literature. We hypothesized that percentage thecal sac effacement on CT of the lumbar spine would have high sensitivity and high negative predictive value in evaluating significant spinal stenosis and cauda equina impingement.

MATERIALS AND METHODS: We analyzed imaging studies for 151 consecutive patients with clinically suspected cauda equina syndrome. The percentage thecal sac effacement ($<50\%$, $\geq 50\%$) was determined on CT and MR imaging. The presence or absence of cauda equina impingement was determined on MR imaging. Using MR imaging as the reference standard, we performed statistical analysis to determine the accuracy of CT in predicting significant spinal stenosis (percentage thecal sac effacement, $\geq 50\%$) and cauda equina impingement.

RESULTS: Forty of 151 patients had a percentage thecal sac effacement of $\geq 50\%$ on MR imaging. Nineteen of 40 had cauda equina impingement. Readers determined that there was a CT percentage thecal sac effacement of $<50\%$ in 97/151 cases, and CT percentage thecal sac effacement of $\geq 50\%$ in 54/151 cases. Reader sensitivity for the detection of significant spinal stenosis (MR percentage thecal sac effacement of $\geq 50\%$) was 0.98; specificity, 0.86; positive predictive value, 0.72; and negative predictive value, 0.99. No cases read as CT percentage thecal sac effacement of $<50\%$ were found to have cauda equina impingement.

CONCLUSIONS: CT percentage thecal sac effacement of $\geq 50\%$ predicts significant spinal stenosis on MR imaging in patients with clinically suspected cauda equina syndrome. CT percentage thecal sac effacement of $<50\%$ appears to reliably rule out cauda equina impingement. This imaging marker may serve as an additional tool for the clinician in deciding whether MR imaging can be deferred.

ABBREVIATIONS: CEI = cauda equina impingement; CES = cauda equina syndrome; PTSE = percentage thecal sac effacement

Cauda equina syndrome (CES) requires emergent imaging to rule out compressive lesions on the cauda equina, which could necessitate emergent surgical decompression. Failure of the timely recognition and treatment of CES can result in debilitating long-term neurologic complications such as loss of bowel, bladder, and sexual function. MR imaging is the established imaging criterion standard to screen for the various etiologies accounting for CES, including degenerative disc disease, trauma, neoplasm, infection, and hematoma.¹⁻⁵

The clinical presentation of CES is defined by a broad range of

symptoms and physical examination findings including severe low back pain, bilateral sciatica, lower extremity weakness, bladder/bowel dysfunction, saddle numbness, or reduced rectal tone. Some of these symptoms are common and nonspecific to CES, presenting the clinician with the diagnostic challenge of deciding which patients warrant further evaluation with MR imaging.^{4,6-9}

The prevalence of cauda equina syndrome among the general population is estimated between 1 in 33,000 to 1 in 100,000 and is diagnosed in approximately 0.04% of patients presenting to the emergency department with low back pain.¹⁰⁻¹³ Friedman et al¹³ reviewed data for the 2.63 million annual emergency department visits in the United States for low back pain and found imaging performed in 45% of cases, with 2.8% of all patients scanned with MR imaging and 5.5% scanned with CT, resulting in an overall cost of $>\$819$ million to US payers.^{11,13} Studies have demonstrated that most MR images obtained to evaluate CES do not demonstrate concordant pathology; however, these scans are

Received May 28, 2016; accepted after revision August 23.

From the Department of Radiology, San Antonio Military Medical Center, San Antonio, Texas.

Please address correspondence to Vincent M. Timpone, MD, Department of Radiology, Division of Neuroradiology, San Antonio Military Medical Center, 551 Roger Brooke Dr, San Antonio, TX 78219; e-mail: vincent.timpone@us.af.mil

<http://dx.doi.org/10.3174/ajnr.A4974>

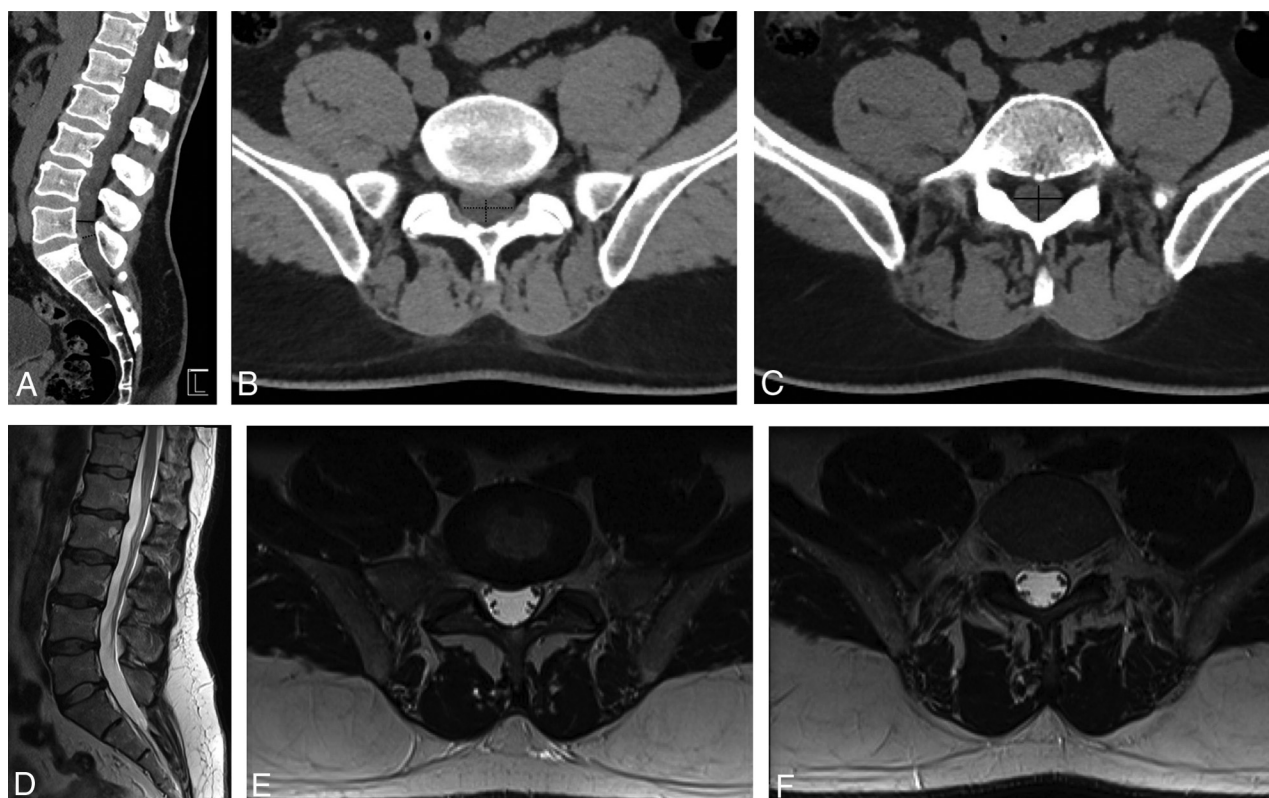

FIG 1. A 50-year-old man with acute-onset bilateral lower extremity numbness and severe low back pain. Application of the CT-PTSE imaging marker is demonstrated. Spinal stenosis from a disc protrusion at the L5/S1 level is assessed by delineating the estimated area of the thecal sac at this level (*dashed black line*, A and B). A normal reference level is identified just cranial to the stenosis (*solid black line*, A and C). The readers determined that CT-PTSE for this stenosis and others throughout the lumbar spine was <50%. MR imaging of the lumbar spine performed on the same day (D–F), with axial images through the L5–S1 stenosis (E) and the reference level (F), demonstrates concordant results with <50% thecal sac effacement and no evidence of cauda equina impingement.

Demographic and clinical characteristics of the study population^a

Characteristics	
Patients (No.)	151
Female (No.)	46 (30.5%)
Age (mean) (yr)	54.5 ± 19.5
MR-PTSE ≥50% (No.)	40 (26.5%)
MR-PTSE <50% (No.)	111 (73.5%)
CEI (No.)	19 (12.6%)
MR-PTSE ≥50%, degenerative changes (No.)	23 (15.2%)
MR-PTSE ≥50%, traumatic osseous retropulsion (No.)	12 (8%)
MR-PTSE ≥50%, neoplastic (No.)	3 (1.9%)
MR-PTSE ≥50%, hematoma (No.)	1 (0.7%)
MR-PTSE ≥50%, infection (No.)	1 (0.7%)

^a Results are expressed as absolute numbers (%) and mean.

nonetheless frequently ordered, given the impact of missing or delaying a diagnosis of CES.^{1,4-6,9,11,14}

While CT is sometimes performed as a complementary imaging technique to evaluate osseous integrity in patients with CES, the diagnostic accuracy of CT in detecting significant spinal stenosis and cauda equina impingement (CEI) compared with MR imaging is not well-defined in the literature.

The purpose of this study was to evaluate whether CT could reliably identify significant spinal stenosis and rule out cauda equina impingement in patients presenting with clinically suspected cauda equina syndrome.

MATERIALS AND METHODS

Patient Selection

This study was Health Insurance Portability and Accountability Act-compliant and was approved by our institutional review board. During a 12-month period, we reviewed the clinical and imaging data of 4691 consecutive lumbar spine MR imaging examinations performed at our institution. One hundred fifty-one patients met the following inclusion criteria: 1) acute neurologic symptoms (new onset or worsening of symptoms within the past 48 hours) with clinical suspicion of cauda equina syndrome (symptoms include severe low back pain, bilateral sciatica, lower extremity weakness, bladder/bowel dysfunction, saddle numbness, or reduced rectal tone); 2) CT of the lumbar spine performed within 48 hours of MR imaging; and 3) no interval operation or change in symptoms between CT or MR imaging.

Image Acquisition

All imaging was performed in accordance with standard institutional spine imaging protocols. Noncontrast lumbar spine CT was acquired in the helical mode (5-mm thickness, 100 kV, auto-mAs) and reformatted at 2-mm intervals. Lumbar spine CTs obtained in conjunction with CT abdomen/pelvic examinations were reconstructed from the CT abdomen/pelvis source data and had the same scanning parameters following administration of 80–90 mL of nonionic contrast (iopamidol, Isovue Multipack-370; Bracco, Princeton, New Jersey). All axial CT acquisitions were recon-



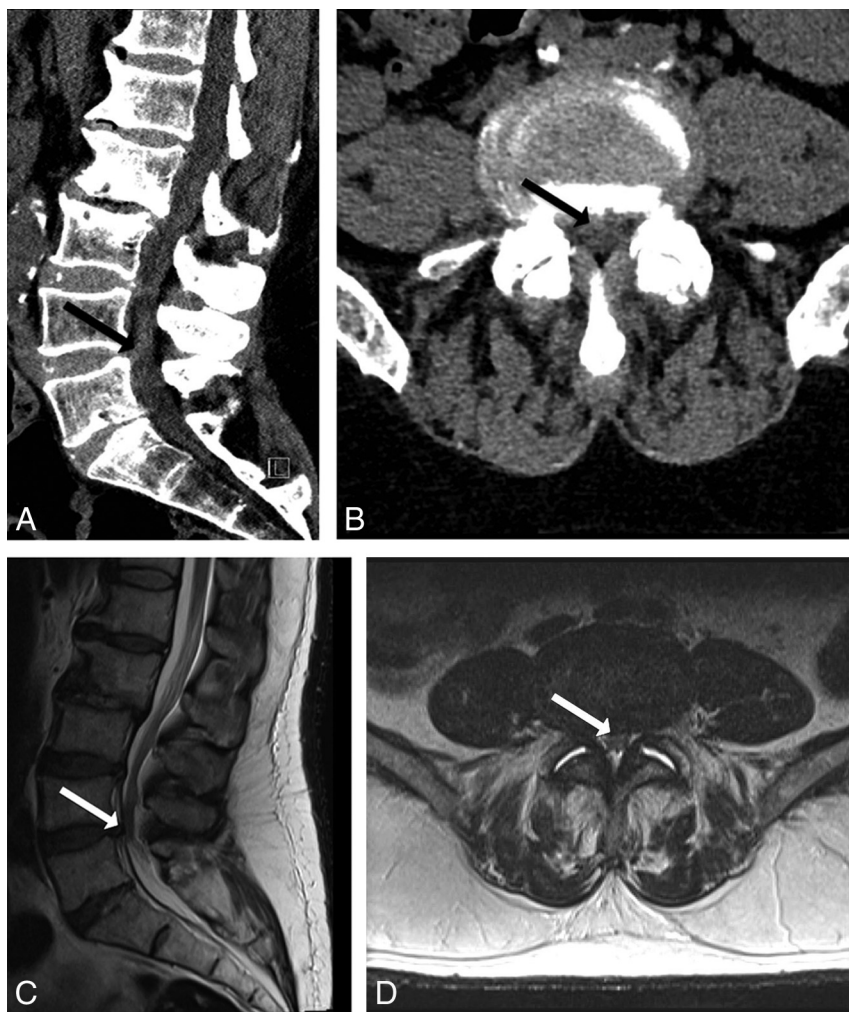

FIG 2. A 61-year-old man with acute bilateral increased lower extremity paresthesias. CT (A and B) demonstrates degenerative spinal stenoses, most severe at L3/4 and L4/5 (solid arrow). Readers determined that CT-PTSE was $\geq 50\%$. MR imaging (C and D) confirms PTSE of $\geq 50\%$ and demonstrates early impingement of the cauda equina.

structured in the sagittal and coronal planes, in both soft-tissue and bone algorithms.

MR imaging was performed on multiple different 1.5T and 3T scanners across our institution. Sagittal T2WI parameters were the following: TR/TE = 3600/100 ms, matrix = 290×230 , NEX = 2, section thickness = 3 mm, gap = 0 mm. Axial T2WI parameters were the following: TR/TE = 5500/100 ms, matrix = 290×230 , NEX = 1.5, section thickness = 3 mm, gap = 0 mm.

Image Analysis

We analyzed by visual inspection the percentage thecal sac effacement ($\geq 50\%$, $< 50\%$) on lumbar spine CT and the percentage thecal sac effacement ($\geq 50\%$, $< 50\%$) on lumbar spine MR imaging. The percentage thecal sac effacement was determined by visually inspecting the area of the thecal sac at the most stenotic level by using the axial and sagittal planes and comparing it with a normal level above or below the stenosis (Fig 1). A threshold of 50% thecal sac effacement was used because this was easily reproducible and, on the basis of preliminary analysis, was a threshold below which the cauda equina and conus medullaris would not be impinged.

Images were reviewed independently by 2 radiologists: a Certifi-

cate of Added Qualification—certified neuroradiologist with 9 years of radiology experience and a radiology resident with 1 year of radiology experience. The presence or absence of cauda equina impingement on MR imaging was also recorded. Cauda equina impingement was defined as complete effacement of CSF within the thecal sac secondary to an extrinsically compressing lesion. The underlying dominant cause of spinal stenosis on MR imaging was recorded (traumatic osseous retropulsion, degenerative changes, tumor, hematoma, infection). Levels analyzed spanned T12/L1 through L5/S1. Early tapering of the thecal sac secondary to prominent epidural fat was not considered positive for cauda equina impingement unless associated with a superimposed compressive lesion. Interpreting radiologists were blinded to all clinical and imaging report information. MR images were reviewed 2 weeks following review of CT images with readers blinded to the CT interpretation. Any disagreements were resolved by consensus.

Statistical Analysis

Using lumbar spine MR imaging as the reference standard, we performed statistical analysis to determine the sensitivity, specificity, positive predictive value, and negative predictive value of lumbar spine CT in detecting percentage thecal sac effacement of

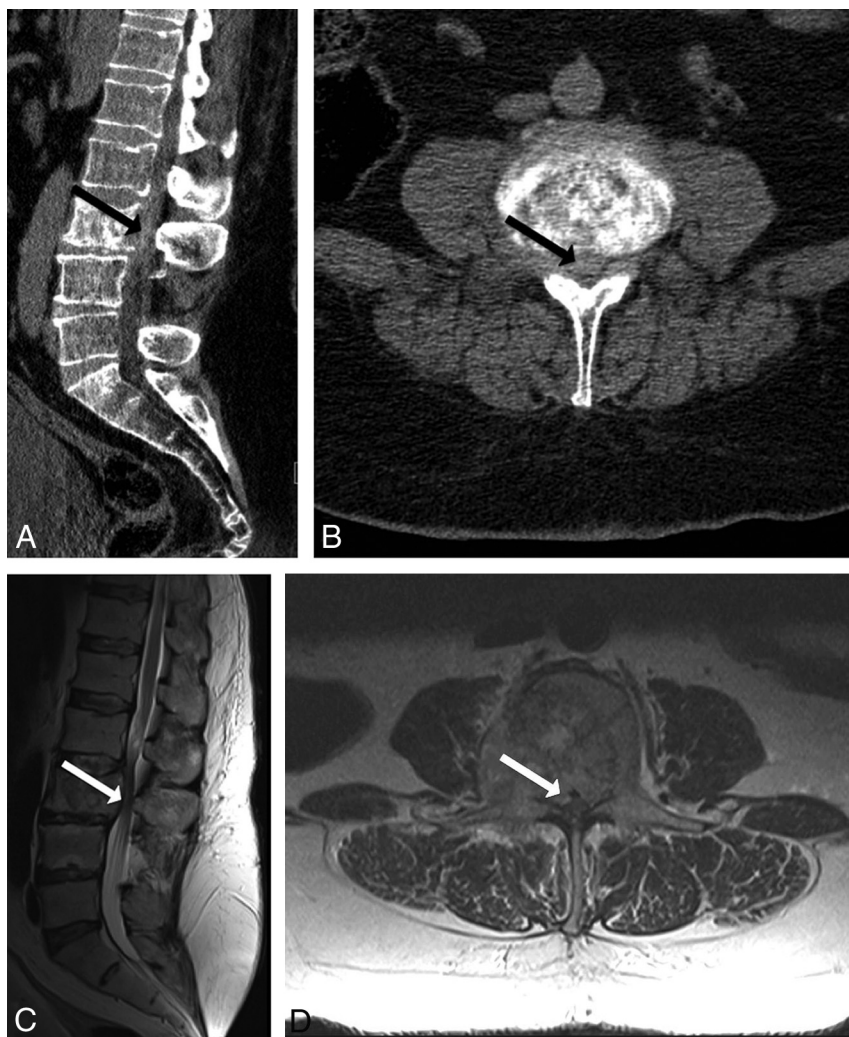

FIG 3. A 59-year-old man with metastatic renal cell carcinoma with worsening left lower extremity pain and difficulty ambulating. CT (A and B) demonstrates sclerotic osseous metastasis at L3, with a hyperdense soft-tissue component bowing and extending through the posterior vertebral body wall (*solid arrow*). Readers determined that CT-PTSE was $\geq 50\%$. MR imaging (C and D) confirms PTSE of ≥ 50 and demonstrates impingement of the cauda equina by tumor.

$\geq 50\%$ and cauda equina impingement on MR imaging. MedCalc 11.5.1.0 software (MedCalc Software, Mariakerke, Belgium) was used to perform statistical analysis. Statistical significance was $P < .05$. Interrater agreement for imaging markers was determined by using the κ statistic.

RESULTS

Patient demographics and clinical characteristics of the study population are listed in the Table. Of 151 patients, 40 had MR imaging percentage thecal sac effacement (MR-PTSE) of $\geq 50\%$ (23 degenerative, 12 traumatic, 3 neoplastic, 1 hematoma, 1 infection). Of 40 patients with MR-PTSE of $\geq 50\%$, 19 had cauda equina impingement (10 degenerative, 6 traumatic, 2 neoplastic, 1 hematoma). One hundred eleven patients had MR-PTSE of $< 50\%$. No patients with MR-PTSE of $< 50\%$ had cauda equina impingement.

On the basis of the evaluation of lumbar spine CT, the readers determined that there was CT-PTSE of $< 50\%$ in 97/151 cases and CT-PTSE of $\geq 50\%$ in 54/151 cases. Reader sensitivity for the detection of significant spinal stenosis (MR-PTSE of $\geq 50\%$) was

98% (95% CI, 87%–100%), specificity was 86% (95% CI, 79%–92%), positive predictive value was 72% (95% CI, 58%–84%), and negative predictive value was 99% (95% CI, 94%–100%).

No cases read as CT-PTSE of $< 50\%$ were found to have cauda equina impingement. One false-negative case of CT-PTSE of $< 50\%$ underestimated the stenosis in a patient with MR-PTSE of $\geq 50\%$ without cauda equina impingement. All cases of CT-PTSE of $\geq 50\%$ corresponded to the concordant level of maximum lumbar spinal stenosis on MR imaging.

Of 151 cases, 86 CTs were performed with contrast and 65 CTs were performed without contrast. There was no significant difference in sensitivity ($P = .37$) or specificity ($P = .06$) for predicting MR-PTSE of $\geq 50\%$ between the 2 groups. Interreader agreement for determination of CT-PTSE was good ($\kappa = 0.62$).

Soft-tissue resolution of lumbar spine CT with the application of the CT-PTSE marker to rule out degenerative CEI (Fig 1), identify patients at risk for degenerative CEI (Fig 2) and neoplastic CEI (Fig 3) is demonstrated. Figure 4 shows how, in the setting of trauma, CT can readily identify a patient at risk for traumatic CEI by delineating osseous effacement of the thecal sac. In certain

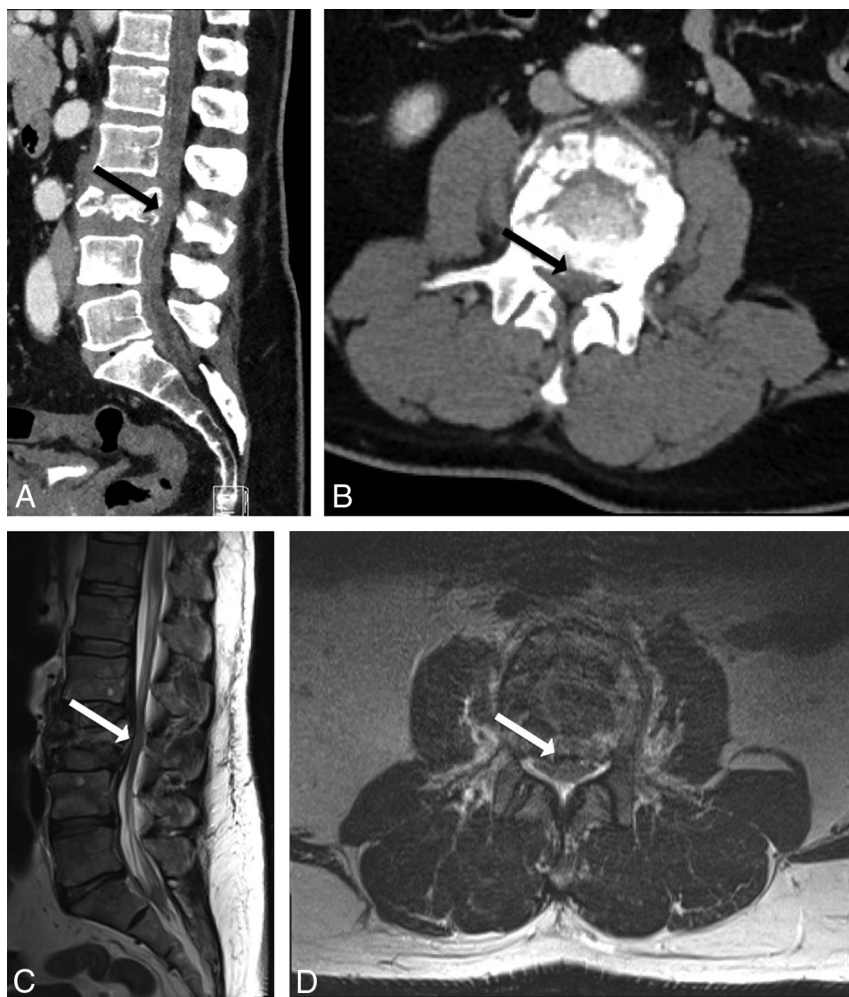

FIG 4. A 55-year-old man with severe low back pain following a fall from a roof. CT (A and B) demonstrates an L3 burst fracture with osseous retropulsion into the spinal canal (*solid arrow*). Readers determined that CT-PTSE was $\geq 50\%$. MR imaging (C and D) confirms PTSE of $\geq 50\%$ and demonstrates impingement of the cauda equina.

cases, streak artifacts from hardware or surrounding bone limited the diagnostic accuracy of the CT-PTSE marker (Fig 5).

DISCUSSION

The purpose of this study was to determine whether CT could reliably and safely identify patients with significant spinal stenosis and cauda equina impingement. Our results demonstrate that CT-PTSE has a high sensitivity and high negative predictive value for detecting significant spinal stenosis on MR imaging. On the basis of careful analysis of CT alone, the readers missed no cases of cauda equina impingement.

The American College of Radiology Appropriateness Criteria for the evaluation of cauda equina syndrome lists MR imaging of the lumbar spine as a level 9 rating (“usually appropriate”), with CT of the lumbar spine listed as a level 5 rating (“may be appropriate”).² This determination is based on the superior soft-tissue contrast resolution of MR imaging in evaluating lumbar spine pathology, particularly for visualizing nerve roots within the thecal sac, anatomy not readily visible on CT. We found that with careful adjustment of the CT window-level settings, in addition to bone, CT can distinguish the margins of the thecal sac by identifying various levels of soft-tissue attenuation within and around

the spinal canal, including intervertebral discs, epidural fat, and CSF within the thecal sac. This limited soft-tissue resolution of CT allows one to reliably determine the PTSE, a marker that we hypothesized could infer the presence or absence of underlying cauda equina impingement when applied with a threshold of 50%. We found CT-PTSE a useful imaging marker in predicting significant spinal stenosis on MR imaging and one that excluded cauda equina impingement in our patient population.

While CT cannot replicate the superior soft-tissue contrast resolution of MR imaging in evaluating lumbar spine pathology, careful analysis of CT-PTSE can help radiologists communicate to the clinician their suspicion of significant spinal stenosis and cauda equina impingement. This imaging marker may be particularly useful in the community setting where some centers may have limited access to MR imaging in the emergency department. On the basis of our observations, a clinician could potentially decide to defer MR imaging in cases with a low clinical suspicion and CT-PTSE of $< 50\%$ or to expedite MR imaging in cases of CT-PTSE of $\geq 50\%$.

As a screening tool, application of the CT-PTSE imaging marker could potentially lower associated health care costs by

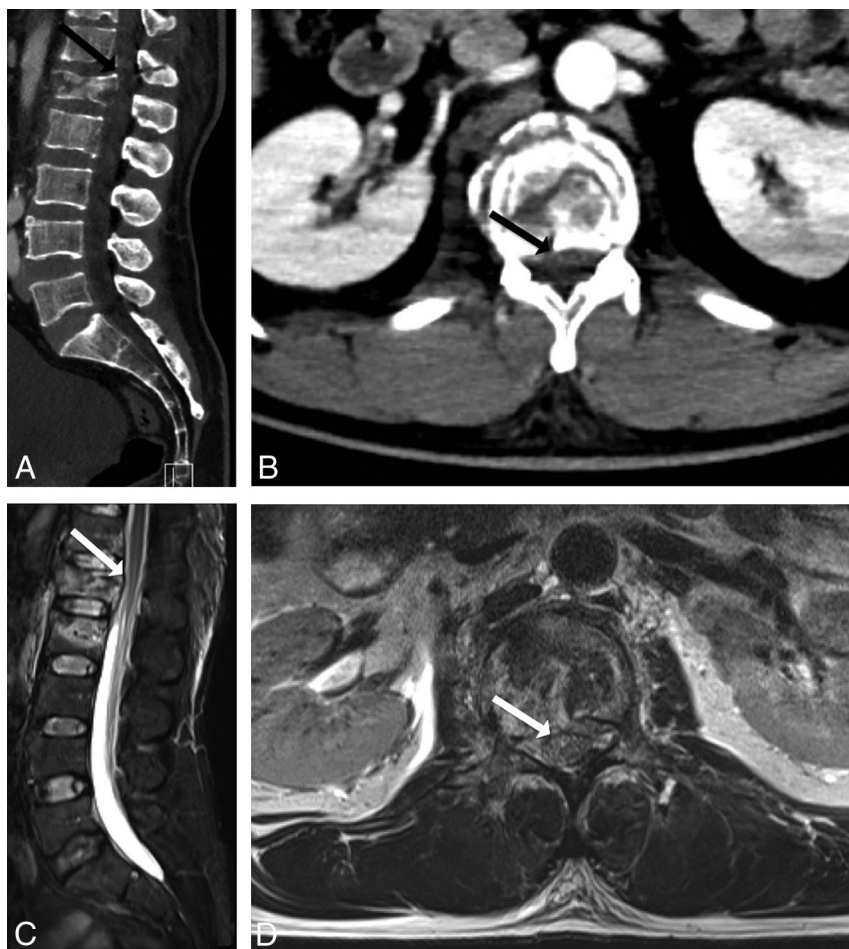

FIG 5. A 42-year-old woman with lumbar back pain following trauma. CT (A and B) demonstrates a burst fracture of L1 with retropulsion of bone into the spinal canal (*solid arrow*). Streak artifacts from bone and the patient's upper extremities obscure the margins of the thecal sac, and readers determined that CT-PTSE may be $\geq 50\%$. This case proved to represent a false-positive because MR imaging (C and D) demonstrates a PTSE of $<50\%$ and no evidence of cauda equina impingement.

decreasing the number of low-diagnostic-yield MR imaging examinations or shifting visits to primary care settings, where costs and the propensity for imaging may be less.¹⁵ In our study, we identified 97/151 (64%) patients with CT-PTSE of $<50\%$, none of whom had cauda equina impingement on MR imaging. Provided that there is a corresponding low clinical suspicion for CES, this represents nearly two-thirds of our patient population where MR imaging could have been deferred on the basis of CT results. Using the national average of combined technical and professional component 2016 Medicare payment rates for MRI and CT of the lumbar spine without contrast of \$245.26 and \$180.81 respectively, we determined that the estimated cost savings per 1000 patients imaged with CT would be approximately \$41,248. We recognize that this is likely a low estimate considering the higher costs paid by private commercial insurers and potential additional expenditures associated with hospital admissions or transferring patients to other facilities for MR imaging.¹³

There were several limitations to our study. We used a retrospective design and included both contrast and noncontrast CT examinations of the lumbar spine; however, there was no significant difference in our results when adjusting for the presence of

contrast. Most of our cases were degenerative and traumatic in etiology, and we had few cases of tumor, infection, or hemorrhage. The level of reader experience was also relatively low (9 years and 1 year, respectively); however, neither reader missed any case of cauda equina impingement, and increased reader experience might have improved the specificity and positive predictive value of results obtained in this study. Additionally, there are limitations related to the 50% PTSE threshold. While we did not encounter patients with a low-lying conus medullaris, it is possible that those patients could experience distal thoracic cord or conus impingement at a PTSE of $<50\%$. It is also possible that in patients with congenital spinal stenosis, a PTSE of $<50\%$ could result in cauda equina impingement.

Considering the aforementioned limitations of this study, the CT-PTSE marker to exclude cauda equina impingement may be best-suited for those with a low pretest clinical suspicion. Clinicians may choose to lower their threshold for obtaining MR imaging in cases of suspected infection, hemorrhage, tumor, congenital spinal stenosis, when symptoms or findings are localized to the thoracolumbar junction or in cases in which CT is degraded by artifacts.

These results should be validated in a larger prospective study.

Areas for additional future investigation may include optimizing CT scanning parameters to reduce artifacts and further improve the accuracy of the CT-PTSE imaging marker.

CONCLUSIONS

CT-PTSE of $\geq 50\%$ predicts significant spinal stenosis on MR imaging in patients with clinically suspected cauda equina syndrome. CT-PTSE $< 50\%$ appears to reliably rule out cauda equina impingement. This imaging marker may serve as an additional tool for the clinician in helping to decide whether MR imaging can be deferred, and it has the potential to lower associated health care costs.

REFERENCES

1. Fairbank J, Hashimoto R, Dailey A, et al. **Does patient history and physical examination predict MRI proven cauda equina syndrome?** *Evid Based Spine Care J* 2011;2:27–33 CrossRef Medline
2. American College of Radiology ACR Appropriateness Criteria 2015; www.acr.org/ac. Accessed August 10, 2016
3. Fraser S, Roberts L, Murphy E. **Cauda equina syndrome: a literature review of its definition and clinical presentation.** *Arch Phys Med Rehabil* 2009;90:1964–68 CrossRef Medline
4. Bell DA, Collie D, Statham PF. **Cauda equina syndrome: what is the correlation between clinical assessment and MRI scanning?** *Br J Neurosurg* 2007;21:201–03 CrossRef Medline
5. Chou R, Qaseem A, Owens DK, et al; Clinical Guidelines Committee of the American College of Physicians. **Diagnostic imaging for low back pain: advice for high-value health care from the American College of Physicians.** *Ann Intern Med* 2011;154:181–89 CrossRef Medline
6. Modic MT, Obuchowski NA, Ross JS, et al. **Acute low back pain and radiculopathy: MR imaging findings and their prognostic role and effect on outcome.** *Radiology* 2005;237:597–604 CrossRef Medline
7. Murray CJ, Lopez AD. **Measuring the global burden of disease.** *N Engl J Med* 2013;369:448–57 CrossRef Medline
8. Gitelman A, Hishmeh S, Morelli BN, et al. **Cauda equina syndrome: a comprehensive review.** *Am J Orthop (Belle Mead NJ)* 2008;37:556–62 Medline
9. Ahad A, Elsayed M, Tohid H. **The accuracy of clinical symptoms in detecting cauda equina syndrome in patients undergoing acute MRI of the spine.** *Neuroradiol J* 2015;28:438–42 CrossRef Medline
10. Lavy C, James A, Wilson-MacDonald J, et al. **Cauda equina syndrome.** *BMJ* 2009;338:b936 CrossRef Medline
11. Shah LM, Long D, Sanone D, et al. **Application of ACR appropriateness guidelines for spine MRI in the emergency department.** *J Am Coll Radiol* 2014;11:1002–04 CrossRef Medline
12. Mukherjee S, Thakur B, Crocker M. **Cauda equina syndrome: a clinical review for the frontline clinician.** *Br J Hosp Med (Lond)* 2013;74:460–64 CrossRef Medline
13. Friedman BW, Chilstrom M, Bijur PE, et al. **Diagnostic testing and treatment of low back pain in United States emergency departments: a national perspective.** *Spine (Phila Pa 1976)* 2010;35:E1406–11 CrossRef Medline
14. Henschke N, Maher CG, Ostelo RW, et al. **Red flags to screen for malignancy in patients with low-back pain.** *Cochrane Database Syst Rev* 2013;2:CD008686 CrossRef Medline
15. Mehrotra A, Liu H, Adams JL, et al. **Comparing costs and quality of care at retail clinics with that of other medical settings for 3 common illnesses.** *Ann Intern Med* 2009;151:321–28 CrossRef Medline