



Get Clarity On Generics

Cost-Effective CT & MRI Contrast Agents



FRESENIUS
KABI

WATCH VIDEO

AJNR

Jennifer McCarty

AJNR Am J Neuroradiol 2015, 36 (8) 1391

doi: <https://doi.org/10.3174/ajnr.P0007>

<http://www.ajnr.org/content/36/8/1391.citation>

This information is current as
of August 26, 2025.



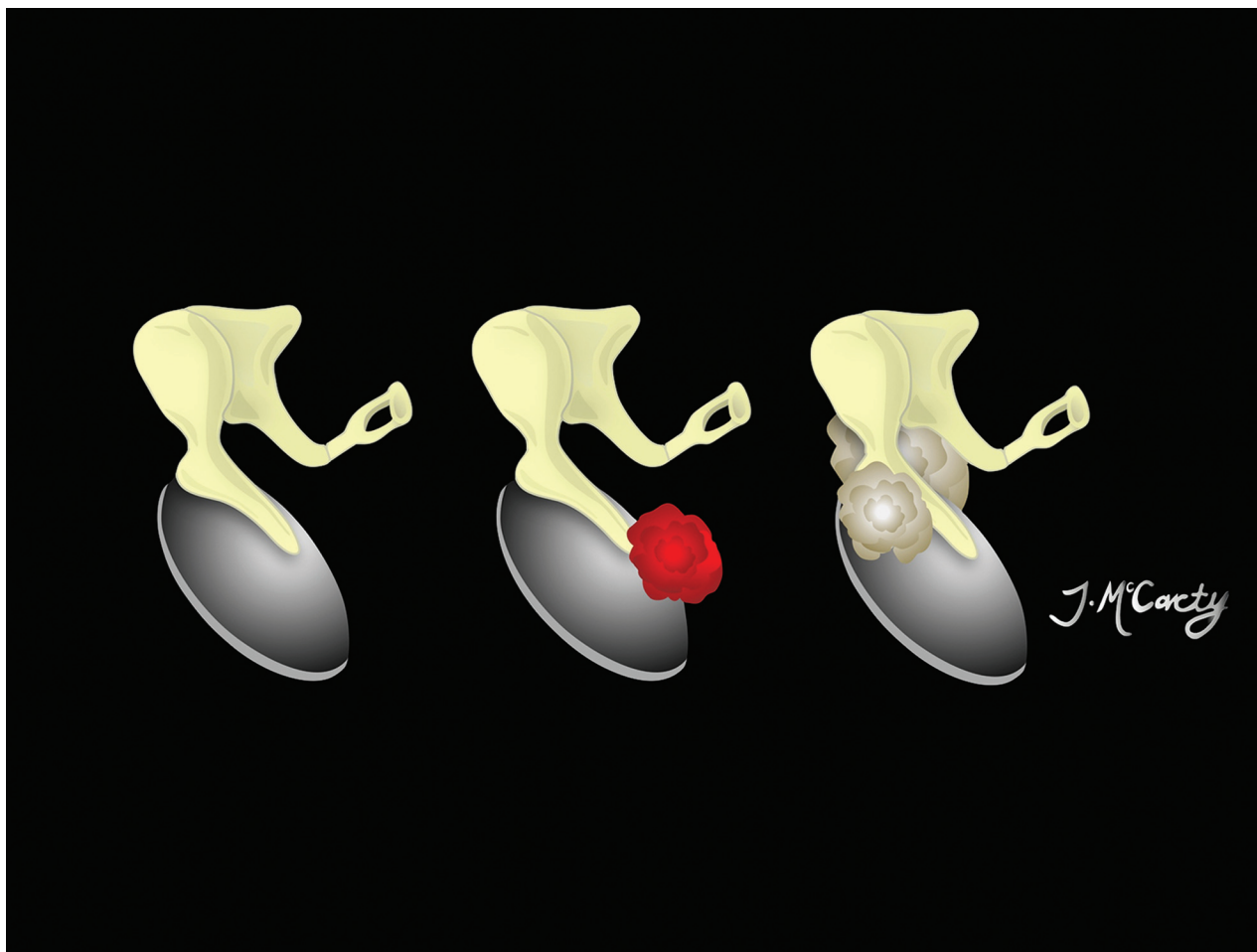

Ossicular Chain Trio: The normal ossicular chain (*left*), a red vascular glomus tympanicum involving the manubrium of the malleus (*middle*), and a pearly white cholesteatoma encompassing the malleus and incus (*right*). Drawn using the Inkpad app for iPad.

Jennifer McCarty, PGY5 Radiology Resident, University of Arkansas for Medical Sciences, Little Rock, Arkansas; jmccarty@uams.edu