



Get Clarity On Generics

Cost-Effective CT & MRI Contrast Agents

 **FRESENIUS
KABI**

[WATCH VIDEO](#)

AJNR

This information is current as
of August 14, 2025.

Patient-Specific Computational Hemodynamics of Intracranial Aneurysms from 3D Rotational Angiography and CT Angiography: An In Vivo Reproducibility Study

A.J. Geers, I. Larrabide, A.G. Radaelli, H. Bogunovic, M.
Kim, H.A.F. Gratama van Andel, C.B. Majoie, E. VanBavel
and A.F. Frangi

AJNR Am J Neuroradiol 2011, 32 (3) 581-586

doi: <https://doi.org/10.3174/ajnr.A2306>

<http://www.ajnr.org/content/32/3/581>

ORIGINAL
RESEARCH

A.J. Geers
I. Larrabide
A.G. Radaelli
H. Bogunovic
M. Kim
H.A.F. Gratama van
Andel
C.B. Majoie
E. VanBavel
A.F. Frangi



Patient-Specific Computational Hemodynamics of Intracranial Aneurysms from 3D Rotational Angiography and CT Angiography: An In Vivo Reproducibility Study

BACKGROUND AND PURPOSE: Patient-specific simulations of the hemodynamics in intracranial aneurysms can be constructed by using image-based vascular models and CFD techniques. This work evaluates the impact of the choice of imaging technique on these simulations.

MATERIALS AND METHODS: Ten aneurysms, imaged with 3DRA and CTA, were analyzed to assess the reproducibility of geometric and hemodynamic variables across the 2 modalities.

RESULTS: Compared with 3DRA models, we found that CTA models often had larger aneurysm necks ($P = .05$) and that most of the smallest vessels (between 0.7 and 1.0 mm in diameter) could not be reconstructed successfully with CTA. With respect to the values measured in the 3DRA models, the flow rate differed by $14.1 \pm 2.8\%$ (mean \pm SE) just proximal to the aneurysm and $33.9 \pm 7.6\%$ at the aneurysm neck. The mean WSS on the aneurysm differed by $44.2 \pm 6.0\%$. Even when normalized to the parent vessel WSS, a difference of $31.4 \pm 9.9\%$ remained, with the normalized WSS in most cases being larger in the CTA model ($P = .04$). Despite these substantial differences, excellent agreement ($\kappa \geq 0.9$) was found for qualitative variables that describe the flow field, such as the structure of the flow pattern and the flow complexity.

CONCLUSIONS: Although relatively large differences were found for all evaluated quantitative hemodynamic variables, the main flow characteristics were reproduced across imaging modalities.

ABBREVIATIONS: 3DRA = 3D rotational angiography; ACA = anterior cerebral artery; A_N = aneurysm neck area; BA = basilar artery; CFD = computational fluid dynamics; CTA = CT angiography; Δ = relative difference between the 3DRA and CTA models with respect to the 3DRA model; ICA = internal carotid artery; $LWSS_A$ = the portion of aneurysm wall under low WSS (<0.4 Pa) at end diastole; M = number of cases for which the value in the CTA model was lower than in the 3DRA model; MCA = middle cerebral artery; MCA M1 = MCA M1 segment; MCA M1-M2 = MCA M1-M2 bifurcation; $MWSS_A$ = maximum WSS on the aneurysm wall at peak systole; $NQ_A = Q_A/Q_P$; $NWSS_A = WSS_A/WSS_P$; $N90WSS_A = 90WSS_A$ normalized by the mean WSS on the aneurysm at peak systole; OSI = oscillatory shear index; Q_A = flow rate into the aneurysm; Q_P = flow rate in the parent vessel just proximal to the aneurysm; SE = standard error; VA = vertebral artery; V_A = aneurysm volume; $90WSS_A$ = 90th percentile value of the WSS on the aneurysm at peak systole; WSS = wall shear stress; WSS_A = mean WSS on the aneurysm wall; WSS_P = mean WSS on a segment of the parent vessel just proximal to the aneurysm

Degradative biologic processes in the arterial wall that lead to growth and rupture of intracranial aneurysms¹ have

Received March 2, 2010; accepted after revision July 20.

From the Center for Computational Imaging and Simulation Technologies in Biomedicine, Department of Information and Communication Technologies (A.J.G., I.L., A.G.R., H.B., M.K., A.F.F.), Universitat Pompeu Fabra, Barcelona, Spain; Networking Biomedical Research Center on Bioengineering, Biomaterials and Nanomedicine (A.J.G., I.L., A.G.R., H.B., M.K., A.F.F.), Barcelona, Spain; Institut Catalana de Recerca i Estudis Avançats (A.F.F.), Barcelona, Spain; and Departments of Biomedical Engineering and Physics (A.J.G., H.A.F.G.v.A., E.V.) and Radiology (A.J.G., C.B.M.), Academic Medical Center, University of Amsterdam, Amsterdam, the Netherlands.

This work was partially supported by the @neurIST Integrated Project (cofinanced by the European Commission through contract no. IST-027703) and the CD-TEAM grant funded by the Spanish Ministry of Science and Innovation. Support from Philips Healthcare B.V. and ANSYS Europe Ltd is also acknowledged.

Preliminary results of this work were presented at: International Intracranial Stent Meeting, May 18–20, 2008; Ankara, Turkey; and Institute of Electrical and Electronics Engineers International Symposium on Biomedical Imaging, June 28–July 1, 2009; Boston, Massachusetts.

Please address correspondence to A.F. Frangi, PhD, Center for Computational Imaging and Simulation Technologies in Biomedicine, Department of Information and Communication Technologies, Universitat Pompeu Fabra, Carrer Roc Boronat 138, 08018 Barcelona, Spain; e-mail: alejandro.frangi@upf.edu



Indicates open access to non-subscribers at www.ajnr.org

been related to intra-aneurysmal hemodynamics.^{2–4} CFD simulations have been used to gain insight into the patient-specific hemodynamics and could potentially assist rupture-risk assessment^{5–9} and treatment planning.^{10–16}

Vascular models can be constructed through segmentation of 3DRA and CTA images. Compared with CTA, 3DRA produces images with higher contrast, higher spatial resolution, and lower visibility of bone,^{17–19} which lead to better segmentation results²⁰ and superior anatomic accuracy.^{21–23} However, acquisition of 3DRA images involves the introduction of a catheter into the cerebral vasculature to locally inject contrast agent, making it more invasive than CTA, in which contrast is injected in a peripheral vein.^{24,25} As a result of this trade-off, 3DRA is often used before and during treatment, whereas CTA is often used for diagnosis and follow-up studies.²⁶

To the best of our knowledge, the reproducibility of hemodynamic simulations based on in vivo images from different



Indicates article with supplemental on-line table.

DOI 10.3174/ajnr.A2306

Table 1: Clinical information of patient population						
Patient			Aneurysm			
No.	Sex	Age (yr)	No.	Side	Location	Rupture
1	F	45	1	Right	MCA M1-M2	Yes
			2	Left	MCA M1-M2	No
2	F	74	3	Left	ICA	Yes
3	F	37	4	Right	MCA M1	No
			5	Right	MCA M1	No
4	F	43	6	Right	MCA M1-M2	No
			7	Left	MCA M1	No
			8	Right	MCA M1	No
			9	Right	MCA M1-M2	Yes
			10	Midline	BA tip	No

modalities is yet unknown. Previous studies did show that among all input parameters of the modeling pipeline, the vascular geometry has the greatest impact on its output.^{27,28} Because the choice of imaging technique may affect the vascular geometry, it could give rise to differences in hemodynamic predictions. To investigate this issue, we conducted a study comparing simulations with 3DRA- and CTA-based vascular models of 10 aneurysms.

Materials and Methods

Patient Population

Clinical data were obtained at the department of radiology of the Academic Medical Center, Amsterdam, the Netherlands, for a study including 108 patients imaged with both 3DRA and CTA within a 3-day interval.²⁹ Approval from the institutional review board was obtained for review of anonymized medical records and images. As part of this study, the quality of CTA images was rated by 2 experienced clinicians. From a subgroup of 80 patients with the highest quality images, 4 patients with 10 aneurysms were randomly chosen for our study (Table 1).

Imaging Protocols

3DRA images were acquired with a single-plane angiographic unit (Integris Allura Neuro; Philips Healthcare, Best, the Netherlands). Nonionic contrast agent (320 mg I/mL of iodixanol, Visipaque; GE Healthcare, Cork, Ireland) was injected through a 6F catheter positioned in the ICA or VA. One hundred images were acquired during a 240° rotational run in 8 seconds with 15–21 mL of contrast agent at 3 mL/s. A 3D image of the region of interest was reconstructed with a 256 × 256 × 256 matrix on a dedicated workstation.

CTA images were acquired with a 4-section spiral CT scanner (Somatom, Sensation 4; Siemens, Erlangen, Germany). Eighty to 100 mL of nonionic contrast agent (320 mg I/mL of iodixanol, Visipaque) was injected in a cubital vein at a rate of 4 mL/s. Scanning delay was automatically adjusted by a bolus-tracking technique. Parameters were set as follows: 120 kV, 250 mAs, 4 × 1 mm detector collimation, pitch of 0.875, section thickness of 1.3 mm, increment of 0.5 mm, 512 × 512 matrix, H30f reconstruction kernel.²⁹

Vascular Modeling

Patient-specific vascular models were constructed from the image datasets by using a completely automatic geodesic active regions segmentation algorithm.²⁰ This approach drives the evolution of geometric deformable models toward the vascular boundaries on the basis of minimal local curvature (internal force) and a combination of

region-based information and image-gradient maps (external force). Region-based information is used to initialize the model and prevents the leakage of the evolving front when the image gradient is weak. The accuracy of the segmentation algorithm was recently investigated for both 3DRA and CTA.²⁰ In a study of 10 clinical datasets, the technique compared favorably with other techniques, showing a high overlap with respect to the ground truth (91.13% and 73.31% for 3DRA and CTA, respectively) and an error distance to the ground truth close to the in-plane resolution (0.40 and 0.38 mm, respectively).

The segmentation process outputs a surface mesh representing the vascular boundaries. Subsequently, postprocessing operations were applied manually to separate touching vessels, extrude poorly segmented in- and outlets, smooth the surface, and improve the mesh quality. Operations were executed with ReMESH, Version 2.0 (IMATI-GE/CNR, Genova, Italy).³⁰

From this point on, we will refer to vascular models obtained from 3DRA or CTA images and their corresponding CFD simulations as 3DRA and CTA models, respectively.

Blood Flow Modeling

Unstructured meshes containing tetrahedral and prismatic elements were created with ICEM CFD, Version 11.0 (ANSYS, Canonsburg, Pennsylvania). Element sizes ranged between 0.1 and 0.2 mm, with smaller elements in high curvature regions. Three prismatic boundary layers with a total thickness of approximately 0.15 mm covered the vessel wall to locally ensure an accurate definition of the velocity gradient. On average, meshes consisted of 0.4 million nodes and 1.5 million elements.

Transient CFD simulations were created with CFX, Version 11.0 (ANSYS), which uses a finite volume approach to solve the Navier-Stokes equations. Blood was modeled as an incompressible Newtonian fluid ($\rho = 1060 \text{ kg/m}^3$, $\mu = 0.004 \text{ Pa} \cdot \text{s}$). The vessel wall was assumed to be rigid with a no-slip boundary condition. A straight inlet extension was added to the image-based vasculature, and a parabolic velocity profile was imposed at the inlet of the extension. Because patient-specific flow information was not available, a flow rate waveform from a healthy volunteer acquired with phase-contrast MR imaging described the pulsatile flow conditions at the inlet. This waveform was scaled to obtain a physiologically realistic mean WSS of 1.5 Pa near the inlet of the 3DRA model.³¹ To prevent hemodynamic discrepancies further downstream due to a difference in inflow conditions, we chose an equal inflow rate for the corresponding CTA model. We will elaborate on this modeling choice further in the “Discussion”. Traction-free boundary conditions were prescribed at all outlets. Time steps were chosen to be 0.003 seconds around peak systole, when the time-derivative of the flow rate was relatively large, and 0.02 seconds elsewhere. To reduce initial transients, we computed 2 complete cardiac cycles and data of the second cardiac cycle were stored and analyzed.

Data Analysis

Quantitative geometric and hemodynamic variables were measured in both models. Unless otherwise stated, the time-averaged flow field was analyzed. The aneurysm neck area and the volume of the aneurysm were measured to quantify features of the aneurysm geometry. The distribution of flow was described by measuring the flow rate in the parent vessel just proximal to the aneurysm, the flow rate into the aneurysm, and their ratio to normalize the flow rate into the aneurysm. The WSS plays an important role in the development of aneurysms.³ We, therefore, measured the mean WSS on a segment of the

parent vessel just proximal to the aneurysm, the mean WSS on the aneurysm wall, and their ratio to normalize the WSS on the aneurysm wall. Normalized measurements were included to differentiate discrepancies in hemodynamic patterns from scaling of hemodynamic variables as a result of differences in vessel size and differences in flow divisions at proximal bifurcations. Furthermore, we evaluated 2 WSS-derived quantitative variables that have been associated with a clinical history of rupture: the portion of aneurysm wall under low WSS (< 0.4 Pa) at end diastole⁸ and the maximum WSS on the aneurysm wall at peak systole.^{5,9} In addition to the latter, 2 other measures of high WSS were evaluated: the 90th percentile value of the WSS on the aneurysm at peak systole and this percentile normalized by the mean WSS on the aneurysm at peak systole.

For each variable, the relative difference between the 2 models with respect to the 3DRA model was determined. The mean and SE of this difference over all 10 cases were calculated. The number of cases for which the value in the CTA model was lower than that in the 3DRA model was determined for each variable. The Wilcoxon signed rank test was used to test the significance of the differences between the 2 models. Differences were considered statistically significant for $P \leq .05$.

The intra-aneurysmal flow field was characterized using qualitative variables that have been proposed by Castro et al⁵ and Cebal et al,⁶ namely the location and size of the impingement region on the aneurysm wall; the size of the inflow jet in the aneurysm; and the flow complexity, stability, and pattern type in the aneurysm. Data were obtained by 2 independent observers through inspection of streamlines color-coded with the magnitude of the velocity and color maps of the WSS and the OSI. The OSI describes the oscillatory nature of the WSS during the cardiac cycle with 0 and 0.5 representing minimum and maximum oscillation, respectively.³² The hemodynamic results were examined for the flow field at end diastole and peak systole and for the time-averaged flow field. Agreement between the 2 imaging modalities and agreement between the 2 observers were tested with free-marginal κ statistics.³³ Agreement was categorized as poor ($\kappa < 0.20$), fair ($0.20 < \kappa < 0.40$), moderate ($0.40 < \kappa < 0.60$), good ($0.60 < \kappa < 0.80$), or excellent ($\kappa \geq 0.80$).

Results

Main Observations

The flow rate in the parent vessel, measured just proximal to the aneurysm, differed by $14.1 \pm 2.8\%$ (mean \pm SE) due to geometric differences in proximal bifurcations that affected their flow splits (On-line Table). In some cases, bifurcations to smaller vessels, such as the ophthalmic artery or the anterior choroidal artery, were missing in the CTA model but were successfully reconstructed in the 3DRA model. Naturally, these variations gave rise to differences in the flow split. Most of the missing small vessels were < 1 mm in diameter (measured in the 3DRA model), whereas the smallest vessels in 3DRA models were approximately 0.7 mm in diameter. The segmentation algorithm failed to preserve these vessels due to the lower spatial resolution of CTA and the presence of bone tissue near vascular structures.

The lower spatial resolution of CTA also made it difficult for the segmentation algorithm to distinguish vascular structures that were in close proximity to each other. As a result, the aneurysm neck was significantly wider in CTA models ($\Delta = 33.0 \pm 8.3\%$, $P = .05$). This affected the flow split at the aneurysm neck, which is reflected in a $35.9 \pm 9.8\%$ difference in the

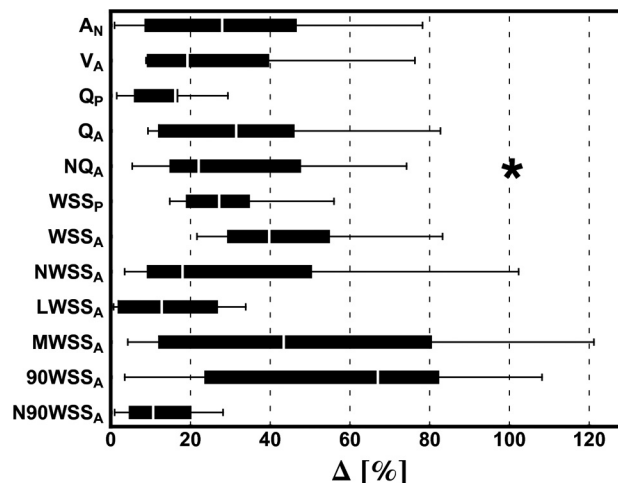

Fig 1. Boxplot showing the distribution of differences for each geometric and hemodynamic variable among the 10 aneurysms. Outliers, marked with an asterisk, are defined as data points that are > 1.5 times the interquartile range above the upper or below the lower quartile.

normalized inflow into the aneurysm. The difference in mean WSS on the aneurysm wall was relatively large ($\Delta = 44.2 \pm 6.0\%$, $P = .43$). However, the difference slightly decreased after normalization, and this variable was found to be significantly higher in CTA models ($\Delta = 31.4 \pm 9.9\%$, $P = .04$). Regarding the 2 variables that have been associated with rupture, the differences were relatively large for the maximum WSS on the aneurysm wall at peak systole ($\Delta = 47.9 \pm 11.9\%$, $P = .85$) and relatively small for the portion of aneurysm wall under low WSS (< 0.4 Pa) at end diastole ($\Delta = 13.7 \pm 4.0\%$, $P = .11$). As an alternative to quantify high WSS on the aneurysm, N90WSS gave relatively small differences between both modalities ($\Delta = 12.6 \pm 4.0\%$, $P = .85$).

Overall, differences in geometric and hemodynamic variables appeared to be relatively large and varied considerably from one aneurysm to another (Fig 1). However, the main blood flow characteristics were often the same for the 3DRA and CTA models. Excellent agreement was found between the 3DRA and CTA models for all evaluated qualitative variables (κ -values ranging from 0.9 to 1.0) with the interobserver variability being slightly higher (κ -values ranging from 0.8 to 1.0) (Table 2). We qualitatively assessed the OSI distributions to be moderately similar; although corresponding regions of high OSI could often be recognized, there were clear differences in more detailed features.

Representative Cases

To shed more light on the output of our experiments and to better understand the relationship between geometric and hemodynamic differences, we present 4 representative cases for further discussion. Numeric data are provided in the On-line Table and visualizations of the hemodynamic simulations are presented in Fig 2.

Aneurysm 1 was located on the MCA M1-M2 and had ruptured before image acquisition. The flow rate in the parent vessel and the inflow into the aneurysm were similar (16.1% and 9.9% , higher in the CTA model, respectively). Also, agreement was found for all studied qualitative variables. The mean WSS on the aneurysm wall was 61.9% larger in the CTA

Table 2: Intermodality and interobserver agreement for qualitative hemodynamic variables

Variable	No. of Categories	κ_{modality}		κ_{observer}	
		κ	Agreement	κ	Agreement
Impingement location	3	0.95	Excellent	0.76	Good
Impingement region size	2	1	Excellent	1	Excellent
Jet size	2	1	Excellent	1	Excellent
Flow complexity	2	0.9	Excellent	1	Excellent
Flow stability	2	0.9	Excellent	0.81	Excellent
Flow pattern type	3	0.95	Excellent	0.76	Good

model. After normalization to the WSS on the parent vessel wall, this difference was 20.2%.

Aneurysm 6 was located on the MCA M1-M2 and was unruptured at the moment of image acquisition. Compared with the other 9 cases, the 24.5% lower flow rate in the parent vessel of the CTA model was a relatively large difference. By measuring the outflow through all outlets, we could deduce 2 main geometric sources: First, the geometric difference in the bifurcation from the ICA to the ACA and MCA led to a larger outflow through the ACA in the CTA model. Second, the outflow through the branching vessels near the 2 proximal aneurysms was relatively much larger. Aneurysm 6 had a more complex flow pattern in the 3DRA model. It appears that the aneurysm shape in this model was more bottle-necked than that in the CTA model, which disrupted the inflow and created a high WSS area at the neck. When we reviewed the evolution of the WSS distribution over the cardiac cycle, the 3DRA model clearly showed a shift of the impingement region on the aneurysm wall, whereas the impingement region in the CTA model was spatially static. This instability of flow in the 3DRA model was also apparent from the large region on the aneurysm wall with high OSI values.

Aneurysm 9 was located on the MCA M1-M2 and had ruptured before image acquisition. In the CTA model, the flow rate into the aneurysm was 34.2% larger and the mean WSS on

the aneurysm wall was 54.8% larger. Geometrically, the main difference between the 2 models was the 66.0% larger aneurysm neck area in the CTA model. This effectively led to the partial elimination of a bulge at the distal end of the neck, which was apparent in the 3DRA model. After the split at the aneurysm neck, the main flow jet detached from the aneurysm wall and created a second impingement region farther up the aneurysm sac. As a result, the bulge formed a relatively large region of low flow and low WSS. Due to the partial elimination of the bulge, this low-flow region was much less pronounced in the CTA model.

Aneurysm 10 was located on the basilar tip and was unruptured at the moment of image acquisition. We found relatively small differences of <35% for all quantitative hemodynamic variables. For all qualitative hemodynamic variables, both observers found agreement between the 2 models. We did recognize the imaging artifacts reported by Jou et al,³⁴ in which the top of the basilar tip aneurysm appeared to be flattened in the 3DRA image and, thus, in the 3DRA-model. However, besides a slight disruption in the curve of the main flow jet at the aneurysm top, which slightly increased the WSS magnitude at that location, no major hemodynamic differences were observed between the 2 models.

Discussion

The purpose of this study was to assess the impact of the imaging technique on image-based computational hemodynamic simulations of intracranial aneurysms. To this end, we conducted a study comparing simulations with 3DRA- and CTA-based vascular models of 10 aneurysms. Although relatively large discrepancies—exceeding normal physiologic variation³⁵—were found between 3DRA and CTA models for quantitative hemodynamic variables, the visual categorization of flow characteristics was mostly reproduced across modalities and observers.

Hemodynamic simulations are believed to be sensitive to

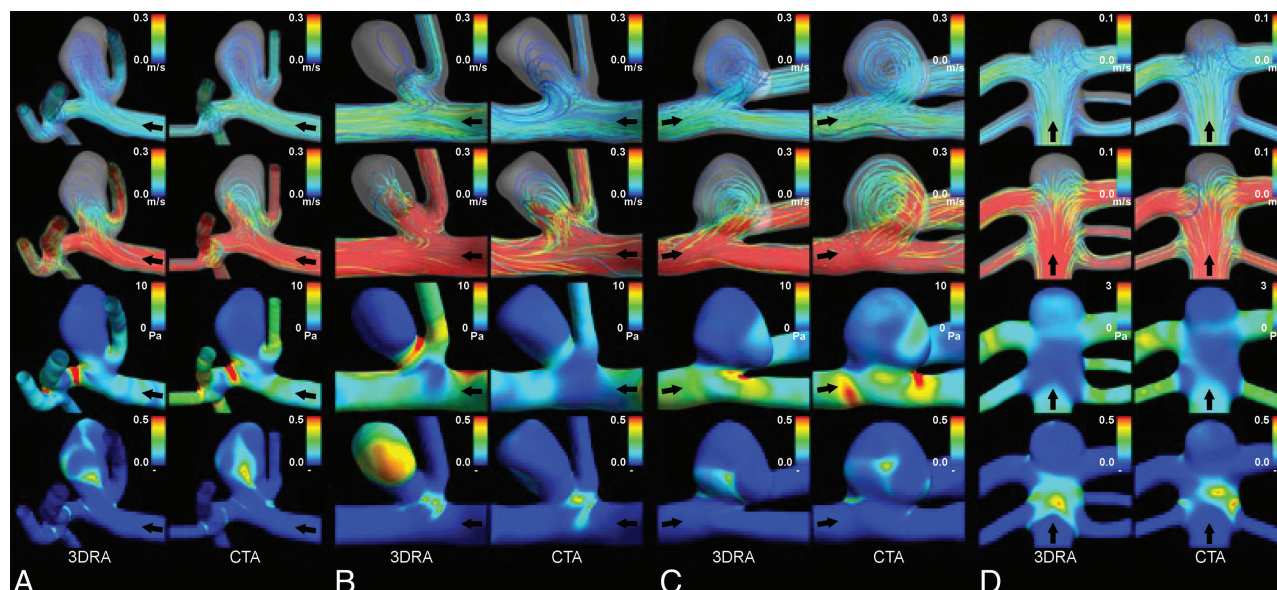

Fig 2. Visualizations of hemodynamic results for aneurysms 1 (A), 6 (B), 9 (C), and 10 (D). The view was chosen to most clearly present the main hemodynamic features. Displayed are streamlines color-coded with the velocity magnitude representing the flow fields at end diastole (row 1) and peak systole (row 2), the time-averaged WSS magnitude (row 3), and the OSI (row 4). Black arrows indicate the direction of flow.

the geometry of image-based vascular models,^{27,28} which in turn depends on a number of aspects, including the imaging technique, image quality, segmentation algorithm, and manual postprocessing of surface meshes. To investigate the sensitivity of hemodynamic simulations to the latter, Cebral et al²⁷ let 3 modelers each reconstruct vascular models of 4 aneurysms and compared the computed hemodynamics. With results similar to those of our current study, they found that the differences in geometry did not alter the main flow characteristics in most cases. In the same work, they reported that small vessels branching off the parent vessel did not cause substantial differences in the intra-aneurysmal flow patterns, and Dempere-Marco et al³⁶ came to the same conclusion after comparing rigid and nonrigid wall conditions. However, as demonstrated by Castro et al,³⁷ including an anatomically realistic parent vessel in the vascular model instead of a straight extrusion did prove essential to reproduce the main flow characteristics.

Besides the vascular geometry, the impact of the flow-rate waveform has also received much attention.^{27,35,38-40} Hoi et al⁴¹ found differences in ICA and VA waveform shapes between young and older adults but concluded on the basis of a CFD study³⁹ of the carotid bifurcation that the computed hemodynamics are relatively robust to the assumed waveform shape in comparison with assumptions made on the time-averaged flow rate, and especially in comparison with geometry-related uncertainties. Venugopal et al³⁸ similarly stressed the relative importance of the assumed flow rate and the outflow ratios in comparison with the assumed heart rate. Other studies evaluated the intra-aneurysmal hemodynamics during rest and exercise conditions, which essentially combined the change in waveform shape, flow rate, and heart rate. Bowker et al³⁵ found that the overall flow patterns did not significantly change with a heart rate increase from 70 to 121 beats per minute and a flow-rate increase of 8%. However, Jiang and Strother⁴⁰ increased the heart rate from 60 to 150 beats per minute and the flow rate 21% and reported that the overall flow patterns did change significantly. Both studies observed large variations in hemodynamic changes for different aneurysm geometries, which raises the interesting question of whether hemodynamic differences between 3DRA and CTA models would change under exercise conditions. The results presented in the current work are based on rest flow conditions, and caution is warranted with generalizations across physiologic conditions. Future investigation may provide additional value by comparing 3DRA and CTA models for exercise flow conditions.

To describe the main flow characteristics, Castro et al⁵ introduced and studied qualitative hemodynamic variables. In a data base of 62 cases, these authors found that ruptured aneurysms had complex unstable flow patterns, small impingement regions, and small inflow jet sizes, whereas unruptured aneurysms had simple stable flow patterns, large impingement regions, and large inflow jet sizes. Our study showed that these variables are mostly independent of the choice for 3DRA or CTA for construction of the vascular model. We, therefore, suggest that CTA might suffice for risk assessment based on predicted hemodynamics.

As part of the present study, we compared quantitative variables that have been correlated to aneurysmal rupture to

illustrate the potential variability due to the choice of imaging technique. Jou et al⁸ studied 26 aneurysms at the ICA and observed that the portion of the aneurysm dome with a WSS lower than 0.4 Pa at end diastole was significantly higher in ruptured aneurysms. We evaluated this variable for our 10 aneurysms and found a 13.7% difference between the 3DRA and CTA models ($\Delta = 13.7 \pm 4.0\%$, $P = .11$). Castro et al⁵ studied 26 aneurysms at the anterior communicating artery and observed that the maximum WSS on the aneurysm at peak systole was significantly higher in ruptured aneurysms. We found a 47.9% difference between the 3DRA and CTA models ($\Delta = 47.9 \pm 11.9\%$, $P = .85$). As an alternative measure of high WSS, we proposed the 90th percentile value of the WSS normalized by the mean WSS on the aneurysm at peak systole, which had a higher reproducibility ($\Delta = 12.6 \pm 4.0\%$, $P = .85$).

To prevent the difference in the inflow rate propagating to the intra-aneurysmal hemodynamics, we chose to impose the same inflow rate on the 3DRA and the CTA models. Because patient-specific data were unavailable, the inflow rate was estimated on the basis of the inlet diameter so that the WSS near the inlet was 1.5 Pa. Inlets of cerebral vascular models are usually located on either the ICA or the VA, which both run through the skull base. For 3DRA segmentation, proximity of vasculature to bone poses no difficulty. However, in CTA images, the intensity values of bone and contrast agent overlap; this overlap makes it challenging for the algorithm to segment near-bone vasculature. As a result, CTA models are anatomically less accurate in the lower parts of the ICA and VA²⁰ and, therefore, should not be used to estimate the inflow rate. In our study, we found that the inlet area of the CTA model was, in 8 of 10 cases, smaller ($\Delta = 20.0 \pm 3.5\%$, $P = .11$), which would lead to a significantly smaller inflow rate ($\Delta = 29.3 \pm 5.2\%$, $P = .05$). Instead, we chose to obtain a physiologic estimation of the inflow rate on the basis of the 3DRA model and used the same value for both models.

In this study, a 4-section CT scanner was used to acquire the CTA data. However, the development of CT scanners is advancing rapidly and 16-, 64-, or even 320-section CT scanners are widespread or will become available soon. With the increasing number of detector rows, larger volumes are covered in a single rotation and scanning times are reduced. Also, the use of thinner sections leads to a higher out-of-plane resolution. However, the in-plane spatial resolution mainly depends on the detector geometry and the convolution kernel and is not substantially improved in 16- or 64-section CTA.⁴² Although some increase in anatomic accuracy has been found,⁴³ the minimal improvement in spatial resolution will not substantially resolve the issues brought forward in this study, such as the omission of small vessels, the widening of the aneurysm neck, and the bone-related segmentation issues.

Conclusions

The purpose of this study was to assess the impact of the imaging technique on image-based computational hemodynamic simulations of intracranial aneurysms. We addressed this by conducting a study comparing simulations with 3DRA- and CTA-based vascular models of 10 aneurysms. Differences in quantitative hemodynamic variables were rela-

tively large, with mean values varying from 14.1% for the flow rate in the parent vessel to 44.2% for the mean WSS on the aneurysm sac. However, for qualitative variables such as the flow pattern and the flow complexity, we found excellent agreement ($\kappa \geq 0.9$) between both image modalities. Although hemodynamic simulations should ideally be available to clinicians at all stages of the patient care cycle and throughout all imaging modalities, currently one can possibly reliably approximate and refer to only the main flow characteristics.

Acknowledgments

We thank Marieke Romijn of the Academical Medical Center in Amsterdam for kindly supplying image acquisition protocols and clinical details of each aneurysm.

References

1. Frosen J, Piippo A, Paetau A, et al. Remodeling of saccular cerebral artery aneurysm wall is associated with rupture: histological analysis of 24 unruptured and 42 ruptured cases. *Stroke* 2004;35:2287–93
2. Gonzalez CF, Cho YI, Ortega HV, et al. Intracranial aneurysms: flow analysis of their origin and progression. *AJNR Am J Neuroradiol* 1992;13:181–88
3. Hashimoto T, Meng H, Young WL. Intracranial aneurysms: links among inflammation, hemodynamics and vascular remodeling. *Neurol Res* 2006;28:372–80
4. Kayembe KN, Sasahara M, Hazama F. Cerebral aneurysms and variations in the circle of Willis. *Stroke* 1984;15:846–50
5. Castro MA, Putman CM, Sheridan MJ, et al. Hemodynamic patterns of anterior communicating artery aneurysms: a possible association with rupture. *AJNR Am J Neuroradiol* 2009;30:297–302
6. Cebal JR, Castro MA, Burgess JE, et al. Characterization of cerebral aneurysms for assessing risk of rupture by using patient-specific computational hemodynamics models. *AJNR Am J Neuroradiol* 2005;26:2550–59
7. Cebal JR, Hendrickson S, Putman CM. Hemodynamics in a lethal basilar artery aneurysm just before its rupture. *AJNR Am J Neuroradiol* 2009;30:95–98
8. Jou LD, Lee DH, Morsi H, et al. Wall shear stress on ruptured and unruptured intracranial aneurysms at the internal carotid artery. *AJNR Am J Neuroradiol* 2008;29:1761–67
9. Castro M, Putman C, Radaelli A, et al. Hemodynamics and rupture of terminal cerebral aneurysms. *Acad Radiol* 2009;16:1201–07
10. Cebal JR, Lohner R. Efficient simulation of blood flow past complex endovascular devices using an adaptive embedding technique. *IEEE Trans Med Imaging* 2005;24:468–76
11. Cha KS, Balaras E, Lieber BB, et al. Modeling the interaction of coils with the local blood flow after coil embolization of intracranial aneurysms. *J Biomech Eng* 2007;129:873–79
12. Kakalis NM, Mitsos AP, Byrne JV, et al. The haemodynamics of endovascular aneurysm treatment: a computational modelling approach for estimating the influence of multiple coil deployment. *IEEE Trans Med Imaging* 2008;27:814–24
13. Kim M, Levy EI, Meng H, et al. Quantification of hemodynamic changes induced by virtual placement of multiple stents across a wide-necked basilar trunk aneurysm. *Neurosurgery* 2007;61:1305–12
14. Larrabide I, Radaelli A, Frangi AF. Fast virtual stenting with deformable meshes: application to intracranial aneurysms. In: *Proceedings of Medical Image Computing and Computer-Assisted Intervention*, New York. September 6–10, 2008:790–97
15. Liou TM, Li YC. Effects of stent porosity on hemodynamics in a sidewall aneurysm model. *J Biomech* 2008;41:1174–83
16. Radaelli AG, Augsburger L, Cebal JR, et al. Reproducibility of haemodynamical simulations in a subject-specific stented aneurysm model: a report on the Virtual Intracranial Stenting Challenge 2007. *J Biomech* 2008;41:2069–81. Epub 2008 Jun 25
17. Anxionnat R, Bracard S, Ducrocq X, et al. Intracranial aneurysms: clinical value of 3D digital subtraction angiography in the therapeutic decision and endovascular treatment. *Radiology* 2001;218:799–808
18. Sugahara T, Korogi Y, Nakashima K, et al. Comparison of 2D and 3D digital subtraction angiography in evaluation of intracranial aneurysms. *AJNR Am J Neuroradiol* 2002;23:1545–52
19. White PM, Wardlaw JM, Easton V. Can noninvasive imaging accurately depict intracranial aneurysms? A systematic review. *Radiology* 2000;217:361–70
20. Hernandez M, Frangi AF. Non-parametric geodesic active regions: method and evaluation for cerebral aneurysms segmentation in 3DRA and CTA. *Med Image Anal* 2007;11:224–41. Epub 2007 Feb 25
21. Pötin M, Gailloud P, Bidaut L, et al. CT angiography, MR angiography and rotational digital subtraction angiography for volumetric assessment of intracranial aneurysms: an experimental study. *Neuroradiology* 2003;45:404–09
22. Tanoue S, Kiyosue H, Kenai H, et al. Three-dimensional reconstructed images after rotational angiography in the evaluation of intracranial aneurysms: surgical correlation. *Neurosurgery* 2000;47:866–71
23. van Rooij WJ, Sprengers ME, de Gast AN, et al. 3D rotational angiography: the new gold standard in the detection of additional intracranial aneurysms. *AJNR Am J Neuroradiol* 2008;29:976–79
24. Cloft HJ, Joseph GJ, Dion JE. Risk of cerebral angiography in patients with subarachnoid hemorrhage, cerebral aneurysm, and arteriovenous malformation: a meta-analysis. *Stroke* 1999;30:317–20
25. Willinsky RA, Taylor SM, TerBrugge K, et al. Neurologic complications of cerebral angiography: prospective analysis of 2,899 procedures and review of the literature. *Radiology* 2003;227:522–28
26. Brisman JL, Song JK, Newell DW. Cerebral aneurysms. *N Engl J Med* 2006;355:928–39
27. Cebal JR, Castro MA, Appanaboyina S, et al. Efficient pipeline for image-based patient-specific analysis of cerebral aneurysm hemodynamics: technique and sensitivity. *IEEE Trans Med Imaging* 2005;24:457–67
28. Thomas JB, Milner JS, Rutt BK, et al. Reproducibility of image-based computational fluid dynamics models of the human carotid bifurcation. *Ann Biomed Eng* 2003;31:132–41
29. Romijn M, Gratama van Andel HA, van Walderveen MA, et al. Diagnostic accuracy of CT angiography with matched mask bone elimination for detection of intracranial aneurysms: comparison with digital subtraction angiography and 3D rotational angiography. *AJNR Am J Neuroradiol* 2008;29:134–39
30. Attene M, Falcidieno B. ReMESH: an interactive environment to edit and repair triangle meshes. In: *Proceedings of IEEE International Conference on Shape Modeling and Applications*, Matsushima, Japan. June 14–16, 2006:271–76
31. Reneman RS, Arts T, Hoeks AP. Wall shear stress, an important determinant of endothelial cell function and structure, in the arterial system in vivo: discrepancies with theory. *J Vasc Res* 2006;43:251–69
32. Ku DN, Giddens DP, Zarins CK, et al. Pulsatile flow and atherosclerosis in the human carotid bifurcation: positive correlation between plaque location and low oscillating shear stress. *Arteriosclerosis* 1985;5:293–302
33. Brennan RL, Prediger DJ. Coefficient kappa: some uses, misuses, and alternatives. *Educ and Psychol Meas* 1981;41:687–99
34. Jou LD, Mohamed A, Lee DH, et al. 3D rotational digital subtraction angiography may underestimate intracranial aneurysms: findings from two basilar aneurysms. *AJNR Am J Neuroradiol* 2007;28:1690–92
35. Bowker TJ, Watton PN, Summers PE, et al. Rest versus exercise hemodynamics for middle cerebral artery aneurysms: a computational study. *AJNR Am J Neuroradiol* 2010;31:317–23
36. Dempere-Marco L, Oubel E, Castro MA, et al. CFD analysis incorporating the influence of wall motion: application to intracranial aneurysms. In: *Proceedings of Medical Image Computing and Computer-Assisted Intervention*, Copenhagen, Denmark. October 1–6, 2006:438–45
37. Castro MA, Putman CM, Cebal JR. Computational fluid dynamics modeling of intracranial aneurysms: effects of parent artery segmentation on intraneurysmal hemodynamics. *AJNR Am J Neuroradiol* 2006;27:1703–09
38. Venugopal P, Valentino D, Schmitt H, et al. Sensitivity of patient-specific numerical simulation of cerebral aneurysm hemodynamics to inflow boundary conditions. *J Neurosurg* 2007;106:1051–60
39. Hoi Y, Wasserman BA, Lakatta EG, et al. Carotid bifurcation hemodynamics in older adults: effect of measured versus assumed flow waveform. *J Biomech Eng* 2010;132:071006
40. Jiang JF, Strother C. Computational fluid dynamics simulations of intracranial aneurysms at varying heart rates: a “patient-specific” study. *J Biomech Eng* 2009;131:091001
41. Hoi Y, Wasserman BA, Xie YJ, et al. Characterization of volumetric flow rate waveforms at the carotid bifurcations of older adults. *Physiol Meas* 2010;31:291–302
42. Lell MM, Anders K, Uder M, et al. New techniques in CT angiography. *Radiographics* 2006;26:S45–62
43. McKinney AM, Palmer CS, Truwitt CL, et al. Detection of aneurysms by 64-section multidetector CT angiography in patients acutely suspected of having an intracranial aneurysm and comparison with digital subtraction and 3D rotational angiography. *AJNR Am J Neuroradiol* 2008;29:594–602