



Get Clarity On Generics

Cost-Effective CT & MRI Contrast Agents



FRESENIUS
KABI

WATCH VIDEO

AJNR

Perforator Infarction after Placement of a Pipeline Flow-Diverting Stent for an Unruptured A1 Aneurysm

W.J. van Rooij and M. Sluzewski

AJNR Am J Neuroradiol 2010, 31 (4) E43-E44

doi: <https://doi.org/10.3174/ajnr.A2034>

<http://www.ajnr.org/content/31/4/E43>

This information is current as of August 12, 2025.

Perforator Infarction after Placement of a Pipeline Flow-Diverting Stent for an Unruptured A1 Aneurysm

Flow-diverting stents such as the Pipeline embolization device (PED; ev3, Irvine, California) or Silk (Balt, Montmorency, France) were recently introduced in clinical practice for the treatment of fusiform and wide-neck intracranial aneurysms. These stents are designed to divert the flow in the parent artery, with reduction of inflow in the aneurysm leading to thrombosis. The devices have 30%–35% metal surface-area coverage (as opposed to approximately 10% for conventional intracranial stents) to promote flow diversion and, at the same time, to keep open branch vessels and perforating arteries that are crossed by the device. Although these 2 required properties seem contradictory, the first clinical results are promising in terms of both effectiveness and safety.¹

Recently, we treated a 68-year-old woman with an incidentally discovered large dumbbell aneurysm located on the left A1 segment (Fig 1A, -B) with a PED. Because the first PED that was placed shortened more than we expected, it did not completely cover the neck of the aneurysm, and a second PED was placed telescopically with overlap on the aneurysm neck only and with some protrusion in the middle cerebral artery (Fig 1C). Immediately after the procedure, the patient appeared apathetic and hemiparetic on the right side. MR diffusion imaging showed infarction in the left basal ganglia in the territories of the lenticulostriate arteries arising from the A1 segment

(Fig 1D, -E). In the following days, the hemiparesis gradually resolved, but cognition remained severely impaired with loss of initiative and attention, slowness and lack of spontaneity, and global memory dysfunction.

This case illustrates that perforator arteries may become occluded after placement of a PED over the orifices. The frequency of this complication is not yet known. As in our patient, occlusion of perforator arteries can have serious clinical consequences. This risk of perforator occlusion should be carefully balanced against the possible benefits of the PED, especially in patients with unruptured aneurysms, the main target group of PED. Many unruptured aneurysms can be treated with other techniques, both endovascular and surgical. As for now, the best indication for the PED seems fusiform aneurysms without apparent side branches or perforators.

Reference

1. Lylyk P, Miranda C, Ceratto R, et al. Curative endovascular reconstruction of cerebral aneurysms with the Pipeline embolization device: the Buenos Aires experience. *Neurosurgery* 2009;64:632–42, discussion 642–43; quiz N6

W.J. van Rooij

M. Sluzewski

Department of Radiology

St. Elisabeth Ziekenhuis

Tilburg, The Netherlands

DOI 10.3174/ajnr.A2034

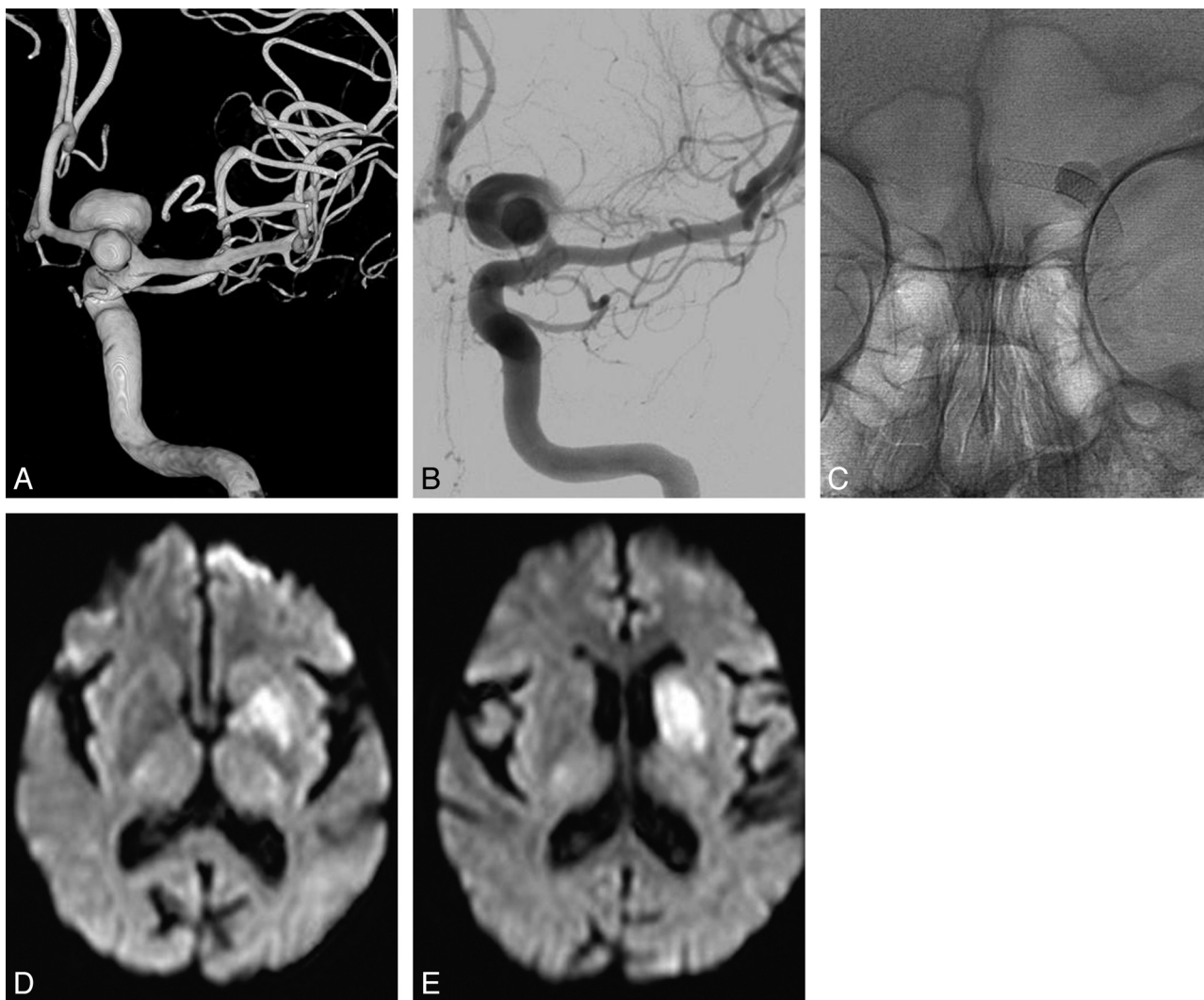

Fig 1. A 68-year-old woman with an incidentally discovered aneurysm. *A* and *B*, 3D and 2D angiograms show a dumbbell-shaped aneurysm on the left A1 segment. *C*, Position of 2 telescopically placed Pipeline stents. Note stasis of contrast material inside the aneurysm. *D* and *E*, Diffusion-weighted MR images demonstrate basal ganglia infarctions.