



## Get Clarity On Generics

Cost-Effective CT & MRI Contrast Agents



FRESENIUS  
KABI

WATCH VIDEO

# AJNR

## **False-Positive Positron-Emission Tomography-CT of a Teflon Granuloma in the Parapharyngeal Space Occurring after Treatment for a Patulous Eustachian Tube**

C.F.E. Kirsch, J.D. Suh, R.B. Lufkin and R.F. Canalis

This information is current as of August 29, 2025.

*AJNR Am J Neuroradiol* 2007, 28 (7) 1371-1372

doi: <https://doi.org/10.3174/ajnr.A0554>

<http://www.ajnr.org/content/28/7/1371>

# False-Positive Positron-Emission Tomography-CT of a Teflon Granuloma in the Parapharyngeal Space Occurring after Treatment for a Patulous Eustachian Tube

## CASE REPORT

C.F.E. Kirsch  
J.D. Suh  
R.B. Lufkin  
R.F. Canalis

**SUMMARY:** This report presents a 55-year-old woman who underwent 2 Teflon injections in 1971 for a patulous eustachian tube. The patient returned in 2006 with a bloody left otorrhea. A positron-emission tomography-CT scan demonstrated a 2-cm hypermetabolic parapharyngeal mass, initially interpreted as a skull base tumor. Repeat neck CT confirmed a 2-cm hyperattenuated left parapharyngeal granulomatous mass. This is the first reported case of a Teflon granuloma presenting as a false-positive parapharyngeal mass.

**P**ositron-emission tomography (PET) with [ $^{18}\text{F}$ ]fluorodeoxyglucose is a useful clinical tool for diagnosing and staging head and neck malignancies. Although sensitive for assessing neoplasms, increased uptake may be seen in nondiseased muscle, fat, glands, or tissues involved with infection and inflammatory granulomatous disease. This report presents a case of a 55-year-old woman who underwent 2 Teflon injections for treatment of a patulous eustachian tube (pET) in 1971 with a resultant false-positive PET-CT in 2006. In the 1970s, Teflon (polytetrafluoroethylene) was used to treat pET via a Bruning syringe for injection of Teflon into the eustachian tube orifice to create mass effect. This patient underwent 2 Teflon injections for pET treatment in 1971 for discomfort experienced while singing. The patient returned in 2006 for evaluation of left-sided bloody otorrhea. Her work-up included a PET-CT scan demonstrating a hypermetabolic parapharyngeal mass below the skull base measuring 2 cm in diameter, initially interpreted as a skull base tumor at an outside institution. Repeat CT, MR imaging, and biopsy confirmed the presence of a 2-cm hyperattenuated mass in the left parapharyngeal space with no evidence of neoplasm. Combined PET-CT is useful in correlating anatomic and physiologic findings; however, care should be taken when evaluating patients who have had Teflon injections for treatment of head and neck disorders.

### Case Report

A 55-year-old woman with history of a left pET presented to her otolaryngologist with an episode of painless left-sided otorrhea. Thirty-five years before, the patient underwent 2 Teflon injections via a Bruning syringe into the eustachian tube (ET) orifice for aural fullness experienced while singing (Fig 1). The patient experienced relief after the 2 injections and requested a third injection from her physician, who declined. Although she experienced mild relief, she subsequently required treatment with 6 pressure equalization tubes in her left ear for recurrent effusions. Physical examination revealed a small left

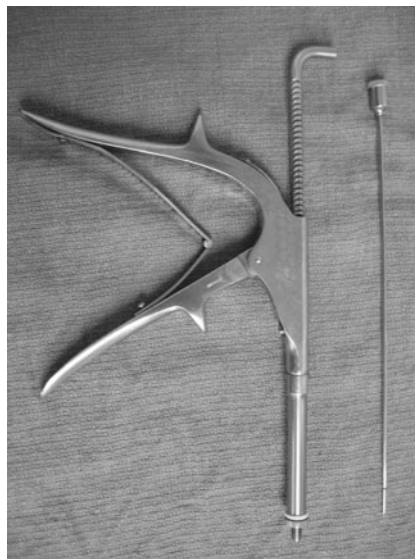

Fig 1. Bruning syringe for Teflon injection.

tympenic membrane perforation with thick brown otorrhea. Flexible nasopharyngoscopy demonstrated no masses or obstruction at the torus tubarius. The patient underwent a PET-CT scan in April 2006 demonstrating a 2-cm markedly hypermetabolic mass in the left parapharyngeal space, which was initially interpreted at an outside institution as suspicious for a “skull base tumor” (Fig 2). On CT scans, hyperattenuated material was located just inferior and medial to the left foramen ovale (Fig 3). On MR imaging, the mass was isointense to muscle on both T1- and T2-weighted imaging and demonstrated only rim enhancement (Fig 4A and B). Biopsy confirmed no tumor cells present and that the hypermetabolic mass within the left parapharyngeal space on PET-CT and MR imaging was consistent with a Teflon granuloma.

### Discussion

The pET first described by Schwartze in 1864<sup>1</sup> is a rare disorder where the ET remains abnormally patent, creating aural fullness, tinnitus, audible respiratory sounds, and autophony or the sensation of hearing one's own physiologic sounds, speech, respiration, and occasionally pulse. In some patients, the symptoms are so disruptive and disturbing that they lead to psychosis or depression.<sup>2</sup> The pET is associated with depletion of soft tissue surrounding the cartilaginous medial two

Received October 12, 2006; accepted December 1.

From the Departments of Radiology (C.F.E.K., R.B.L.) and Otolaryngology (J.D.S., R.F.C.), David Geffen School of Medicine, University of California Los Angeles, Los Angeles, Calif.

Paper previously presented at: Annual Meeting of the American Society of Head and Neck Radiology, September 27–October 1, 2006; Phoenix, Ariz.

Address correspondence to Claudia Kirsch, MD, 10833 Le Conte Ave, BL-428, CHS, Los Angeles, CA, 90095-1721; e-mail: ckirsch@mednet.ucla.edu

DOI 10.3174/ajnr.A0554



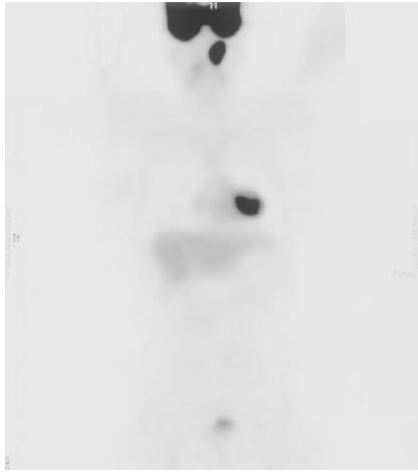

**Fig 2.** PET-CT with 2-cm hypermetabolic mass in the left skull base.



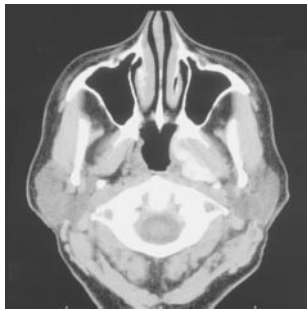

**Fig 3.** CT scan demonstrating hyperattenuated material within the left parapharyngeal fat.



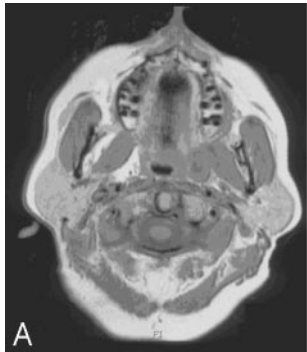

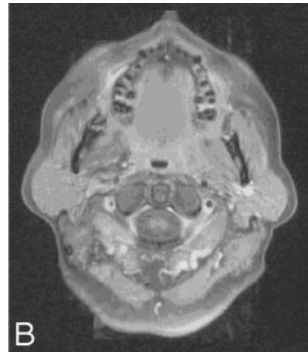

**Fig 4.** T1 pregadolinium (A) and postgadolinium (B) with fat saturation demonstrating a mass isointense to muscle in the left parapharyngeal fat with peripheral rim enhancement.

thirds of the ET.<sup>2</sup> On otoscopic examination, the tympanic membrane moves freely in and out with respiration, enhanced by obstructing a nostril. Patients often have a hyponasal voice from subconsciously trying to close the ET by closing their

velum.<sup>2</sup> Recent literature notes that the pET is caused by an incompetent tubal valve from a longitudinal scaphoid defect in the anterior lateral cartilaginous lumen, which does not allow the valve to close completely. This defect can be observed endoscopically and confirmed with CT imaging.<sup>1</sup> Although many medical and surgical treatments are described in the literature, no definitive treatment is noted.<sup>1,2</sup> In this patient, Teflon was injected into the ET via a Bruning syringe to create mass effect and obstruct the ET.

### Teflon

Polytetrafluoroethylene was discovered in 1938 as an inert polymer.<sup>3</sup> It was used in the 1960s for vocal cord dysphonia.<sup>4</sup> Reports from that time noted foreign body granuloma formation at the sites of injection and of local and distant migration.<sup>5,6</sup> Teflon causes a marked inflammatory reaction with formation of giant cells and active phagocytosis. After 2 months, the acute inflammatory reaction may subside, whereas giant cells may persist, actively phagocytosing the Teflon particles. An encapsulating granuloma may start to form at 3–6 months.<sup>7</sup> This foreign-body reaction with granulomatous formation and fibrosis may lead to a markedly false-positive PET-CT scan secondary to the propensity of FDG accumulation in both lymphocytes and macrophages.<sup>7,8</sup> Although Teflon granulomas in the true cords and nasopharynx occurring secondary to treatment of vocal cord and velopharyngeal insufficiency are reported, this is the first case to our knowledge of a Teflon granuloma in the parapharyngeal space occurring after treatment for a pET. Because PET-CT is now increasingly used in the evaluation of head and neck malignancies, awareness of clinical history of Teflon injections is necessary to avoid a potential false-positive misinterpretation.

### References

1. Grimmer JF, Poe DS. Update on eustachian tube dysfunction and the patulous Eustachian tube. *Curr Opin Otolaryngol Head Neck Surg* 2005;13:277–82
2. Doherty JK, Slattery WH III. Autologous fat grafting for the refractory patulous eustachian tube. *Otolaryngol Head Neck Surg* 2003;128:88–91
3. Ward PH. Uses of injectable Teflon in otolaryngology. *Ach Otolaryngol* 1968;87:637–43
4. Ward PH, Hanson DG, Abemayor E. Transcutaneous Teflon injection of the paralyzed vocal cord: a new technique. *Laryngoscope* 1985;95:644–49
5. Rubin HJ. Misadventures with injectable polytet (Teflon). *Arch Otolaryngol* 1975;101:114–16
6. Malizia AA Jr, Reiman HM, Myers RP, et al. Migration and granulomatous reaction after periurethral injection of polytet (Teflon). *JAMA* 1984;251:3277–81
7. Yeretsian RA, Blodgett TM, Branstetter BF 4th, et al. Teflon-induced granuloma: a false-positive finding with PET resolved with combined PET and CT. *AJNR Am J Neuroradiol* 2003;24:1164–66
8. Harrigal C, Branstetter BF 4th, Snyderman CH, et al. Teflon granuloma in the nasopharynx: a potentially false-positive PET/CT finding. *AJNR Am J Neuroradiol* 2005;26:417–20