



Get Clarity On Generics

Cost-Effective CT & MRI Contrast Agents

**FRESENIUS
KABI**

[WATCH VIDEO](#)

AJNR

This information is current as of August 12, 2025.

Endovascular Treatment of Intracerebral Arteriovenous Malformations: Procedural Safety, Complications, and Results Evaluated by MR Imaging, Including Diffusion and Perfusion Imaging

M. Cronqvist, R. Wirestam, B. Ramgren, L. Brandt, B. Romner, O. Nilsson, H. Säveland, S. Holtås and E.-M. Larsson

AJNR Am J Neuroradiol 2006, 27 (1) 162-176
<http://www.ajnr.org/content/27/1/162>

ORIGINAL RESEARCH

M. Cronqvist
R. Wirestam
B. Ramgren
L. Brandt
B. Romner
O. Nilsson
H. Säveland
S. Holtås
E.-M. Larsson

Endovascular Treatment of Intracerebral Arteriovenous Malformations: Procedural Safety, Complications, and Results Evaluated by MR Imaging, Including Diffusion and Perfusion Imaging

BACKGROUND AND PURPOSE: Endovascular embolization is an increasingly common method to treat intracerebral arteriovenous malformations (AVM). To date, however, published data are rather scarce, especially with regard to true procedure-related complications and their causes. The purpose of our study was to evaluate treatment safety and correlate anatomic results with clinical outcome by using MR imaging, including diffusion-weighted (DWI) and perfusion imaging (PI).

METHODS: We performed 50 endovascular procedures in 21 patients. Most AVMs were supratentorial, Spetzler-Martin grades II–IV. MR imaging was scheduled within 1 week before and 3 days after each treatment. MR imaging findings were correlated to digital subtraction angiography, procedure reports, and the clinical course. Outcome was graded according to the modified Rankin scale (mRS) 3–6 months after treatment.

RESULTS: In this study, 104 MR imaging examinations were performed; mean interval between the endovascular procedure and posttreatment MR imaging was 28 hours. Nine adverse events occurred in 7 patients during 8 procedures (16%), one causing a permanent deficit. New lesions were noted on MR imaging after 22/50 procedures. Ischemic lesions in 22% of the procedures, frequently located perinidally. Most lesions were small, frequently asymptomatic, and reversible (18/23). Four hematomas were found. Subacute hemorrhages developed from a vasogenic edema on 2 occasions. New lesions, including hematomas, developed between treatments in 4 patients, mainly because of progressive occlusion of the nidus or draining veins. PI overestimated the AVM nidus on most occasions, and transient worsening of the PI pattern was noted in 2 patients. Treatment-related mortality and morbidity were 0% and 14.2%, respectively (mRS 1–2).

CONCLUSIONS: Endovascular procedures are rather safe but are associated with more ischemic events and followed by less hemodynamic disturbances than previously understood. Adverse procedural events and new MR imaging lesions were generally asymptomatic and most often transient, if symptomatic. Most lesions would not have been verified without MR imaging. DWI and PI were most useful to detect and understand the cause of various complications. The most clinically important complications were caused by late venous occlusions.

Intracerebral arteriovenous malformations (AVMs) constitute an uncommon disease with a prevalence of 0.06%–0.11% and an incidence of 0.01%–0.0013%.^{1–3} Intracranial hemorrhage and epilepsy, the most important manifestations of AVM, are seen in 52%–71% and 23%–40% of cases, respectively.^{4–6} Other symptoms, such as headache and transient ischemic attacks, have been reported.⁶ The overall annual mortality and severe morbidity associated with AVM have been estimated to 1% and 1.5%, respectively, and increase with recurrent hemorrhage.^{4,5} There is still considerable controversy regarding AVMs, and a number of important issues—such as the annual risk of hemorrhage and/or rebleeding, ways of identifying AVMs at high risk of bleeding, consequences of recurrent hemorrhage, and the optimal therapeutic

strategy—remain unresolved.^{7–11} However, because intracranial hemorrhage is the most common, as well as the most critical, complication of AVM, the general consensus is that treatment of AVM should aim at total occlusion or, if possible, complete removal to eliminate the risk of future or recurrent bleeding.

Today, AVMs can be treated by microsurgery,^{12–14} radiation therapy,^{15,16} endovascular embolizations by using liquid embolic agents,^{17–19} or by a combination of these methods.^{20,21} With additional experience, improved techniques, and the incorporation of various grading systems in patient selection, such as the surgically applicable Spetzler-Martin grades I–V,²² the overall cure rate and clinical outcomes have improved for each treatment technique.^{13,16,23} Nevertheless, procedure-related complications and deaths are still being reported with these methods.^{11,12,15,18,24} Although permanent complications are normally reported in the literature, reports of transient symptoms associated with any of the techniques are rarely published.

Of all the factors triggering the initial AVM manifestation or procedure-related complications, transient or permanent, some have been identified but are still incompletely understood. Patient age, anatomic AVM features (size, location, ves-

Received March 17, 2005; accepted after revision June 3.

From the Department of Neuroradiology, Center for Medical Imaging and Physiology (M.C., B.R., L.B., S.H., E.M.L.), and the Departments of Radiation Physics (R.W.) and Neurosurgery (L.B., B.R., O.N., H.S.), Lund University Hospital, Lund, Sweden.

This work was supported by grant from the Faculty of Medicine Lund University and the County Council of Medical Research in South Sweden.

Address correspondence to Mats Cronqvist, MD, Department of Neuroradiology, Centre for Medical Imaging and Physiology, Lund University Hospital, SE-221 85 Lund, Sweden.

Table 1: AVM description

Patient/AVM Clinical Presentation	Location (Lobes)	Extension (Parenchymal)	Size (ml)	Venous Drainage	High Flow, Fistula	Spetzler-Martin Grade
Bleeding 10	Frontal 3	Cortical 5	<6 6	Cortical (c) 14	9	I 4
	Temporal 4	WM 5	6–10 2	Single 4		II 5
ICH 6	Parietal 4	Mixed (C+WM) 9	>10–20 8	Multiple 10		III 6
IVH 1	Occipital 2	Intraventr. 1	>20 5	Deep (D) 2		IV 6
EDH 1	Mixed* 5	Dural 1		Mixed (C+D) 5		V 0
SAH 2	Cerebellar 2					
Epilepsy 6	Dural 1			(venous ectasia 9/21 (±f.stenosis))		
Incidental finding 5						
21	21	21/21	21	21	9/21	21

Note:—Mixed* indicates extending into more than one lobe; WM, white matter; Mixed (c+wm), located cortical and in the white matter (deep location); Intraventr, intraventricular location; Mixed (c+d), mixed cortical and deep venous drainage; F.stenosis, functional stenosis; Spetzler-Martin grades I–V (according to size, location, and venous drainage).

sel characteristics, and associated aneurysms, etc), hemodynamic disturbances, including shear stress to the vascular wall, “steal phenomenon,” and venous outlet impairment, or mass-effect, have been explored.^{25–28}

Recent publications emphasize the usefulness of MR imaging for improved understanding and evaluation of the safety of endovascular, neurosurgical procedures, and radiation therapy.^{29–31} Postprocedural MR imaging, including diffusion-weighted imaging (DWI) and, sometimes, perfusion imaging (PI), have revealed ischemic events in 10%–69% of patients who underwent endovascular therapy for intracerebral aneurysms, though most of the events were clinically silent.^{32–35} The aim of our study was to evaluate our procedural performances with MR imaging, including DWI and PI, before and after each treatment, and to correlate the MR findings with anatomic features, procedural events, and clinical outcomes.

Materials and Methods

The protocol was approved by the local ethics committee, and informed consent was obtained from all patients and/or their legal representatives before study enrollment.

Patient Population and Clinical Presentation

Between November 1999 and January 2003, 21 patients with intracerebral AVMs (15 men and 6 women) underwent one or more endovascular procedures, accompanied by MR imaging examinations, at our institution. The mean age was 40.7 years (range, 27–56 years). Six patients presented with intracerebral hemorrhage (ICH). One patient had an intraventricular hemorrhage (IVH), and one had an epidural hematoma (EDH). The AVM was an incidental finding in 2 patients, each with a history of subarachnoid hemorrhage (SAH) due to a ruptured saccular aneurysm. Six patients suffered from recurrent epilepsy. In the remaining 5 patients, the AVM was found incidentally on MR or CT examinations performed for a contralateral ischemic stroke in one patient and for various unrelated reasons in the others. Clinical manifestations are summarized in Table 1.

All treatments were initiated as a result of multidisciplinary consensus. Patients were enrolled prospectively, and the selection to treat by endovascular means was based on the anatomic features of the AVM, its clinical presentation and accessibility, and the estimated risks of either endovascular or surgical intervention and radiation therapy. All patients were treated within 1–6 months after the diagnosis of an AVM; however, 5 patients had undergone one or more endovascular AVM procedures before study enrolment. Three of

these 5 patients presented with ICH and had previously been treated with acute targeted embolizations of one or more ruptured pseudo-aneurysms for the purpose of occluding these potentially fragile structures, thereby reducing the presumed risk of early rebleeding. Because all 5 AVMs were large and the size of the residual AVM suggested that at least one or 2 additional embolizations would be required to achieve the desired result, we decided to include these patients in the study.

At the time of study enrollment, 6 patients had minor neurologic deficits representing sequelae from previous ICH in 4 patients, a minor bleed after embolization in one, and ischemic stroke in one patient. The deficits were manifested as hemianopsia in 2 patients, minor hemiparesis in one patient, dysphasia in 2, and dysphasia with dyspraxia in one patient. The remaining 15 patients had no neurologic deficits. Saccular aneurysms around the circle of Willis were found in 4 patients, all of whom are included in a similar aneurysm study at the time of this report.³⁶

AVM Locations, Characteristics, and Spetzler-Martin Grading

Nineteen AVMs were located supratentorially and 2 infratentorially. Fourteen of the AVMs were located within a single lobe, one had an intraventricular and subependymal location, one was dural, and 5 had a mixed lobar distribution. Nine of the AVMs were considered to be of high-flow type (ie, associated with one or more intranidal AV-fistulas). AVM characteristics are described in Table 1.

The sizes of the AVMs were determined (excluding the feeding arteries and draining veins) by correlating the measurements from the corresponding digital subtraction angiography (DSA) and the MR imaging. For calculation of AVM volume, the formula of Pasqualin et al ($V = d_1 \times d_2 \times d_3$, where V is the volume in milliliters and d_{1-3} are the 3 sides in centimeters) was used.³⁷ From these measurements, the AVMs were divided into 4 subgroups: <6 mL (6), 6–10 mL (2), >11–20 mL (8), and >20 mL (5 patients).

Fourteen AVMs had cortical venous drainage (a single drainage in 4 cases and multiple draining veins in 10). One patient had a pure drainage toward the deep venous system, and 4 AVMs had a combination of cortical and deep venous drainage. Of the 2 cerebellar AVMs, both drained to the cerebellar veins; however, one of them also drained directly into the dural sigmoid sinus. Nine patients had one or more venous ectasia. The AVMs were further graded according to the surgically applicable Spetzler-Martin grade: grade I, 4; grade II, 5; grade III, 6; and grade IV, 6.

Endovascular Procedures and Routines

A Philips Integris 5000 biplanar unit (Philips Medical Systems, Best, the Netherlands) was used for all DSA and interventions. A nonionic, low-osmolar contrast agent (240 mg/mL Omnipaque, Amersham Health [GE Health Care, Oslo, Norway]) was used in all procedures. Endovascular therapy was performed under general anesthesia with a mean arterial blood pressure ranging from 90 to 120 mm Hg. The flush solution for syringes was heparinized, and the guiding catheter was connected to a continuous flush of nonheparinized NaCl solution. With a few exceptions (see below), further heparinization was not used. All patients were administered steroids (8 mg of betametasone), intravenously during the treatment and orally for 2 days after the embolizations (8 mg $\times$ 3/day). All patients were kept in the neurointensive care unit for 16–24 hours after the procedure and remained hospitalized for another 3–6 days before discharge.

A 5F catheter (Headhunter) was used for diagnostic angiographies and a 6F Envoy guiding catheter (both from Cordis Neurovascular, Johnson and Johnson, Miami Lakes, Fla) was used in all procedures. The microcatheters used were the Flowrider/Ultraflow (MicroTherapeutics [MTI], Irvine, Calif) 1.5–1.8 or the more flow-directed Magic 1.2 or 1.5 (Balt Extrusion, Montmorency, France). The Terumo (Terumo Corp, Tokyo, Japan) and the Silverspeed (MTI) were the most frequently used microwires. *n*-butyl 2-cyanoacrylate (*n*-BCA; Histoacryl, Braun Melsung, Germany) was used as an embolic agent in all but 5 procedures in which superselective injections of the liquid polymer Onyx (EV3; MTI) were made. Where the obliteration of the nidus was instantly complete or almost complete, a control angiography was performed within 3 months. Patients with incomplete AVM occlusion were referred to a center for radiation therapy.

MR Examinations

All MR imaging examinations, including DWI and PI sequences, were scheduled to be carried out within a short interval (ie, 1 week before and 3 days after) of the endovascular procedures. Repeat MR imaging was advocated for patients who deteriorated during hospitalization or between 2 endovascular procedures (one patient, see below).

MR Protocols

A Magnetom Vision 1.5T MR unit (Siemens Medical Systems, Erlangen, Germany) with maximum gradient amplitude of 25 mT/m was used in all MR examinations. Sagittal and transverse T1-weighted spin-echo (SE) sequences and transverse proton density and T2-weighted (PD/T2-weighted) turbo SE sequences with 5-mm section thickness covered the entire brain. In addition, a coronal, spoiled T2-weighted gradient echo (GE) sequence (fast low-angle shot [FLASH]) with high sensitivity to susceptibility effects was obtained. Transverse DWI was performed by using a SE echo-planar imaging (EPI) technique with diffusion-encoding gradients applied in 3 directions (section, read, and phase) with 3 *b* values (0, 500, and 1000 s/mm²). Imaging parameters were TE, 100 milliseconds; field of view (FOV) 230 $\times$ 230 mm²; matrix, 96 $\times$ 200; section thickness, 5 mm; gap, 1.5 mm; 20 sections; total acquisition time, 56 seconds. Mean apparent diffusion coefficient (ADC) maps, based on the 3 individual gradient directions, were calculated.

Perfusion MR imaging was performed by using dynamic susceptibility intravenously MR imaging based on rapid gradient-echo EPI following intravenous injection of gadodiamide (Omniscan, Amersham Health). The contrast agent bolus, in a dose of 0.3 mmol/kg body weight, was administered by using an MR-compatible power injector

at 3 mL/s. The parameters were TE, 54 milliseconds; FOV, 250 $\times$ 250 mm²; matrix, 128 $\times$ 128; transverse section thickness, 8 mm; and section gap, 0.8 mm. In the dynamic study, 9–10 sections with a total of 60 images per section were recorded with a temporal resolution of 1.65 seconds. Maps of relative regional cerebral blood volume (rCBV), relative regional cerebral blood flow (rCBF), and mean transit time (MTT) were calculated by using a method including deconvolution based on singular value decomposition (SVD).³⁸ The arterial input function was determined from an artery in the Sylvian fissure contralateral to the AVM. Relative rCBF and rCBV maps were color coded after normalization to the relative rCBF and rCBV values of the cerebellum.

Complication Analyses, MR Imaging Evaluations, and Clinical Follow-Up

Patient files, angiographies, treatment reports, and MR examinations were reviewed. Pre- and posttreatment angiographies were evaluated by 2 interventional neuroradiologists (M.C. and B.Ra.). All adverse events, defined as any technical difficulties and complications noted during the procedure, were recorded. The MR examinations were scrutinized by 2 experienced neuroradiologists (M.C. and E.-M.L.). All pre- and immediate posttreatment MR imaging examinations were compared with respect to occurrence and extent of new lesions. The immediate posttreatment MR imaging was further compared with the subsequent pre-embolization MR imaging for patients who had multiple endovascular procedures. All lesions were noted and characterized. Special attention was paid to DWI and the extent of PI disturbances, if present, before and after treatment. Perfusion alterations were evaluated on PI by visual assessment of the baseline examination, the gray-scale images, and the color-coded maps. Asymmetry and changes of signal intensity before and after treatment were compared. New MR abnormalities were correlated with the procedural technique applied, the adverse procedural events, and the clinical course. Any clinical event during or within 1 month after treatment—minor or major, transient or permanent—that might be even remotely associated with the procedure was considered to be procedure related. All clinical evaluations during hospitalization and at follow-up visits at 6–12 months after complete cure or before radiation therapy were conducted in regular consultations with neurosurgeons at the hospital. Functional outcome was measured and graded according to the modified Rankin scale (mRS 0–6): 0, no symptoms; 1, minor symptoms; 2, some restrictions in lifestyle; 3, significant restriction; 4, partially dependent; 5, fully dependent; and 6, death.³⁹

Results

Endovascular Treatment

Fifty endovascular procedures were performed with a total of 116 superselective microcatheterizations, followed by 108 embolizations. Ten patients underwent single endovascular procedures. In the remaining patients, ≥ 2 procedures (range, 2–8) were performed during the study period. The mean interval between multiple endovascular procedures was 2.7 months (range, 1–6 months). A complete and stable occlusion of the AVM by endovascular means alone was achieved in 8 patients (38%), most of whom had small AVMs. The remaining 13 patients (62%) had residual AVMs and were referred for complementary radiation therapy. The total number of

Table 2: AVM treatment; number of endovascular procedures and occlusion rate/patient

	Size (ml)				No. of Procedures	Occlusion Rate and Patients
	<6	6–10	11–20	>20		
Endovascular proc./AVM						
1	6	1	3		10	
2		1	3	1	10	
4			2	2	16	
6				1	6	
8				1	8	
No. of patients	6	2	8	5	21/50	
Occlusion rate %/AVM						
100	6	1	1			8
85–99		1	4	2		7
70–84			2	3		5
55–69			1			1
<55						
No. of patients	6	2	8	5		21/21

Note:—Proc. indicates procedure; AVM, arteriovenous malformation.

endovascular procedures and the overall estimated occlusion rates, relative to AVM size, are summarized in Table 2.

Adverse Technical Events Noted during the Endovascular Procedure

No adverse periprocedural events were noted in 14 patients (67%) or during 42/50 (84%) procedures. Nine adverse technical events occurred in 7 patients during 8 procedures (ie, 16% [8/50]) (Table 3). Four of the events were extravasations, and 3 were partial artery occlusions (one intentional reflux of glue along the catheter and 2 adverse migrations of glue, one distally through arterial-arterial anastomosis and one sudden reflux). One transient thromboembolus into the MCA (apart from the vascular territory of the AVM) was observed, as well as one glued microcatheter (combined with the intentional reflux of glue mentioned above). Two extravasations took place in different procedures in one patient. Two events were observed in one patient during the same procedure. The remaining 5 events occurred in 5 different patients. One extravasation was caused by direct catheter perforation, whereas the others occurred during superselective injection of contrast agent. The tip of the catheter was found to be stuck and wedged in a small, barely visible arterial branch.

Complication Management during the Procedures

All 4 extravasations occurred in close relation to the nidus and were detected immediately. The site of the perforation was promptly sealed by superselective injection of *n*-BCA through the microcatheter.⁴⁰ Three of the four patients with arterial flow reduction (clot and adverse migration of glue) received an intravenous bolus of heparin. In the one patient with a glued microcatheter, the distal shaft of the catheter was stretched, cut, and left floating in the femoral artery at the puncture site. Although this patient received a heparin bolus at the start, no additional anticoagulant was given during and after the procedure.

MR Examinations

Altogether 104 MR examinations were performed (41 pre-treatment, 50 posttreatment, 3 intermediate posttreatment, and 10 follow-up examinations). On 9 occasions, pre-embolization MR imaging could not be performed for logistic rea-

sons or because of technical problems within the MR unit. For similar reasons, the MR examinations were carried out 6–9 days before embolization on 3 occasions. The mean interval between the start of the endovascular procedure and the remaining 38 pre- and 50 posttreatment MR examinations was 21 hours (range, 1.5–72 hours) and 28 hours (range, 18–70 hours), respectively. The MR findings are summarized in Fig 1 and Table 3. The embolic agents (*n*-BCA and Onyx) caused virtually no artifacts on MR imaging and had signal intensities similar to that of fat on T1-weighted SE and T2-weighted turbo SE sequences.

Initial MR Imaging: Before the First Endovascular Procedure

Twenty MR imaging examinations were performed in 21 patients. Of the 7 patients presenting with ICH, 6 had a residual parenchymatous lesion containing blood-degradation products. An organized clot within large, occluded venous ectasia was found adjacent to the AVM in 2 patients. In one patient, vasogenic edema surrounded an enlarged draining vein. A cerebral infarction was found in the patient who presented with a recent stroke from an occlusive angiopathy disorder.

Baseline DWI did not reveal recent ischemia in any of the patients. Three AVMs were too small to be visualized on PI. Seventeen perfusion MR imagings (85%) were abnormal with increased rCBF and rCBV at the site of the AVM as well as along the pathway of the draining veins (Fig 2). The extent of rCBF and rCBV increase within each patient was almost always approximately similar. No major differences were noted between rCBF and rCBV patterns in other areas of the ipsilateral parenchyma versus the contralateral hemisphere, with 2 exceptions. Thus, MTT did not reveal any obvious hemodynamic disturbances in 18/20 MR imagings (90%). Perfusion changes with increased MTT before treatment were seen in 2 patients, engaging large areas of the ipsilateral brain circulation in one patient, and both hemispheres in the other who had a history of ischemic stroke.

MR Imaging: Immediate Postendovascular or Final Examinations

In 6 patients (29%), no new abnormalities were detected throughout the study. After 22 procedures (44%), 43 new ab-

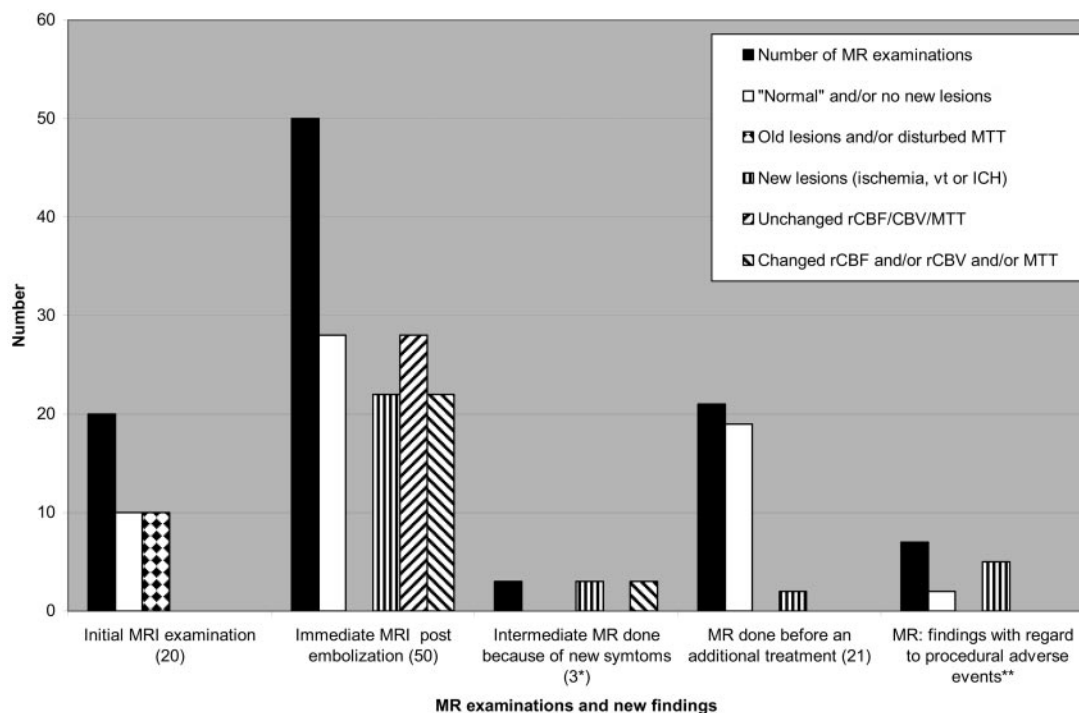

Fig 1. MR imaging examinations during the study. MTT indicates mean transit time; rCBF/rCBV, regional cerebral blood flow/volume; Vt, venous thrombosis; ICH, intracerebral hemorrhage. *All 3 examinations in one patient. **Included in the 22 postprocedural MRI with new MR lesions. The 10 follow-up examinations are not included in this figure.

Table 3: Procedural adverse events (technical events)

Type of Event	Patients	No. of Events	Comment
Extravasation	3	4*	During contrast injection (3) During catheterization (1)
Adverse migration of glue (including reflux)	3 (1**)	3	During embolizations
Emboli	1	1	Transient
Glued catheter	1**	1	Intentionally left behind
Total	7	9	

Note:—4* indicates 2/4 extravasations took place in the same patient but in 2 separate procedures; 1**, one patient had both glue migration and a glued catheter.

normalities were found on MR imaging, including DWI, represented by a combination of different types of lesions in 8/22 procedures. An intracerebral hematoma was seen in 4 patients, 2 with known extravasations and 2 without any recognized procedural event. Although no evident hemorrhage was detected on immediate MR imaging, minor vasogenic edema was observed around the sites of embolization of the AVM in 4 patients; however, CT, performed 3 days after the endovascular procedure, detected a minor hemorrhage at the site of the vasogenic edema in 2 of these patients (Fig 3). All hematomas resulted in small irreversible parenchymal lesions. Procedural adverse events caused 6 new MR findings on 5 occasions (4 patients). The pre-existing vasogenic edema shown in one patient, and a similar edema that evolved between treatments in another patient, disappeared or decreased after partial nidus occlusion.

DWI

Thirty-five hyperintense spots with corresponding decrease of ADC were found on DWI after 18 procedures. All but

one were ipsilateral to the AVM. Fifteen spots (43%) were small (< 4 mm), 11 (31%) measured 4–10 mm, 5 (14%) were 11–20 mm, and another 4 (12%) were >20 mm. Twenty-three spots (66%) were regarded as true ischemic lesions, 8 (22%) represented stagnation of blood/clots within veins, and 4 (12%) were of uncertain origin (ischemic lesion or intravenous clot). Type, number, location, and distribution of new DWI abnormalities are described in detail in Table 3. A hemorrhagic transformation was noted in one of the ischemic lesions.

Six of 23 ischemic lesions (26%) were considered to be associated with diagnostic angiographies performed immediately before and after the embolization procedure. Some DWI lesions were larger than PI defects, whereas most lesions were either too small or located too closely to the AVM to be recognized by PI. Three large lesions had a corresponding decrease of rCBF/rCBV on PI without DWI/PI mismatch. Only 5 ischemic lesions left permanent infarcts.

PI

A correlation between pre- and post-PI could be made after 40 procedures. A perfusion defect within the embolized portion of the nidus was seen in most patients.

Decreases in rCBF and rCBV within and around the AVM were found after 19/40 procedures. In 3 cases, major reduction of both was demonstrated immediately. rCBF and rCBV remained unchanged after 19/40 procedures. No prolongation of MTT was observed immediately after treatment in any patient. Immediate alterations in rCBF and/or rCBV with secondary ipsilateral decrease of MTT were noted in one patient and bilaterally in one patient; in both patients PI had demonstrated prolonged MTT before embolization. The final MR

Fig 2. Parieto-occipital AVM before and after treatment.

A and B, Left internal carotid artery (ICA) angiograms in frontal and lateral projections demonstrating a parieto-occipital high-flow AVM with multiple feeders and cortical veins draining to the superior sagittal sinus (pre-embolization).

C and D, Axial rCBFs illustrating the increased perfusion in the AVM nidus (arrow) as well as in the wide-spread distribution of the cortical draining veins before treatment.

E and F, Almost corresponding rCBFs made after 2 uneventful sessions of embolization. The images show a decrease in AVM nidus size and rCBF in the area of the previously enlarged and draining veins. The patient was then sent for subsequent radiation therapy.



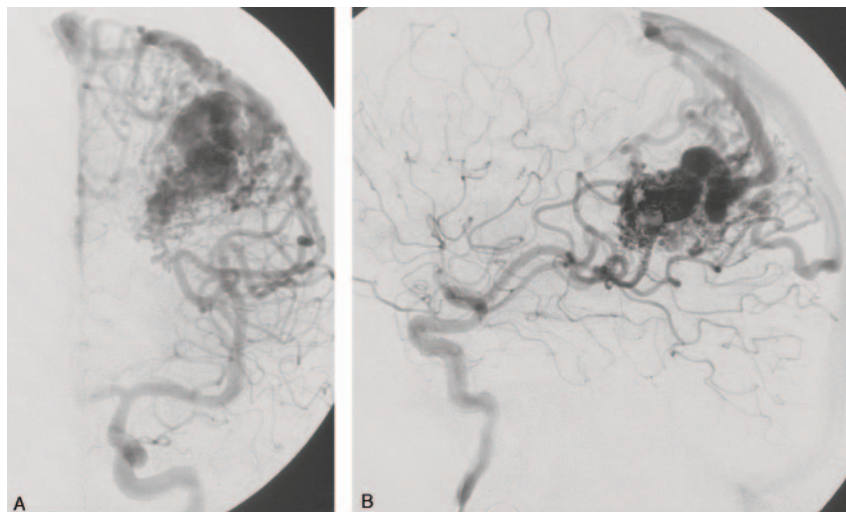

imaging revealed decreased AVM size and perfusion disturbances in all treated AVMs (Fig 2).

New MR Imaging Patterns, including DWI and PI, Evolving between Procedures

New MR imaging abnormalities were noted between treatments in 3 patients. Pure progressive venous outlet thrombosis associated with an “asymptomatic” ICH (subacute hematoma in resolution) was found in one patient and a severely disturbed perfusion pattern with increased MTT in a second (Fig 4). The latter occurred contralaterally to the embolized AVM. Following a week of conservative medication therapy and regular MR imaging monitoring, PI ultimately returned to normal (see discussion below). A more extensive thrombosis involving the feeding artery, the nidus, and, in particular, the draining vein, was seen in the third patient and resulted in vasogenic edema in the white matter with a matching PI defect (Fig 5).

Clinical Symptoms and Course

Symptoms arising immediately after the procedure or during hospitalization were seen in 7/50 procedures. Sixteen patients (76%) awakened from anesthesia clinically unchanged or asymptomatic (ie, the embolizations were clinically “silent”). Five patients (14%) suffered from new symptoms immediately after treatment, one of them after each of 2 procedures. Two patients, initially asymptomatic, developed symptoms during the postoperative hospital stay. Three patients (one with ICH; see below) developed symptoms in the interval between treatments, and, in one case, symptoms occurred shortly after discharge. Symptoms and clinical course are summarized in Table 4. Of the 9 procedural adverse events, 5 were asymptomatic and 4 were symptomatic, though transient on 3 occasions.



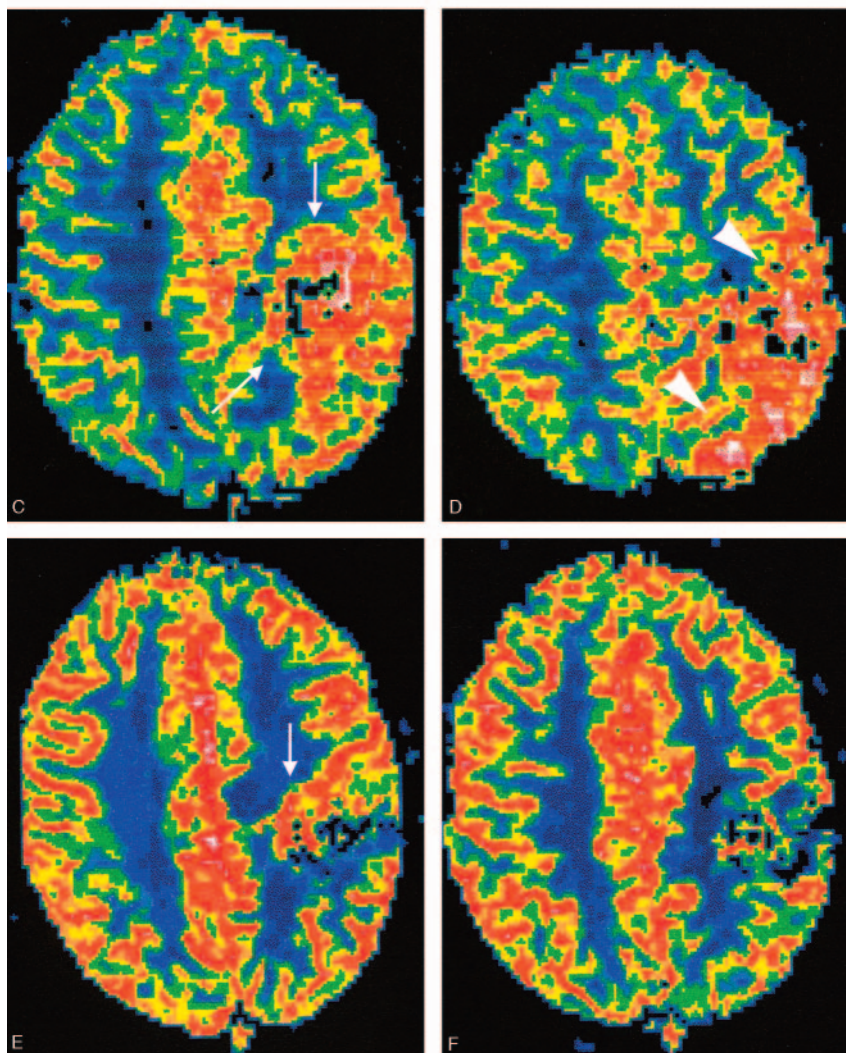

Most symptoms were transient, and only 3 patients were left with minor, permanent deficits. Of all ischemic lesions, only one (ischemia combined with hemorrhagic transformation (in the patient with the glued catheter) caused permanent deficits, manifested as moderate aggravation of pre-existing hemianopsia. One patient with ICH, evolving from a vasogenic edema, developed left-sided hyperesthesia (allodynia). One patient had recurrent ICH 2.5 months after the second

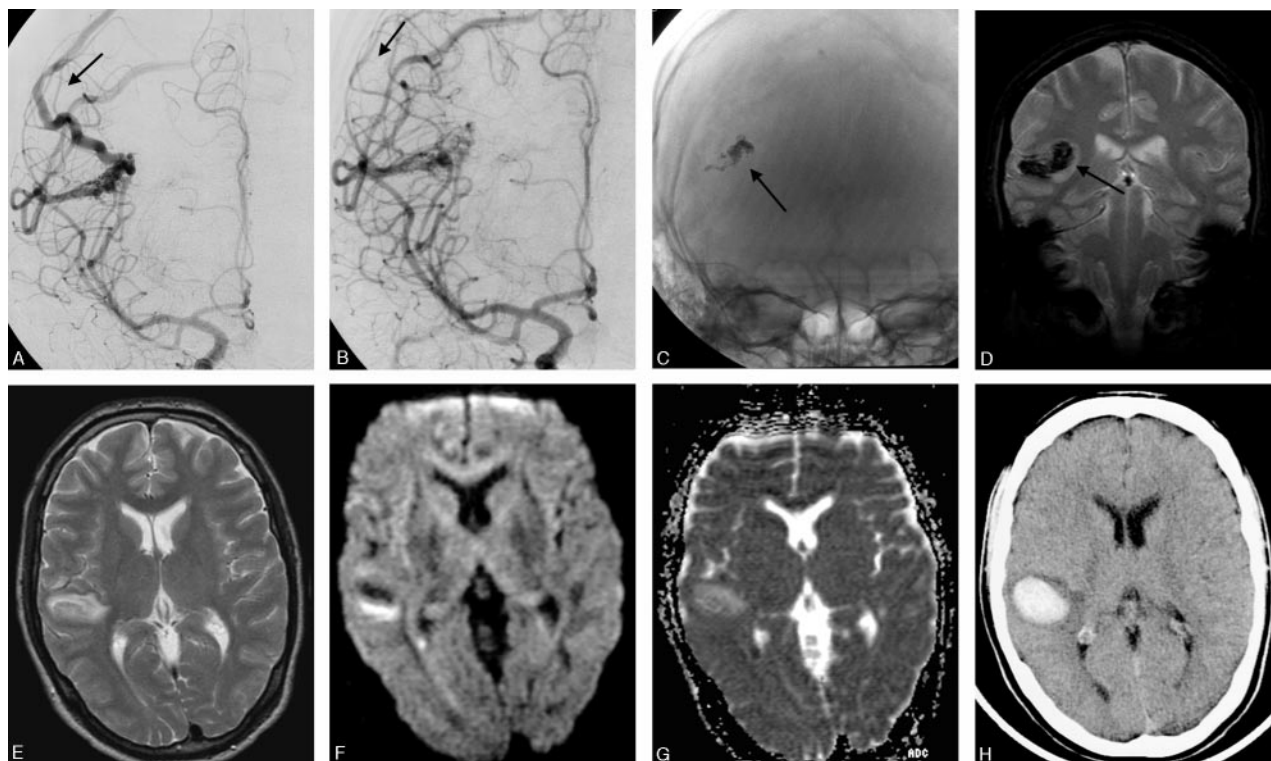

Fig 3. Patient with a small temporal AVM.

A and B, Frontal projections of internal carotid angiogram done before and after an uneventful embolization. One of 2 draining veins is patent after the treatment.

C and D, Illustrate the cast of glue on unsubtracted DSA and on coronal MR (2D FLASH, performed 26 hours after treatment). The susceptibility artifacts caused by the glue are well illustrated but an associated hematoma could not be definitely defined.

E–G, Axial MR (T2-weighted, DWI *b* 1000, and ADC maps) performed after treatment show a vasogenic edema in the surroundings of the AVM nidus (arrowhead).

H, Axial CT, performed 2 days later in conjunction with sudden onset of minor symptoms, shows a small hematoma in the area of previous edema. The AVM showed a complete and spontaneous occlusion at follow-up.

embolization (2 weeks before a scheduled retreatment). No MR imaging was done at the time. The AVM was completely occluded by embolization alone and the patient has shown remarkable recovery. Modified Rankin scale scores related to the embolizations alone, before radiation therapy, and/or within 12 months after treatment were graded as 0 in 18 patients, 1 in one patient, and 2 in 2 patients. Symptoms, clinical course, and final outcome are described in Table 5.

Discussion

The remarkable development seen within the field of interventional neuroradiology during the past 2 decades has generated increased interest and activity worldwide. New techniques and devices have improved the possibilities for successful embolizations of intracranial AVM, alone or in combination with other therapeutic techniques.^{11,13,16,23} In view of the number of AVM patients treated by embolizations during the past decades, however, the overall published data on this topic are surprisingly scarce. Data from major, well-conducted studies describe ranges for procedure-related mortality and morbidity of 1%–6.0% and 4.5%–33% of cases, respectively;^{17,24,41} however, Wikholm et al provide a compelling demonstration of improved results with increased experience.²³ The authors compared the outcomes of 2 patient groups, one treated between 1987 and 1988, the other between 1992 and 1993. The overall complication rate was reduced from 52% to 23% and outcomes rated as excellent or good

increased from 56% to 89% in the more recent group. It appears reasonable to assume that these trends have continued.

The final outcome, described in the literature, has typically been based on clinical assessments made >3–4 weeks after the final endovascular treatment, and transient symptoms have received little attention. In a previous publication including the report of one patient with an AVM, we proposed that DWI and PI may be useful for the evaluation of treatment results and complications.²⁹ A recent report by Guo et al³¹ described the use of perfusion-MR imaging on patients before and after radiation therapy. Thus far, we have failed to locate any published reports on AVM patients monitored by regular CT or MR imaging in conjunction with embolization. The current study was designed to evaluate and scrutinize the safety of endovascular treatment by consistently using MR imaging with special attention to DWI and PI and correlate its diagnostic capacity with clinical manifestations (transient or permanent) and procedural events.

We reviewed 104 MR examinations, including DWI and PI sequences, performed in close connection to the endovascular procedures. The records of 21 patients were reviewed. Complete occlusion was achieved in 8 patients and the remaining patients underwent radiation therapy. New symptoms occurred in 11 patients at the end of 7 procedures or between procedures. Only 3 patients developed permanent deficits, which suggests that the frequency of reversible symptoms may have been relatively high. Of these 3 patients, one developed a late recurrent hemorrhage

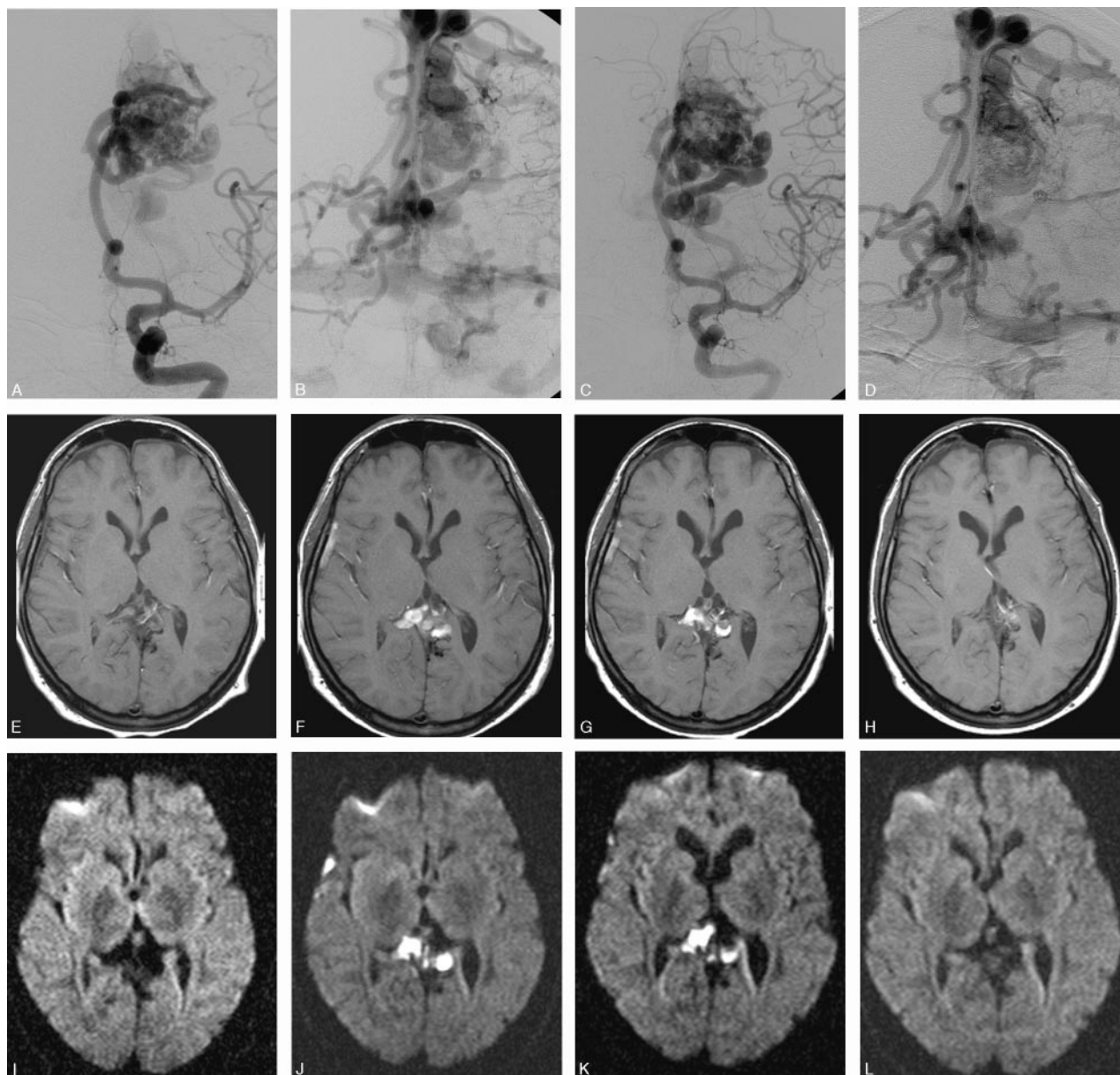

Fig 4. Parietal high-flow AVM with deep and bilateral cortical drainage.

A–D, Frontal left internal carotid angiogram, early and late phase, before and after the second embolization. Patent venous drainage is seen after the treatment.

E–L, Axial MR (*E–H*, T1-weighted, and *I–L*, DWI [*b* 1000]) immediately posttreatment, at 23 days, 35 days after treatment, and before a third treatment, 3 months later. The images illustrate the development of venous thrombosis 3 weeks after treatment in the deep and contralateral cortical veins with a complete resolution at follow-up.

for which a definite causal relation between treatment and bleed could not be established. Mortality and morbidity associated with the endovascular treatment amounted to 0% and 14.2%, respectively (mRS 1–2), which is comparable with other published data.^{23,24}

Adverse and Technical Events during the Procedure

Of 9 technical adverse events noted in 7 patients following 8 procedures (8/50), one resulted in a permanent deficit. The 4 extravasations took place in small perforators close to the nidus, all occurring while the more braided and over-the-wire dependent microcatheters were being used. This type of catheter offers better access to distal locations and small vessels but is stiffer and less floppy at the tip and induces higher axial force during catheterization than the

more flow-dependent microcatheters. Our number of perforations, however, is rather high, and we currently prefer to use the softer, flow-dependent catheters in similar situations.

MR Imaging and DWI

The mean interval between the start of treatment and the immediate postprocedural MR imaging was 28 hours, representing a phase interpreted as acute or subacute in recent publications on DWI in the stroke population.^{41–44} Immediate posttreatment MR imagings were abnormal (AVM and old lesions excluded) in 22/50 procedures (44%). Of the new “lesions,” 43/60 (72%) were found in immediate posttreatment MR imagings, all related to the endovascular procedures. Seventeen new lesions (mainly venous clots) occurred in 3 pa-

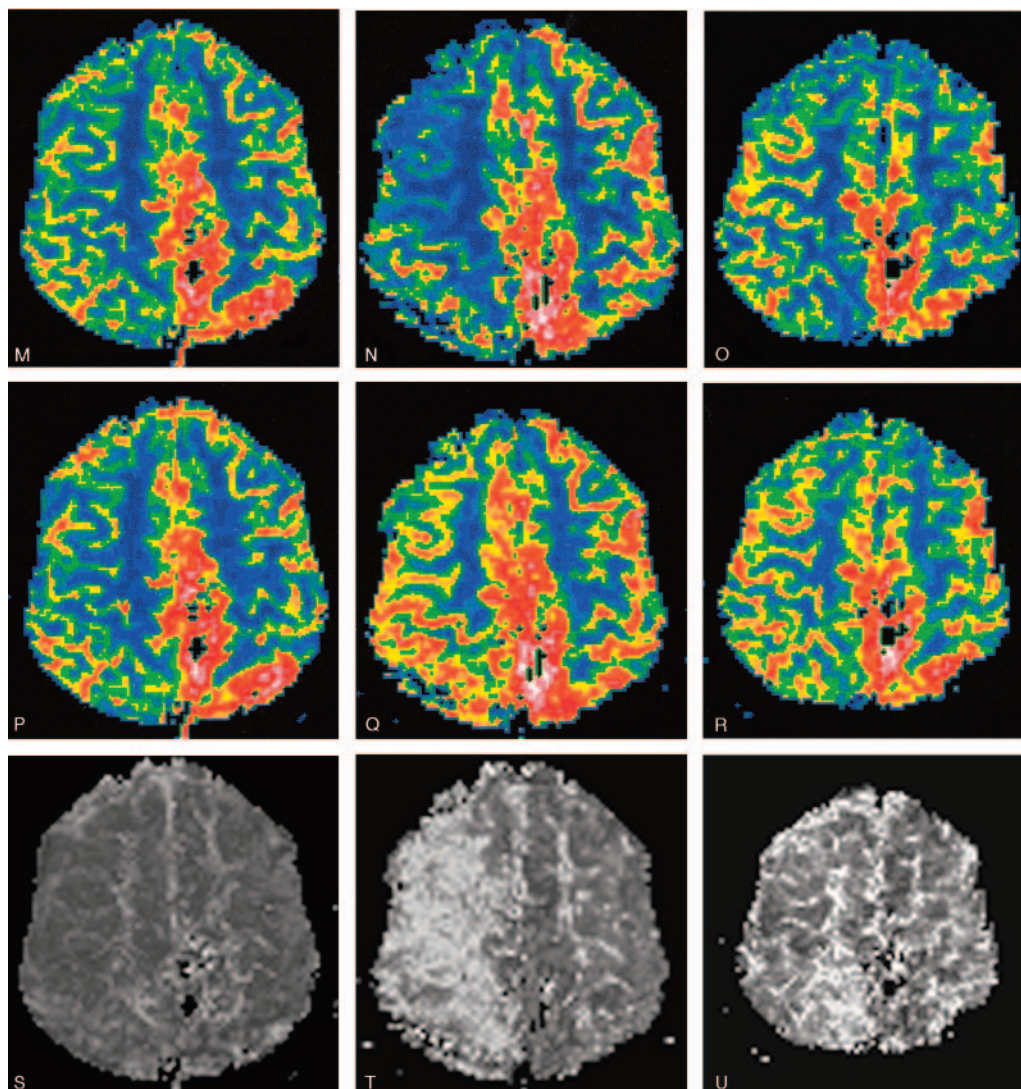

Fig. 4 Continued

M–U, rCBF (M–O) and rCBV (P–R) with the corresponding MTT (S–U): unchanged PI images after treatment (left column) are followed by a dramatic increase in MTT (severe drop in rCBF with a mild rCBV increase) 3 weeks later (middle column). A slow but almost total normalization of PI pattern was seen 9 days later (ie, after hypervolemic hemodilution) (right column). The patient was left with no symptoms.

tients between treatments—ie, after the previous postprocedural MR imaging, suggesting a risk of delayed complications (Figs 4 and 5).

Ischemic Events

MR-DWI is most sensitive to ischemic lesion at an early state.^{41–45} Multiple, often asymptomatic ischemic lesions, detected by DWI after endovascular procedures, have been reported in recent studies of intracranial aneurysms, with ischemic events noted in 10%–69% of patients.^{32–35} In our recent work on aneurysms, we found ischemic lesions in >40% of the procedures, notably in patients presenting with SAH.³⁶ In the present study, ischemic events were less frequent, seen in 22% of the procedures (in 9 patients). Of 35 lesions detected on immediate postprocedural DWI, 23 (66%) were of ischemic origin, 8 (23%) represented perinidal venous clots, and 4 (11%) were of unclear origin. Four lesions found on DWI ($b = 1000 \text{ s/mm}^2$) remained undetected on the ADC maps. In the past, we proposed that the small size of the lesions ($\leq 2 \text{ mm}$

diameter), and their close relation to the CSF (high signal intensity on ADC and low or no signal intensity on DWI) combined with poor image resolution and suboptimal contrast-to-noise ratio may have explained our failure to locate the corresponding lesions on the ADC maps.³⁶

It is interesting to note that almost 40% (9/23) of the ischemic lesions were found in close proximity to the AVM nidus, perinidally. These lesions were generally large ($>10 \text{ mm}$ diameter) and consistently associated with the superselective injection of glue. Two lesions were believed to be caused by the adverse migration of glue and 2 lesions (one $<10 \text{ mm}$ and one $>10 \text{ mm}$) developed from the arteries occluded by glue for the purpose of sealing the site of extravasations. On 2 occasions, embolizations were done in enlarged feeders supplying high-flow fistulas. Although the feeders were initially patent, MR imaging detected progressive thrombosis with subsequent ischemia along their pathways. The 3 remaining perinidal ischemic lesions were thought to be caused by occlusion of small perforators and/or arteries arising from perforators

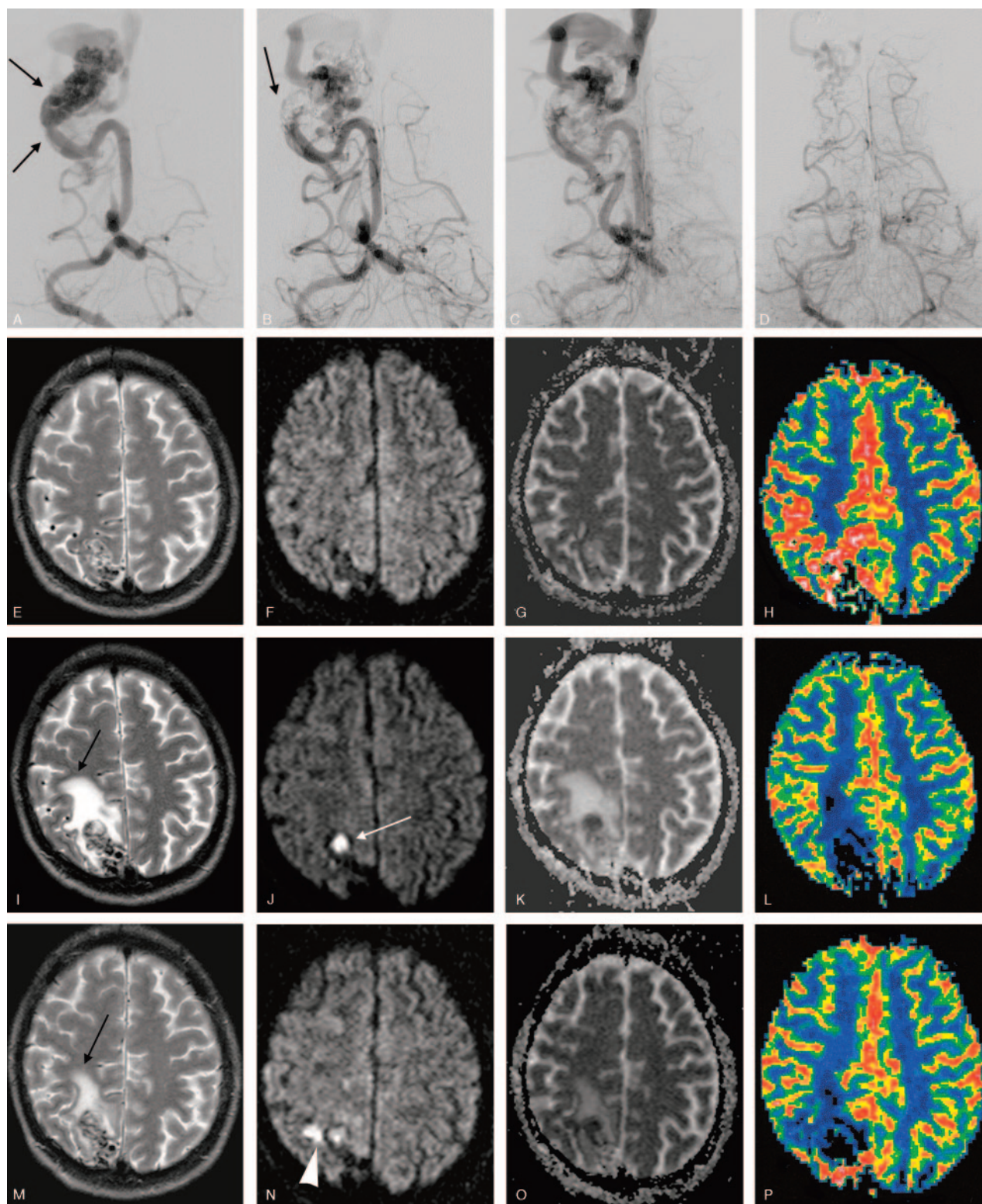

Fig 5. Occipital AVM before and after treatment.

A, Frontal right vertebral angiogram demonstrates a small, high-flow, parieto-occipital AVM with an enlarged feeder supplying 2 intranidal fistulas (*arrows*) before embolization.

B and *C*, Same projection after partial embolization. Glue can be seen at the site of the fistulas, and the venous drainage remained patent.

D, DSA, performed 6 weeks later (same projection) in conjunction with and before an additional embolization. A spontaneous occlusion of the feeder supplying the fistula is noted with a partial reduction of the nidus. The vein is still patent but reduced in size.

E–P, Axial T2-weighted, DWI, ADC maps, and rCBF done after the first embolization (*E–H*), before (*I–L*), and after (*M–P*) the second treatment. A vasogenic edema (*black arrow*) evolved in between the treatments, because of a spontaneous thrombosis of the feeder, nidus plus draining vein (*white arrow*), and decreased immediately after the second embolization. A small, perinidal ischemic lesion is seen after the last treatment (*arrowhead*). The patient experienced minor and transient headaches in between the embolizations.

Table 4: New lesions on MRI/DWI posttreatment and in between treatments (type of lesion, number, size, and location)

	Posttreatment				Between post- and next pretreatment MRI		
	Number	Location	Size	Number	Number	Location	Total lesions
Ischemic (i)	23 (6 - ai)	4 C 1 SC 3 BGL 9 PN 1 WM 5 C-bell	<4 4–10 11–20 >20	7 7 5 4	1	PN	24
Venous Thrombosis/clots (vt)	8	8 PN	<4 4–10	5 3	13* 1 PN	9 C 3 deep.v	21
Uncertain (i or vt)	4	4 PN	<4 4–10	3 1			4
ICH	4	1 PN 1 C 1 SC 1 BGL	<10 10–20 >20	1 2 1	2		6
Vasogenic edema	4 (→2 ICH)		(<10 10–20)	2) 2)	1**	PN/SC	5
Total	43				17 (4 patients)	60/60	

Note:—ICH indicates intracerebral hematoma; ai, lesions related to catheterization during the diagnostic part of the procedure; C, cortical; SC, subcortical; BGL, basal ganglia; PN, perinidal (close to the nidus); WM, white matter; C-bell, cerebellar hemisphere; Deep, deep veins.

* Progressive venous thrombosis >2 weeks after treatment.

** Developed vasogenic edema because of combined thrombosis of a feeding artery, the nidus, and vein (represented as 1/13 vt above).

Table 5: Signs and symptoms, clinical course, and final outcome

Signs and Symptoms	0–5 Days after Each Embolization	New Symptoms Occurring after Discharge/between Embolizations	At Last Evaluation***				Outcome (Related to Embolization)
			Transient	Reduced	Unchanged	Worse	
Hemiparesis	2 (1*)	1**	2	1			1 mRS 2 (**)
Paresthesia	1	1*	2				
Dysphasia and/or dysarthria/dyscalcyli	2 (1*)		2				
Hemianopsia	2 (1*)	1	2	1			1 mRS 2
Diplopia	2 (1*)		2				
Seventh nerve palsy	1 (1*)	1*	2				
Allodynia		1		1			1 mRS 1
Miscellaneous	2	2	4				
Headache	1* (ev)	1					
Dyscoordination		1					
Confusion	1*						
Total	12 (7 patients)	7 (4 patients)	16	3			3

Note:—1* indicates that one patient in the category had combined symptoms and is included in the other subgroups (hemiparesis plus N VII palsy in one, hemianopsia plus diplopia plus confusion in a second, dysphasia and headache in a third, and paresthesia plus N VII palsy in a fourth patient); **, patient with ICH 2 months after second embolization (uncertain if related to treatment); ***, evaluation within 12 months after complete occlusion (8 patients) or before radiotherapy (13 patients); mRS, modified Rankin scale; 1, minor symptoms; 2, some restriction in lifestyle.

close to the nidus, thus supplying the nidus as well as the surrounding parenchyma. This type of event can be avoided to some extent by applying the embolizations close to the nidus and in full flow control (the catheter wedged to the vessel wall). Under less-favorable conditions, however, AVMs are fed primarily by small perforating arteries. This is seen especially after previous embolizations, as was the case in the latter 3 situations described above.

One large ischemic lesion with hemorrhagic transformation, found distal to the nidus, was induced by a combination of reflux of the embolic agent (Onyx) and a glued catheter. We decided to leave the catheter in place knowing that this might involve a slight increase in the risk of ischemia, as described by Debrun et al.⁴⁶ The remaining ischemic lesions were mostly small, almost invariably located distally of or apart from the treated AVM. Six of them were considered to be associated with the diagnostic angiography. Data from recent DWI stud-

ies suggest that ischemic events occur in as many as 25% of patients during DSA.⁴⁷ Although commonly mild and asymptomatic, these complications may be associated with devastating consequences.

The value of using DWI and PI in combination is well known, not the least for evaluation of tissue at risk (the penumbra) and prediction of ischemic stroke outcome.^{48–51} Most of our ischemic lesions detected on DWI were comparable in size to, or larger than, those seen on PI. Few patients were left with permanent infarcts, despite a distinct decrease in ADC. Similar patterns, often involving moderately decreased ADC, have been described and interpreted as signs of early reperfusion and lesion reversibility.^{42,45} It is conceivable that the location of many lesions in the perinidal area with high-flow and perinidal angiogenesis may have provided favorable conditions for reperfusion. This might explain the common findings of minor and short-lasting deficits in the presence of rel-

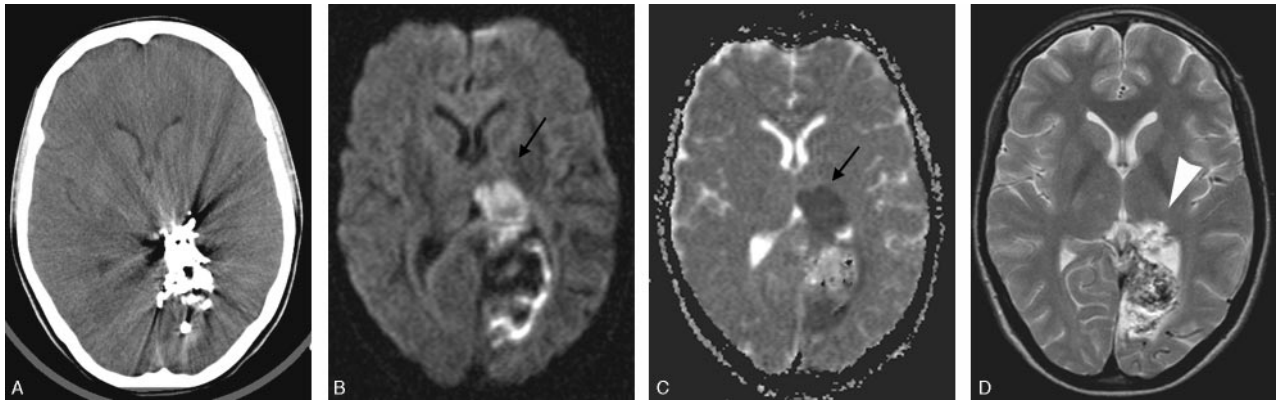

Fig 6. Patient with an occipital AVM. Procedure-related technical events occurred during treatment (reflux of glue and a glued catheter).

A, Axial CT performed the day after treatment illustrates the severe artifacts caused by the glue, but no obvious ischemic lesion is noted.

B and C, Corresponding sections on postprocedural MR-DWI/ADC demonstrate a rather large ischemic lesion (arrows) within the left thalamic nucleus (not seen on the CT image).

D, Axial T2-weighted MR image at follow-up shows a small and permanent infarct in the posterior portion of the left thalamus (arrowhead).

atively extensive lesions as well as the observation that most lesions, in particular those located perinidally, appeared to be more or less reversible (Fig 6). In addition, some of the lesions might be of venous rather than arterial origin. Recent reports have suggested that restricted diffusion and cytotoxic edema may occur in venous thrombosis, though with better options for reversibility than arterial stroke, probably due to less impairment on local perfusion and cell membrane function.^{52,53}

Venous Thrombosis and Related Hemorrhage

In 2 patients, venous thrombosis was seen at the time of clinical presentation of the high-flow AVM and before the first embolization. On 8 occasions, venous clotting was recognized intra- or perinidally on posttreatment MR imaging. Three patients who developed progressive cortical and/or deep venous occlusions between treatments had undergone partial embolizations of high-flow AVMs with the veins left patent. One of these patients suffered a transient episode of headache and uncoordination 16 days after treatment but did not seek medical attention and hence did not undergo MR imaging examination. On the subsequent MR imaging before the second embolization 6 weeks later, the thrombosis was detected along with a subacute hematoma in resolution. Delayed venous thrombosis is a potential complication to endovascular treatment of AVMs.⁵⁴ The other 2 patients are discussed below.

It is interesting to note that most venous clots, whether acute or subacute, showed DWI (and ADC) signal intensity patterns that were barely distinguishable from those seen with ischemic lesions. Correlating the DWI findings with the corresponding morphologic MR imaging (subacute clots are hyperintense on T1-weighted images) and DSA enabled us to confirm the location of these lesions and conclude that they did not represent ischemic events. Clots were generally thinner and more tubular in appearance than ischemic lesions. Even the central portion of the hematoma had signal intensity similar to that of an ischemic lesion. Each hematoma, however, was surrounded by a black rim of hemosiderin on FLASH and T2-weighted images, which is consistent with findings reported elsewhere.^{55,56}

Repeat MR examinations allowed us to follow the change in DWI signal intensity pattern over time. The process of “nor-

malization” differed significantly between the true ischemic lesions and the clots. The ischemic lesions seen on DWI consistently disappeared between examinations, whereas the diffusion pattern (high signal intensity on DWI and low on ADC maps) tended to remain unchanged for prolonged periods of time when representing a hematoma or clot in a draining vein. “Normalization” occurred especially late in clots and remained unchanged for several months in some veins.

Ischemic events and perinidal venous thrombosis in conjunction with embolization of intracerebral AVMs appear to be more frequent than previously understood.

Most ischemic episodes are asymptomatic or accompanied by transient symptoms and therefore not reported. Furthermore, most lesions are unlikely to be detected by CT or T2-weighted MR imaging alone for several reasons, among them DWI is known to be more sensitive to acute ischemia than CT and ordinary SE sequences.^{43,44} MR imaging is also less likely than CT to be disturbed by artifacts from the embolic agents (Fig 6).²⁹ Hence, because of their size and/or the concealing effect of extensive artifacts induced by the glue (*n*-BCA, Onyx), most small peripheral lesions and large perinidal ischemic lesions would have escaped detection by CT. Consequently, the various mechanisms underlying the transient or permanent deficits resulting from embolization-related ischemic events can be identified and distinguished only by the extensive use of MR, including DWI. New multidetector CT units that use thin sections may, however, overcome some of these limitations.

Vasogenic Edema and Hemorrhage

Vasogenic edema surrounding a draining vein was found in one patient before treatment and resolved after embolizations and shunt reduction. Although the procedures were uneventful, vasogenic edema appeared around the nidus on MR imaging immediately after treatment in 4 patients and between treatments in one patient with a progressive venous occlusion (Fig 5). Perfusion was decreased in the area of edema. The edema was initially asymptomatic in the first 4 patients. Three days later, 2 patients developed paresthesia and hemiparesis, respectively, both transient. In one of the patients, however, allodynia developed later. In each of the 2

patients, postprocedural MR imaging, including FLASH images, failed to visualize a hemorrhagic component, though a minor hematoma organized around the AVM nidus was revealed on CT performed 2 days later (Fig 3). However, the virtually identical appearances of the susceptibility artifacts generated by glue and hemorrhage may explain the failure of FLASH sequences to identify the hemorrhage.

The vasogenic edema may also have reflected a minimal vascular tear with a slowly progressing hemorrhage that initially went unnoticed. Alternatively, it may have served as a precursor for hemorrhage. Three patients with vasogenic edema did not show any bleeding. In all 5 patients, a minimal volume of glue had entered into the draining veins of the AVM. The immediate postprocedural DSA showed no interference with the venous drainage, though in one case the dominant draining vein was not opacified afterward. We believe that vasogenic edema may be caused by venous congestion with or without venous thrombosis and that it may be associated with an increased risk of hemorrhage, especially in high-flow AVMs.⁵⁷

Early asymptomatic hematomas showing typical patterns on MR imaging, including DWI, were seen in 2 patients subsequent to uneventful procedures.^{55,56} The bleeding may have been caused by a vascular tear associated with the retraction of the catheter or by overextension of the nidus/vessel during embolization.

PI

To make an exact definition of the nidus on the PI proved to be extremely difficult, in part because the perfusion disturbances almost invariably exceeded the size of the AVM. The increases in rCBF and rCBV were similar and correlated more to the distribution of the draining veins than to the feeding arteries. Whenever the cortical and draining veins were multiple and diverging toward a long extension of the draining dural sinus, the area of increased perfusion tended to be larger than the size of the AVM (ie, overestimated). Hence, it was almost impossible to evaluate the perfusion pattern in the parenchyma located in close proximity to the nidus or between the draining veins (Fig 2). With few exceptions, no major disturbances of rCBF/rCBV or MTT were found in the parenchyma distally or contralaterally to the AVM before or immediately after treatment. These observations do conflict with the conclusions of Guo et al.³¹

Immediate decrease of rCBV and rCBF close to the AVM was seen in only 48% of the procedures, mostly following total or near-total AVM occlusion and reduction of the shunt. In another 48%, no immediate change was noted. This is not surprising, in light of the partial reduction of the nidus and the regular patency of the veins without instant adaptation (lumen reduction) to the reduced flow.

Pretreatment MTTs of 2 patients were abnormal. In one patient, the high-flow AVM was drained by a venous ectasia associated with a functional stenosis at the passage through the dura into the superior sagittal sinus. Instant normalization with increased rCBF and decreased rCBV, as well as MTT ($MTT = rCBV/rCBF$), were noted after treatment. This may be explained by a shunt reduction resulting in a decrease of the pressure in the venous system. In another patient, the perfusion pattern was disturbed with prolonged MTT in both hemi-

spheres because of an underlying frontal AVM and bilateral vascular occlusions within the circle of Willis (a Moyamoya-like appearance) before embolization. The right-sided high-flow AVM was fed by the left ICA through the anterior communicating artery and by retrograde flow from pial anastomosis. Because a connection between the stroke and the AVM could not be ruled out, we decided to embolize the fistula, reduce the size of the nidus, and, if possible, improve the perfusion in both hemispheres. Posttreatment MTT was improved bilaterally. The improvement, however, was more pronounced contralateral to the AVM. In addition, we found that the nidus could be defined more precisely. In an attempt to comprehend our observation fully, one of us (R.W.) confirmed our visual impression by making additional measurements of the MTT bilaterally before and after treatment.⁵⁸

Revascularization or spontaneous AVM thrombosis, depicted as an increased or decreased perfusion pattern around the nidus, developed during the course of 7 procedures. In the latter case, the decrease in rCBV and rCBF indicated that the draining veins had adapted to the reduced shunt or become part of the veins draining the normal brain.

Two patients (discussed above) with venous thrombosis progressing between the treatments showed impaired perfusion. In the patient with extensive vasogenic edema, perfusion was decreased (both rCBF and rCBV). Following treatment, however, the edema was almost totally reabsorbed and the PI ameliorated (Fig 5). Plausibly, the edema was caused by locally increased perfusion pressure, induced by the venous outflow obstruction, that was eliminated instantly with the reduction of the AVM shunt. The second patient presented with minor left-sided symptoms 3 weeks after an uneventful treatment of a high-flow AVM in the left cerebral hemisphere. Although no signs of ischemia were detected on DWI, PI revealed a severely disturbed and prolonged MTT (reduced rCBF and moderately increased rCBV) in the right hemisphere (Fig 4). Re-evaluation of the postprocedural DSA confirmed patent vessels with the draining veins free from stagnation and glue. Following treatment with intravenous heparin and hypervolemic hemodilution, the patient became asymptomatic and the PI pattern was almost normalized within 9 days.

Because, in this patient, the brain could not compensate for the diminished perfusion by progressive vasodilation, we assume that rCBF had begun to fall. The compensatory vasodilation in response to increased rCBV, normally seen in arterial occlusions, appears to be less pronounced with hypoperfusion emanating from a venous occlusion, probably because the venous system is then forced to work against a higher pressure gradient.

Although our understanding of the complex pattern of cerebral autoregulation and PI findings is still incomplete, we could nevertheless use the information from PI to estimate the degree of variations in cerebral perfusion and initiate appropriate treatment.

Specific perfusion patterns indicating the presence of steal phenomena, reported in some recent publications on AVM, could not be found in the present study.³¹ In accordance with other investigators, we question the theory of arterial hypoperfusion causing a steal phenomenon around an AVM.⁵⁹

Although this was a single-center study involving a relatively small number of patients, we believe that the results

indicate an involvement of the venous system in AVMs beyond the realm of mere complications.²⁸ Although the morphologic and/or clinical manifestations of the complications vary considerably in our study, they correspond to those generally seen in patients presenting with an AVM. It is our understanding that the extent of venous obstruction may vary over time and might sometimes be induced by spontaneous thrombosis, especially in high-flow AVMs, with or without venous ectasia. It may trigger an elevation of the mean vascular pressure and induce either hypoperfusion in the surrounding parenchyma or increased stress on the fragile vessel, already involuted by high-flow angiopathy, and in the nidus.

For these reasons, we are adopting a more favorable approach to postprocedural anticoagulation therapy for patients with conditions such as hypercoagulation disorders, high-flow AVMs, venous ectasia, and functional stenosis. The purpose of such therapy is to prevent rapidly progressive thrombosis and reduce the risk of ischemia and late bleeding. So far, our results have been positive and without any reports of adverse events.

Conclusion

MR imaging with DWI and PI can contribute significantly to our understanding of transient and permanent neurologic deficits following AVM treatment. Most symptoms, including the transient ones, are associated with morphologic lesions on MR imaging with DWI and PI. Endovascular procedures appear to be associated with more ischemic events and followed by less-immediate hemodynamic disturbances than previously understood. Ischemic lesions frequently had a perinidal location and tended to be reversible. The overall information obtained by the consistent use of DWI and PI proved to be useful in our efforts to develop optimal management strategies, especially in patients with complex disorders or late procedural complications. The venous system appears to play a prominent part in the course of AVMs as well as in the complications associated with their endovascular therapy.

Furthermore, our observations may have the potential to improve the understanding of some complications related to surgery and radiation therapy in AVM. Nevertheless, further research is required.

References

- Karhunen PJ, Penttilä A, Erkinjuntti T. Arteriovenous malformations of the brain: imaging by postmortem angiography. *Forensic Sci Int* 1990;48:9–19
- Jellinger K. Vascular malformation of the central nervous system: a morphological overview. *Neurosurg Rev* 1986;9:177–216
- Stapf C, Mast H, Sciacca, et al. The New York Island AVM study: design, study progress and initial results. *Stroke* 2003;34:e29–e33
- Crawford PM, West CR, Chadwick DW, et al. Arteriovenous malformation of the brain: natural history in unoperated patients. *J Neurosurg Psychiatr* 1986;49:1–10
- Ondra SL, Troupp H, George ED, et al. The natural history of symptomatic arteriovenous malformations of the brain: a 24 year follow-up assessment. *J Neurosurg* 1990;73:387–91
- Hofmeister C, Stapf C, Hartmann A, et al. Demographic, morphological and clinical characteristics of 1289 patients with brain arteriovenous malformation. *Stroke* 2000;31:1307–10
- Mast H, Young WL, Koennecke HC, et al. Risk of spontaneous haemorrhage after diagnosis of cerebral arteriovenous malformation. *Lancet* 1997;350:1065–68
- Karlsson B, Lindquist C, Johansson A, et al. Annual risk for the first hemorrhage from untreated cerebral arteriovenous malformations. *Min Invas Neurosurg* 1997;40:40–46
- Mansmann U, Meisel J, Brock M, et al. Factors associated with intracranial hemorrhage in cases of cerebral arteriovenous malformation. *Neurosurgery* 2000;46:272–81
- Soderman M, Andersson T, Karlsson B, et al. Management of patients with brain arteriovenous malformations. *Eur J Radiol* 2003;46:195–205
- Deruty R, Pelissou-Guyotat I, Morel C, et al. Reflection on the management of cerebral arteriovenous malformations. *Surg Neurol* 1998;50:245–55
- Lawton MT, Spetzler-Martin grade III arteriovenous malformations: surgical results and modification of the grading scale. *Neurosurgery* 2003;52:740–48
- Zhao J, Wang S, Li J, et al. Clinical risks and surgical results of patients with arteriovenous malformations. *Surg Neurol* 2005;63:156–61
- Pik JH, Morgan MK. Microsurgery for small arteriovenous malformations of the brain: result in 110 consecutive patients. *Neurosurgery* 2000;47:571–75
- Pollock BE, Gorman DA, Coffey RJ. Patient outcome after arteriovenous malformation radiosurgery management: results based on 5–14 years follow-up study. *Neurosurgery* 2003;52:1291–96
- Karlsson B, Lindquist C, Steiner L. Prediction of obliteration after gamma knife surgery for cerebral arteriovenous malformations. *Neurosurgery* 1997;40:425–30
- Wikholm G, Lundqvist C, Svendsen P. Embolizations of arteriovenous malformations. Part I. Technique, morphology and complications. *Neurosurgery* 1996;39:448–57
- Lundqvist C, Wikholm G, Svendsen P. Embolization of cerebral arteriovenous malformations. Part II. Aspects on complications and late outcome. *Neurosurgery* 1996;39:460–67
- Valavanis A, Yasargil MG. The endovascular treatment of brain arteriovenous malformations. *Adv Tech Stand Neurosurg* 1998;24:131–214
- Gobin YP, Laurent A, Merienne L, et al. Treatment of brain arteriovenous malformation by embolization and radiosurgery. *J Neurosurg* 1996;85:19–28
- Chang SD, Marcellus ML, Marks MP, et al. Multimodality treatment of giant intracranial arteriovenous malformations. *Neurosurgery* 2003;53:1–11
- Spetzler RF, Martin NA. A proposed grading system for arteriovenous malformations. *J Neurosurg* 1986;65:476–83
- Wikholm G, Lundqvist C, Svendsen P. Transarterial embolization of cerebral arteriovenous malformations: Improvement with experience. *AJNR Am J Neuroradiol* 1995;16:1801–807
- Hartmann A, Pile-Spellman J, Stapf C, et al. Risk of endovascular treatment of brain arteriovenous malformations. *Stroke* 2002;33:1816–20
- Stapf C, Khaw AV, Sciacca RR, et al. Effect of age on clinical and morphological characteristics in patients with brain arteriovenous malformation. *Stroke* 2003;34:2664–70
- Stefani MA, Porter PJ, terBrugge KG, et al. Large and deep brain arteriovenous malformations are associated with risk of future hemorrhage. *Stroke* 2002;33:1220–24
- Redekop G, terBrugge K, Montanera W, et al. Arterial aneurysms associated with cerebral arteriovenous malformations: classification, incidence and risk of hemorrhage. *J Neurosurg* 1998;89:539–46
- Hademenos GJ, Massoud TF. Risk of intracranial arteriovenous malformation rupture due to venous drainage impairment. *Stroke* 1996;27:1072–83
- Cronquist M, Ramgren B, Motäs S, et al. Diffusion and perfusion-weighted MRI in therapeutic neurointerventional procedures. *Neuroradiology* 2001;43:662–71
- Caramia F, Santoro A, Pantano P, et al. Cerebral hemodynamics on MR perfusion images before and after bypass surgery in patients with giant intracranial aneurysms. *AJNR Am J Neuroradiol* 2001;22:1704–10
- Guo WY, Wu YT, Wu HM, et al. Toward normal perfusion after radiosurgery: perfusion MR imaging with independent component analysis of brain arteriovenous malformations. *AJNR Am J Neuroradiol* 2004;25:1636–44
- Soeda A, Sakai N, Murao K. Thromboembolic events associated with Guglielmi detachable coil embolization with use of diffusion-weighted MR imaging. Part II. Detection of the microemboli proximal to cerebral aneurysm. *AJNR Am J Neuroradiol* 2003;24:2035–38
- Soeda A, Sakai N, Sakai H, et al. Thromboembolic events associated with Guglielmi detachable coil embolization of asymptomatic cerebral aneurysms: evaluation of 66 consecutive cases with use of diffusion-weighted MR imaging. *AJNR Am J Neuroradiol* 2003;24:127–32
- Biondi A, Oppenheim C, Casasco A, et al. Cerebral aneurysms treated by Guglielmi detachable coils: evaluation with diffusion-weighted MR imaging. *AJNR Am J Neuroradiol* 2000;21:957–63
- Rordorf G, Bellon RJ, Budzik RF, et al. Silent thromboembolic events associated with the treatment of unruptured cerebral aneurysms by use of Guglielmi detachable coils: prospective study applying diffusion-weighted imaging. *AJNR Am J Neuroradiol* 2001;22:5–10
- Cronquist M, Wirestam R, Larsson EM, et al. Diffusion and perfusion MRI in patients with ruptured and unruptured aneurysms treated by endovascular coiling: complications, procedural results, MR findings and clinical outcome. *Neuroradiology* 2005;47:855–73
- Pasqualin A, Barone G, Cioffi F, et al. The relevance of anatomical and hemodynamic factors to classification of cerebral arteriovenous malformations. *Neurosurgery* 1991;28:370–79
- Ostergaard L, Weisskoff RM, Chesler DA, et al. High resolution measurements

- of cerebral blood flow using intravascular tracer bolus passages. I: Mathematical approach and statistical analysis. *Magn Reson Med* 1996;36:715–25
39. van Swieten JC, Koudstaal PJ, Visser MC, et al. Interobserver agreement for assessment of handicap in stroke patients. *Stroke* 1988;19:604–07
 40. Halbach VV, Higashida RT, Dowd CF, et al. Management of vascular perforations that occur during neurointerventional procedures. *AJNR Am J Neuroradiol* 1991;12:319–27
 41. Merland JJ, Rufenacht D, Laurent A, et al. Endovascular treatment with isobutyl cyano acrylate in patients with arteriovenous malformation of the brain: indications, results and complications. *Acta Radiol Suppl* 1986;369:621–22
 42. Schaefer PW, Grant PE, Gonzalez RG. Diffusion-weighted MR imaging of the brain. *Radiology* 2000;217:331–45
 43. Warach S, Gaa J, Edelmann RR, et al. Acute human stroke studied by whole brain echo-planar diffusion-weighted magnetic resonance imaging. *Ann Neurol* 1995;37:231–41
 44. Lovblad KO, Laubach Hj, Schlaug G, et al. Clinical experiences with diffusion-weighted MR in patients with acute stroke. *AJNR Am J Neuroradiol* 1998;19:1051–66
 45. Fiehler J, Knudsen K, Kucinski T, et al. Predictors of apparent diffusion coefficient normalization in stroke patients. *Stroke* 2004;35:514–19
 46. Debrun GM, Aletich VA, Shownkeen H, et al. Glued catheters during embolizations of brain AVMs with acrylic glue. *Interv Neurorad* 1997;3:13–19
 47. Bendszus M, Koltzenburg M, Burger R, et al. Silent embolism in diagnostic cerebral angiography and neurointerventional procedures: a prospective study. *Lancet* 1999;354:1594–97
 48. Barber PA, Darby DG, Davis SM, et al. Prediction of stroke outcome with echo-planar perfusion- and diffusion-weighted MRI. *Neurology* 1998;51:418–26
 49. Warach S, Dashe JF, Edelman RR. Clinical outcome in ischemic stroke predicted by early diffusion-weighted and perfusion weighted magnetic resonance imaging: a preliminary analysis. *J Cereb Blood Flow Metab* 1996;16:53–59
 50. Sorensen AG, Copen WA, Østergaard L, et al. Hyperacute stroke: simultaneous measurements of relative blood volume, relative cerebral blood flow and mean transit time. *Radiology* 1999;210:519–27
 51. Tong DC, Yenari MA, Moseley ME, et al. Correlation of perfusion- and diffusion weighted MRI with NIHSS score in acute (<6.5 hour) ischemic stroke. *Neurology* 1998;50:864–70
 52. Manzione J, Newman GC, Shapiro A, et al. Diffusion and perfusion weighted imaging of dural sinus thrombosis. *AJNR Am J Neuroradiol* 2000;21:68–73
 53. Ducreux D, Oppenheim C, Vandamme X, et al. Diffusion-weighted imaging patterns of brain damage associated with cerebral venous thrombosis. *AJNR Am J Neuroradiol* 2001;22:261–68
 54. Duckweiler GR, Dion JE, Vinuela F, et al. Delayed venous occlusion following embolotherapy of vascular malformation in the brain. *AJNR Am J Neuroradiol* 1992;13:1571–79
 55. Alemany Ripoll M, Stenborg A, Sonninen P, et al. Detection and appearance of intraparenchymal haematomas of the brain at 1.5T with spin-echo, FLAIR and GE sequences: poor relationship to the age of the haematoma. *Neuroradiol* 2004;46:435–43
 56. Morita N, Harada M, Yoneda K, et al. A characteristic feature of acute haematomas in the brain on echo-planar diffusion-weighted imaging. *Neuroradiol* 2002;44:907–11
 57. Yoshikawa T, Abe O, Tsuchiya K, et al. Diffusion-weighted magnetic resonance imaging of dural sinus thrombosis. *Neuroradiol* 2002;44:481–88
 58. Kikuchi K, Murase K, Miki H, et al. Quantitative evaluation of mean transit times obtained with dynamic susceptibility contrast-enhanced MR imaging and with ¹³³Xe SPECT in occlusive cerebrovascular disease. *AJR Am J Roentgenol* 2002;179:229–35
 59. Mast H, Mohr JP, Osipov A, et al. Steal is an unestablished mechanism for the clinical presentation of cerebral arteriovenous malformations. *Stroke* 1995;26:1215–20