



Get Clarity On Generics

Cost-Effective CT & MRI Contrast Agents

  **FRESENIUS
KABI**

[WATCH VIDEO](#)

AJNR

This information is current as
of August 22, 2025.

Validation of an MRI Brain Injury and Growth Scoring System in Very Preterm Infants Scanned at 29- to 35-Week Postmenstrual Age

J.M. George, S. Fiori, J. Fripp, K. Pannek, J. Bursle, R.X. Moldrich, A. Guzzetta, A. Coulthard, R.S. Ware, S.E. Rose, P.B. Colditz and R.N. Boyd

AJNR Am J Neuroradiol 2017, 38 (7) 1435-1442

doi: <https://doi.org/10.3174/ajnr.A5191>

<http://www.ajnr.org/content/38/7/1435>

Validation of an MRI Brain Injury and Growth Scoring System in Very Preterm Infants Scanned at 29- to 35-Week Postmenstrual Age

J.M. George, S. Fiori, J. Fripp, K. Pannek, J. Bursle, R.X. Moldrich, A. Guzzetta, A. Coulthard, R.S. Ware, S.E. Rose, P.B. Colditz, and R.N. Boyd



ABSTRACT

BACKGROUND AND PURPOSE: The diagnostic and prognostic potential of brain MR imaging before term-equivalent age is limited until valid MR imaging scoring systems are available. This study aimed to validate an MR imaging scoring system of brain injury and impaired growth for use at 29 to 35 weeks postmenstrual age in infants born at <31 weeks gestational age.

MATERIALS AND METHODS: Eighty-three infants in a prospective cohort study underwent early 3T MR imaging between 29 and 35 weeks' postmenstrual age (mean, $32^{+2} \pm 1^{+3}$ weeks; 49 males, born at median gestation of 28^{+4} weeks; range, 23^{+6} – 30^{+6} weeks; mean birthweight, 1068 ± 312 g). Seventy-seven infants had a second MR scan at term-equivalent age (mean, $40^{+6} \pm 1^{+3}$ weeks). Structural images were scored using a modified scoring system which generated WM, cortical gray matter, deep gray matter, cerebellar, and global scores. Outcome at 12-months corrected age (mean, 12 months 4 days $\pm 1^{+2}$ weeks) consisted of the Bayley Scales of Infant and Toddler Development, 3rd ed. (Bayley III), and the Neuro-Sensory Motor Developmental Assessment.

RESULTS: Early MR imaging global, WM, and deep gray matter scores were negatively associated with Bayley III motor (regression coefficient for global score $\beta = -1.31$; 95% CI, -2.39 to -0.23 ; $P = .02$), cognitive ($\beta = -1.52$; 95% CI, -2.39 to -0.65 ; $P < .01$) and the Neuro-Sensory Motor Developmental Assessment outcomes ($\beta = -1.73$; 95% CI, -3.19 to -0.28 ; $P = .02$). Early MR imaging cerebellar scores were negatively associated with the Neuro-Sensory Motor Developmental Assessment ($\beta = -5.99$; 95% CI, -11.82 to -0.16 ; $P = .04$). Results were reconfirmed at term-equivalent-age MR imaging.

CONCLUSIONS: This clinically accessible MR imaging scoring system is valid for use at 29 to 35 weeks postmenstrual age in infants born very preterm. It enables identification of infants at risk of adverse outcomes before the current standard of term-equivalent age.

ABBREVIATIONS: CA = corrected age; c- = corrected; CGM = cortical gray matter; DGM = deep gray matter; ICC = intraclass correlation coefficient; NSMDA = Neuro-Sensory Motor Developmental Assessment; PMA = postmenstrual age; TEA = term-equivalent age

Preterm infants are at risk of brain injury and impaired brain growth and consequently poorer outcomes in infancy and

childhood.^{1–6} Scoring of structural MR imaging to classify brain injury and growth has been validated for use at term-equivalent age (TEA) in infants born preterm.^{1,7} Initial systems were qualitative, focusing on classification of the severity of WM and cortical gray matter (CGM) injuries.^{7–9} The degree of WM abnormality demonstrated significant associations with concurrent motor, neurologic, and neurobehavioral performance^{10–13} and increas-

Received October 19, 2016; accepted after revision February 21, 2017.

From the Queensland Cerebral Palsy and Rehabilitation Research Centre (J.M.G., R.N.B.), Centre for Children's Health Research, Faculty of Medicine; University of Queensland Centre for Clinical Research (R.X.M., P.B.C.), Discipline of Medical Imaging (A.C.); and Queensland Centre for Intellectual and Developmental Disability (R.S.W.), The University of Queensland, Brisbane, Australia; Stella Maris Scientific Institute (S.F., A.G.), Department of Developmental Neuroscience, Pisa, Italy; Health and Biosecurity (J.F., K.P., S.E.R.), The Australian e-Health Research Centre, Commonwealth Scientific and Industrial Research Organisation, Brisbane, Australia; Department of Medical Imaging (J.B., A.C.) and Perinatal Research Centre (P.B.C.), Royal Brisbane and Women's Hospital, Brisbane, Australia; and Menzies Health Institute Queensland (R.S.W.), Griffith University, Brisbane, Australia.

This work was supported by grants from the Cerebral Palsy Alliance Research Foundation (IRG1413), the Financial Markets Foundation for Children (2014–074), and the Queensland Government (Smart State; Health Practitioner Stimulus Grant). The authors received funding from The University of Queensland (University of Queensland Research Scholarship, J.M.G.), the Queensland Government (Smart State PhD Scholarship, J.M.G.), and the National Health and Medical Research Council (Research Fellowship 1105038, R.N.B.).

Clinical Trial Registration: Australian New Zealand Clinical Trials Registry; Trial Registration Number: ACTRN12613000280707; Web address of trial: <http://www.ANZCTR.org.au/ACTRN12613000280707.aspx>.

Please address correspondence to Joanne M. George, Queensland Cerebral Palsy and Rehabilitation Research Centre, Centre for Children's Health Research, The University of Queensland, Level 6, 62 Graham St, South Brisbane, Queensland, 4101, Australia; e-mail: j.george2@uq.edu.au

Indicates open access to non-subscribers at www.ajnr.org

Indicates article with supplemental on-line tables.

Indicates article with supplemental on-line photos.

<http://dx.doi.org/10.3174/ajnr.A5191>

ing WM abnormality was associated with poorer motor and cognitive outcomes.^{1,2,5,7,14-16}

Scoring systems of MR imaging at TEA were further developed to include quantitative biometrics to measure the impact of secondary brain maturation and growth following preterm brain injury.¹⁷ These brain metrics correlated with brain volumes and differentiated preterm and term-born infants at TEA MR imaging.¹⁷ At TEA, transcerebellar diameter was associated with fidgety general movements at 3-month corrected age (CA),¹⁸ poorer cognitive outcomes at 12-month CA,¹⁹ and poorer motor and cognitive outcomes at 2-year CA.²⁰ Reduced deep gray matter area at TEA was associated with poorer motor and cognitive outcomes,¹⁹ and an increased interhemispheric distance independently predicted poorer cognitive development at 2-year CA.³ Reduced biparietal width at TEA predicted both motor and cognitive outcomes at 2-year CA in infants born very preterm.^{3,21}

Term-equivalent age MR imaging scoring systems have been further developed to include evaluation of deep gray matter (DGM) structures and the cerebellum.²² At TEA, global brain abnormality scores were significantly associated with motor outcomes at 2-years CA²³; and cognitive outcomes, at 7 years.^{24,25} Deep gray matter scores were significantly associated with poorer attention and processing speeds, memory, and learning.^{24,25}

With safe earlier MR imaging now possible with MR compatible incubators, valid scoring systems for use earlier than TEA are required. The aim of this study was to validate an MR imaging scoring system previously developed for very preterm infants at TEA in a cohort of infants born <31-weeks gestational age with MR imaging between 29 and 35 weeks' postmenstrual age (PMA).²² The study aimed to establish predictive validity for motor and cognitive outcomes at 12-months CA. Secondary aims were to examine inter- and intrarater reproducibility and to examine relationships between global brain abnormality categories and known perinatal risk factors. It was hypothesized that the scoring system would be valid and reliable for use at this earlier time point but with more infants classified with brain abnormalities, due to immaturity rather than injury.

MATERIALS AND METHODS

Study Design and Participants

This prospective cohort study of infants born at <31-weeks gestational age was conducted at the Royal Brisbane and Women's Hospital, Brisbane, Australia, between February 2013 and April 2015. Preterm infants were eligible if they had no congenital abnormality, and their parents/caregivers were English-speaking who lived within a 200-km radius of the hospital.²⁶ A reference sample of healthy term-born infants was simultaneously recruited to generate reference values and cut-points for the regional brain measurements that form part of the scoring system. Inclusion criteria for term-born infants were a gestational age at birth of 38–41 weeks; birthweight above the 10th percentile; an uncomplicated pregnancy, delivery, and postpartum period; and normal neurologic examination findings.²⁶ Ethics approval was obtained from the Royal Brisbane and Women's Hospital Human Research Ethics Committee (HREC/12/QRBW/245) and The University of Queensland (2012001060), and the trial was

registered with the Australian New Zealand Clinical Trials Registry (ACTRN12613000280707).

MR Imaging Acquisition

Brain MR imaging was performed during sleep without sedation between 30 and 32 weeks PMA or when the infant was medically stable (range, 29 to 35 weeks PMA, early MR imaging) and again at TEA (40 to 42 weeks PMA, term MR imaging). Infants were scanned by using a 3T MR imaging scanner, Tim Trio (Siemens Erlangen, Germany), using an MR compatible incubator with its dedicated neonatal head coil (Nomag incubator; LMT Lammers Medical Technology, Lübeck, Germany). Coronal, axial, and sagittal T2-weighted HASTE (TR/TE, 2000/90 ms; flip angle, 150°; FOV, 200 × 160 mm; matrix, 320 × 256; section thickness, 4 mm), axial T1 TSE (TR/TE, 1490/90 ms; flip angle, 150°; FOV, 200 × 160 mm; matrix, 256 × 180; section thickness, 2 mm), and axial multiecho T2 TSE images (TR/TE1/TE2/TE3, 10,580/27/122/189 ms; flip angle, 150°; FOV, 144 × 180 mm; matrix, 204 × 256; section thickness, 2 mm) were acquired.

MR Imaging Scoring

A standardized MR imaging scoring system according to Kidokoro et al²² was used to score all MRIs. An independent neurologist with training in radiology and experienced in neonatal MR imaging scoring (S.F.) performed the scoring. The scorer had no knowledge of any clinical characteristics of the infants except PMA at the time of scanning. Scoring was confirmed by a senior neuroradiologist (A.C.). Modifications to scoring cut-points were made by using the term reference data means and SDs.^{27,28} Scoring items and parameters are detailed in On-line Table 1, a scoring proforma is included in On-line Table 2, and On-line Figs 1–18 provide examples of lesion types and regional measurements.

Cerebral WM abnormality was rated on 6 components, with a maximum total score of 15: cystic degeneration, focal signal abnormalities, delayed myelination, thinning of the corpus callosum, dilated lateral ventricles, and reduction of WM volume.²² Myelination of the corpus callosum and posterior limb of the internal capsule was expected by 36-week PMA, so all infants were given a score of 2 for this item on early MR imaging. The CGM was rated on 3 components with a maximum total score of 8: signal abnormality, delayed gyration, and dilated extracerebral CSF space. Cerebellar and DGM abnormalities were rated on signal abnormality and volume reduction with maximum total scores of 6 for each.²² A total of WM, CGM, DGM, and cerebellar scores yielded a global brain abnormality score (0–35).²² Each of the WM, CGM, DGM, cerebellar, and global scores could be further categorized into no, mild, moderate, or severe brain abnormality categories.²² The WM total scores were categorized as none (0–2), mild (3–4), moderate (5–6), or severe (≥7) WM abnormalities. Cortical GM, DGM, and cerebellar categories used the following total scores: none (0), mild (1), moderate (2), and severe (≥3). Total global scores were classified as normal (0–3), mild (4–7), moderate (8–11), or severe (≥12) brain abnormalities.

Six regional measurements form part of the scoring: thickness of the corpus callosum (genu, body, and splenium), ventricular diameter, biparietal width, interhemispheric distance, DGM area,

and transcerebellar diameter. These measurements change with PMA at the time of MR imaging as a result of head and brain growth. To address this change and minimize the risk of confounding, we examined the relationship of each of these measures with PMA at MR imaging to derive a correction method for PMA at MR imaging. The PMA was determined on the basis of the obstetric estimate measure of gestation at delivery.²⁹ In the preterm group, early and term MR imaging data were pooled for each of the regional measures, and cases with focal brain lesions were removed to ensure that any linear relationship found was the result of age and not confounded by brain injury. For each measure that demonstrated a linear relationship with PMA at MR imaging, the regression coefficient (slope) was used to generate an equation for correction, written as: Corrected Value = Measured Value + Regression Coefficient $\times$ (40-PMA at MR Imaging). The correction was then applied to the full cohort. On-line Figs 8–10 and 15 provide instructions for conducting regional measurements, correcting the raw values, and scoring.

The regional measurements were also obtained for the term reference sample, and examination of the relationship with PMA at MR imaging was performed separately from that of the preterm group. When linear relationships were found, measurements were corrected as per the equation above. Following correction of the term reference sample regional scores, means and SDs were calculated, and these were used to create cut-points for scoring each of the respective regional measurements.

Interrater reproducibility of MR imaging scoring was tested on a separate sample with 20 MR scans from each time point scored by a second blinded rater, a pediatric radiologist (J.B.). Intrarater reproducibility was tested with 20 MR scans from each time point rescored 1 month apart (S.F.).

Neurodevelopmental Outcome at 12-Months CA

All infants underwent neurodevelopmental assessment at 12-months CA by an experienced physiotherapist blinded to MR imaging findings and medical history. The Bayley Scales of Infant and Toddler Development, 3rd ed. (Bayley III), was performed, and composite scores for motor and cognitive performance were generated.³⁰ The Neuro-Sensory Motor Developmental Assessment (NSMDA) evaluates neurologic and sensory motor function in addition to gross and fine motor performance, with total scores and functional classifications used.^{31,32} The NSMDA at 12-months CA has good predictive validity for motor and cognitive outcomes and cerebral palsy at 4-years CA for very preterm infants^{33,34} and 24-month motor and functional outcomes for infants with cerebral palsy.³⁵

Statistical Analysis

Sample size calculations were based on qualitative evaluation of MR images at TEA predicting 12-month outcomes,⁴ with 69 infants required to reject the null hypothesis with 90% power (at $P < .05$). A sample of 80 infants was recruited to account for attrition and the earlier PMA at MR imaging (29 to 35 weeks PMA).

The association between each of the 6 regional measurements and PMA at MR imaging was analyzed by using mixed-effects regression models for the preterm sample data and separately for the term reference sample data with linear regression. When a

linear relationship was found, data were centered around the mean and the relationship was examined to determine whether it was quadratic. Correction equations were then applied to the raw regional measures. Term reference sample mean and SD data were used to generate scoring cut-points for each of the regional measures. Paired t tests were used to determine statistically significant differences between early and term MR imaging item scores in the preterm group.

The association between early MR imaging scores and 12-month outcomes and term MR imaging scores and 12-month outcomes was evaluated with univariable and multivariable linear regression. Multivariable regression included potential confounders of sex, social risk, and, for the NSMDA only, CA at assessment.

To examine the predictive validity of both early and term MR imaging, we calculated sensitivity, specificity, and accuracy (percentage of cases correctly classified). Dichotomized MR imaging and outcome data were used to construct 2×2 tables. MR imaging category scores were dichotomized into normal/mild or moderate/severe categories for each of the subscales and global scores. Bayley motor and cognitive composite scores were dichotomized (by < -1 SD) and the NSMDA functional classification scores, as normal/minimal versus mild/moderate/severe/profound.

Inter- and intrarater reliability was evaluated by using intraclass correlation coefficients (ICCs) (type 3, 1). Agreement was evaluated by using the percentage level of accuracy, in which the definition for accuracy was exact score ± 1 for the subscale scores and exact score ± 2 for the global scores.

When we investigated perinatal risk factors, differences across global brain abnormality score categories were determined by using Mann-Whitney U tests (dichotomous perinatal risk factors) and Kruskal Wallis 1-way ANOVAs (continuous perinatal risk factors). Analysis was performed by using the STATA statistical package, Version 14 (StataCorp, College Station, Texas).

RESULTS

Participants

Of 214 eligible preterm infants, parents or guardians of 110 consented to the study, of whom 83 had early MR imaging and 12-month outcomes available and were included in this analysis (16 with no early MR imaging: 5 medically unstable, 1 death, 4 cancellations due to MR imaging equipment failure, 3 with no MR imaging slots, 1 withdrawn, 2 with movement artefacts; 11 failed to return for 12-month follow-up). Of these, 77/83 had a second MR scan at term. Thirty-eight term-born infants were included in the reference sample. Demographic data and MR imaging scores are summarized in Tables 1–3; 12-month outcomes are summarized in Table 4. There were minimal differences between those participants with both early and term MR imaging and those with only early MR imaging, except that all 6 participants who did not undergo their term MR imaging were classified with a higher social risk.^{36,37} Given the established relationship between higher social risk and poorer neurodevelopmental outcome and an increased risk of cerebral palsy and to address this difference in our cohort between early and term MR imaging, all multivariable analyses included social risk as a potential confounder.^{38,39} All term reference sample infants had a normal global brain abnormality category score.

Table 1: Characteristics of preterm samples and term reference sample^a

Birth and Maternal Data	Full Preterm Sample with Early MRI (n = 83)	Preterm Sample with Additional Term MRI (n = 77)	Term Reference Sample (n = 38)
Gestational age at birth (wk)	28 ⁺⁴ [26 ⁺⁶ –29 ⁺³], 23 ⁺⁶ –30 ⁺⁶	28 ⁺⁵ [26 ⁺⁶ –29 ⁺³], 23 ⁺⁶ –30 ⁺⁶	39 ⁺⁶ [39–40 ⁺³], 38 ⁺² –41 ⁺³
Birth weight (g)	1068 (312), 494–1886	1076 (322), 494–1886	3509 (317), 2932–4330
Birth head circumference (cm)	25.62 (2.38), 20.5–30.5, n = 80	25.64 (2.43), 20.5–30.5, n = 75	34.71 (1.12), 32.5–37, n = 31
Males	49 (59%)	46 (60%)	19 (50%)
Multiple births	24 (29%)	21 (27%)	0 (0%)
Premature rupture of membranes	19 (23%)	18 (23%)	4 (12%) n = 33
Cesarean delivery	60 (72%)	56 (73%)	9 (27%) n = 33
Chorioamnionitis	14 (17%)	13 (17%)	
Antenatal steroids	62 (75%)	57 (74%)	
Magnesium sulphate	43 (65%), n = 66	41 (65%), n = 63	
Higher social risk	40 (48%)	34 (44%)	5 (16%) n = 31

Note:—IQR indicates interquartile range.

^a Early MRI, 29 to 35 weeks PMA; term MRI, 40 to 42 weeks PMA. Data are No. (%), median [IQR] or mean (SD), range.

Table 2: Characteristics of preterm samples and term reference sample^a

Acquired Medical Factors	From Birth to Early MRI (n = 83)	From Birth to Term MRI (n = 77)	Term Reference Sample (n = 38)
Patent ductus arteriosus	39 (47%)	36 (47%)	
IVH	17 (20%)	16 (21%)	
IVH grade 3 or 4	4 (5%)	4 (5%)	
Periventricular leukomalacia	2 (2%)	2 (3%)	
Hydrocephalus	2 (2%)	2 (3%)	
NEC diagnosed or suspected	3 (4%)	2 (3%)	
Confirmed sepsis	3 (4%)	2 (3%)	
Total parenteral nutrition (days)	11 [8–14], 0–30	11 [8–14], 0–30	
Postnatal corticosteroids	14 (17%)	14 (18%)	
Ventilation (days)	3 [0–12], 0–48	2 [0–12], 0–48	
CPAP (days)	15 [7–25], 0–47	30 [7–47], 0–81	
Oxygen therapy (hr)	12 [1–125], 0–1515, n = 69	29 [2–370], 0–3912, n = 67	
36-week PMA O ₂ requirement		23 (30%)	
PMA at MRI (wk)	32 ⁺² (1 ⁺³), 29 ⁺³ –35 ⁺²	40 ⁺⁶ (1 ⁺³), 38 ⁺³ –46 ⁺⁴	41 ⁺³ (1), 39 ⁺² –44
Weight at MRI (g)	1500 (352), 883–2715	Early MRI 1505 (359), 883–2715 Term MRI 3127 (627), 1900–5150	3428 (378), 2500–4200, n = 31

Note:—IVH indicates intraventricular hemorrhage; NEC, necrotizing enterocolitis; CPAP, continuous positive airway pressure.

^a Data are No. (%), median [IQR] or mean (SD), range. Early MRI, 29 to 35 weeks PMA; term MRI, 40 to 42 weeks PMA.

Table 3: Characteristics of preterm sample and term reference sample^a

MRI Scores	Early MRI	Term MRI	Term Reference Sample
White matter	3 [2–4]	1 [1–3]	0 [0–0]
Cortical gray matter	0 [0–1]	0 [0–1]	0 [0–0]
Deep gray matter	0 [0–1]	0 [0–1]	0 [0–0]
Cerebellum	0 [0–0]	0 [0–1]	0 [0–0]
Global score	4 [3–7]	3 [1–5]	0 [0–0]

^a Early MRI, 29 to 35 weeks PMA; term MRI, 40 to 42 weeks PMA. Data are median [IQR].

Table 4: Bayley III and NSMDA scores at 12-month corrected age (n = 83)

Assessment	Scores
12-mo outcomes (mean) (SD)	
Age at assessment	12 months 4 days (1 ⁺² wk)
Bayley III motor composite	96.96 (14.27)
Bayley III cognitive composite	104.64 (12.07)
NSMDA total	179.53 (18.81)
12-mo outcomes dichotomized (No.) (%)	
Bayley III motor composite < –1 SD	15 (18%)
Bayley III cognitive composite < –1 SD	6 (7%)
NSMDA functional classification ≥2	7 (8%)

Associations between Regional Brain Measurements and PMA at MR Imaging

All preterm regional measures except the body of the corpus callosum demonstrated linear relationships with PMA at MR imaging

($P < .01$). In the term reference sample, linear relationships were found only for transcerebellar diameter and the genu of the corpus callosum. Results of regression analyses and corrected regional measures for the early, term, and term reference sample MRIs are presented in On-line Tables 3 and 4.

Findings in Each Scoring Domain at Early and Term MR Imaging

Results for scoring items are presented in On-line Table 1. The incidence of WM cystic lesions, CGM signal abnormality, and WM volume reduction as measured by corrected biparietal width remained stable between early and term MR imaging. A proportion of signal abnormalities in the WM and DGM resolved between early and term MR imaging. A propensity to score worse at term compared with early MR imaging was evidenced for each of the following: ventricular dilation, interhemispheric distance, volume reduction of the DGM and cerebellum, and thinning of the corpus callosum. More infants had delayed gyral maturation at early MR imaging compared with term MR imaging.

Predictive Validity of Early MR Imaging

Results of univariable and multivariable regression analyses between early MR imaging scores and neurodevelopmental outcomes are presented in Fig 1 (first row); sensitivity, specificity, and accuracy, in Table 5. Global, WM, and DGM scores on early

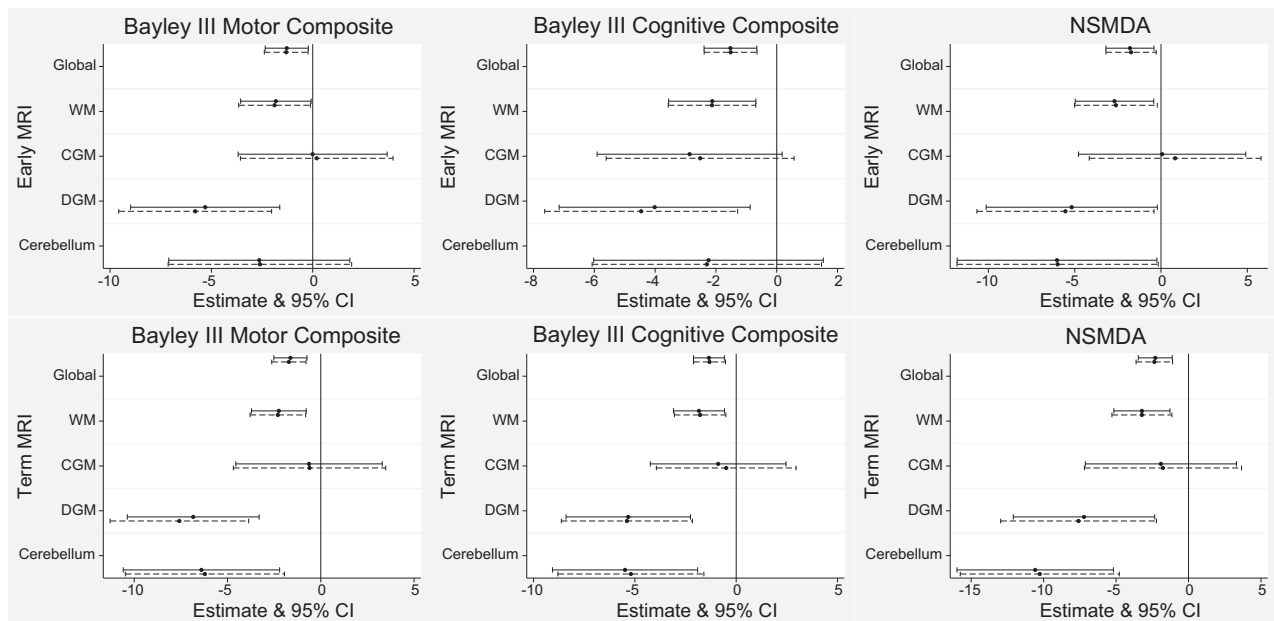

FIG 1. Associations between early (first row) and term (second row) MR imaging scores and neurodevelopmental outcome at 12-months corrected age for the preterm cohort. *Solid lines* represent univariable regression analyses, and *dashed lines* represent multivariable analyses for which sex, social risk and, for NSMDA only, corrected age at assessment were added.

Table 5: Sensitivity, specificity, and accuracy of early and term MRI scores categorized as moderate/severe to predict an outcome of < -1 SD on the Bayley III or NSMDA functional classification of mild-profound dysfunction^a

	12-Month Neurodevelopmental Outcome								
	Bayley III Motor Composite Score			Bayley III Cognitive Composite Score			NSMDA		
	Sensitivity	Specificity	Correctly Classified	Sensitivity	Specificity	Correctly Classified	Sensitivity	Specificity	Correctly Classified
Early MRI (n = 83)									
WM	33 (12–62)	78 (66–87)	70	50 (12–88)	78 (67–87)	76	43 (10–82)	78 (67–86)	75
CGM	0 (0–22)	81 (70–89)	66	0 (0–46)	83 (73–91)	77	0 (0–41)	83 (73–91)	76
DGM	40 (16–68)	94 (86–98)	84	33 (4–78)	90 (81–95)	86	43 (10–82)	91 (82–96)	87
Cerebellum	13 (2–40)	93 (84–98)	78	17 (1–64)	92 (84–97)	87	29 (4–71)	93 (85–98)	88
Global score	33 (12–62)	87 (76–94)	77	50 (12–88)	86 (76–93)	83	43 (10–82)	86 (76–93)	82
Term MRI (n = 77)									
WM	14 (2–43)	92 (82–97)	78	33 (4–78)	93 (84–98)	88	29 (4–71)	93 (84–98)	87
CGM	21 (5–51)	79 (67–89)	69	0 (0–46)	77 (66–87)	71	29 (4–71)	80 (69–89)	75
DGM	36 (13–65)	86 (75–93)	77	33 (4–78)	83 (72–91)	79	71 (29–96)	87 (77–94)	86
Cerebellum	21 (5–51)	92 (82–97)	79	33 (4–78)	92 (83–97)	87	43 (10–82)	93 (84–98)	88
Global score	14 (2–43)	90 (80–96)	77	33 (4–78)	92 (83–97)	87	29 (4–71)	91 (82–97)	86

^a Sensitivity and specificity are percentage (95% CI); "Correctly Classified" is percentage; early MRI, 29 to 35 weeks PMA; term MRI, 40 to 42 weeks PMA.

MR imaging were associated with Bayley III motor outcome multivariably (global score: $\beta = -1.31$; 95% CI, -2.39 to -0.23 ; $P = .02$). Early MR imaging WM, DGM, and global scores were associated with Bayley III cognitive outcome (global $\beta = -1.52$; 95% CI, -2.39 to -0.65 ; $P < .01$). Early MR imaging WM, DGM, cerebellar, and global scores were associated with outcome on the NSMDA (global $\beta = -1.73$; 95% CI, -3.19 to -0.28 ; $P = .02$). The sensitivity of early MR imaging global scores to predict motor, cognitive, and NSMDA outcomes ranged from 33% to 50%, specificity ranged from 86% to 87%, with the percentage of accurately classified cases ranging from 77% to 83%.

Predictive Validity of Term MR Imaging

Univariable and multivariable regression analyses between term MR imaging scores and neurodevelopmental outcomes are presented in Fig 1 (second row). Sensitivity, specificity, and accuracy

are presented in Table 5. At term MR imaging, WM, DGM, cerebellar, and global scores were associated with Bayley III motor and cognitive and NSMDA scores. Global scores were associated with Bayley III motor outcome ($\beta = -1.71$; 95% CI, -2.63 to -0.79 ; $P < .01$), cognitive outcome ($\beta = -1.32$; 95% CI, -2.10 to -0.53 ; $P < .01$), and NSMDA ($\beta = -2.36$; 95% CI, -3.62 to -1.10 ; $P < .01$). The sensitivity of term MR imaging global scores to predict motor, cognitive, and NSMDA outcomes ranged from 14% to 33%, specificity ranged from 90% to 92%, with the percentage of accurately classified cases ranging from 77% to 87%.

Inter- and Intrarater Reproducibility

Reliability and agreement results are presented in On-line Table 5. At Early MR imaging, intrarater reliability ranged from 0.82 to 0.97 (ICC), and agreement, from 90% to 100%. Interrater reliability was low for CGM (ICC = 0.08) but excellent for the other

subscales (ICC = 0.76–0.86) and the global total (ICC = 0.89). Interrater agreement ranged from 70% to 95%. At term MR imaging, intrarater reliability ICCs ranged from 0.74 to 0.96, with a global score ICC of 0.97. Intrarater agreement ranged from 90% to 100%. Interrater reliability once again showed lower reliability for CGM (ICC = 0.66); however, the other subscale ICCs ranged from 0.86 to 0.93, and the global score ICC was 0.93. Interrater agreement ranged from 80% to 100%.

Perinatal Risk Factors

Perinatal risk factors were associated with increasing severity of the MR imaging global brain abnormality category scores (Online Table 6). Early MR imaging was associated with gestational age at birth, birth weight, patent ductus arteriosus, retinopathy of prematurity, postnatal corticosteroids, ventilation, and oxygen therapy. Term MR imaging was associated with gestational age at birth, birth weight, higher social risk, retinopathy of prematurity, ventilation, oxygen requirement at 36-weeks PMA, and the requirement for home oxygen.

DISCUSSION

This clinically accessible scoring system of structural brain MR imaging for use at 29 to 35 weeks PMA for infants born at <31-week gestational age is valid. Early MR imaging WM, DGM and global brain abnormality scores were associated with Bayley III motor and cognitive scores and outcome on the NSMDA at 12-months CA. Early cerebellar scores were also associated with the NSMDA outcome. These associations were reconfirmed at term MR imaging. In addition, term MR imaging cerebellar scores were associated with Bayley III motor and cognitive outcomes.

Early MR imaging was more strongly associated with cognitive than motor outcomes. The scoring system on which this study was based has been used in 2 studies examining the relationships between TEA MR imaging and cognitive outcomes at 7 years.^{24,25} Our results support previous findings at TEA and suggest that the brain changes associated with adverse cognitive outcomes are already present as early as 29 to 35 weeks PMA.⁷

Of all MR imaging subscale scores, at early and term MR imaging, DGM demonstrated the strongest relationship with outcome. This finding supports inclusion of DGM evaluation in qualitative and semiquantitative scoring systems in this population. Cerebellar scores on early MR imaging were associated with NSMDA scores but not the Bayley III motor score. This finding is interesting because the Bayley III motor scale focuses on motor achievement, while the NSMDA evaluates the quality of motor performance, including balance and postural reactions, functions known to be modulated by the cerebellum. The NSMDA also includes assessment of muscle tone, reflexes, and sensory motor function, and at 12 months CA, has been shown to predict motor and cognitive outcomes and cerebral palsy at 4 years in preterm infants.^{33,34}

The specificity of the scoring system is reasonable, indicating that those infants whose global scoring category is moderate or severe have a high probability of poor motor and cognitive outcomes at 12-months CA. The sensitivity is relatively low, so not all infants who progress to poor motor and cognitive outcomes will be identified by this scoring system at early or term MR imaging;

however, it also means that the risk of false-positives is low. Parents indicate a desire for prognostication and early identification of outcomes,⁴⁰ and a low false-positive rate is preferable to prolonged distress of a false-positive result causing parents to spend years waiting for an adverse outcome that does not occur.^{41,42} A combination of TEA MR imaging findings and 3-month CA general movement assessment demonstrates improved predictive validity over TEA MR imaging alone,^{43–45} so evaluation of the relationships between this early MR imaging scoring system and concurrent clinical measures and the combination of early MR imaging and clinical measures to predict later outcomes is warranted.

Our results indicate that term MR imaging scores demonstrate stronger associations with 12-month outcomes than early MR imaging scores. Term MR imaging associations described here are stronger than those found by another group using the original scoring system²³; this finding suggests that the modified scoring cut-points, based on term-born reference sample data, may be an improvement over the original scale.²⁷ Their outcome was at 2-years CA rather than 12-months CA in the present study. Stronger associations of term MR imaging with outcomes may be due to small focal lesions evident on early MR imaging having resolved by term MR imaging or volume reduction becoming more apparent. Both of these require further exploration. Term MR imaging scores presented here show a lower incidence of myelination delay compared with the cohort on which the scale was originally based. In the present study, the T1 sequence was performed at the end of the MR imaging when infants were often beginning to wake up; therefore, it had a higher incidence of motion artefacts. For this reason, T2-weighted images were used to score myelination delay with their improved contrast, and this may have resulted in an overestimation of myelination compared with the earlier study.²²

CONCLUSIONS

This study presents a clinically accessible MR imaging scoring system of brain injury and growth for use from 29 to 35 weeks' PMA in infants born at <31-weeks gestational age that has good reproducibility and significant associations with motor and cognitive outcomes at 12-months CA. The tool is suitable for use in research and for assisting clinical patient management.

ACKNOWLEDGMENTS

We acknowledge the families of infants who participated in this study; the staff of the neonatal unit and department of medical imaging; study personnel Dr Melissa Lai, Donna Hovey, Kellie McGrory, Kylie Smart, Christine Finn, and Kym Morris; and Dr Francisco Perales for statistical support.

Disclosures: Joanne M. George—*RELATED: Grant:* University of Queensland Research Scholarship, *Comments:* This is a PhD living stipend (June 2012 to December 2016). I also received a scholarship from the Queensland Government from June 2012 to December 2015 (Smart State PhD Scholarship). I was awarded a Health Practitioners Research Grant (Queensland Government), which provided funds to support the broader PPREMO study; *Support for Travel to Meetings for the Study or Other Purposes:* University of Queensland, *Comments:* support for travel to conferences; *Other:* grants provided to support the PPREMO Study, *Comments:* grants from the Cerebral Palsy Alliance Research Foundation (IRG1413), the Financial Markets Foundation for Children (2014–074), and the Queensland Government (Smart State; Health Practitioner Stimulus Grant) to support this project. The PPREMO study is the

broader project, a prospective cohort study, of which the current work is a part*;
 UNRELATED: Grants/Grants Pending: National Health and Medical Research Council of Australia, Comments: A separate study, PREBO (Preterm Brain Outcomes), has been awarded funding to progress work started by the PPREMO project. A number of participants in the present study have also consented to the PREBO study, which involves follow-up at later ages. I am listed as an associate investigator on that grant.*
 Jurgen Fripp—RELATED: Grant: National Health and Medical Research Council, Comments: The Commonwealth Scientific and Industrial Research Organisation received some funds to perform image analysis from the research grant.*
 Jane Bursle—UNRELATED: Employment: Royal Brisbane and Women's Hospital. Stephen E. Rose—RELATED: Grant: Cerebral Palsy Alliance Research Foundation (IRG1413).
 * Paul B. Colditz—RELATED: Grant: National Health and Medical Research Council Project Grant, Comments: APPI084032*. Roslyn N. Boyd—RELATED: Grant: Financial Markets for Children, Comments: competitive funding for MRIs and Research Nurse.*
 *Money paid to the institution.

REFERENCES

- Woodward LJ, Anderson PJ, Austin NC, et al. Neonatal MRI to predict neurodevelopmental outcomes in preterm infants. *N Engl J Med* 2006;355:685–94 CrossRef Medline
- Woodward LJ, Clark CA, Bora S, et al. Neonatal white matter abnormalities an important predictor of neurocognitive outcome for very preterm children. *PLoS One* 2012;7:e51879 CrossRef Medline
- Kidokoro H, Anderson PJ, Doyle LW, et al. Brain injury and altered brain growth in preterm infants: predictors and prognosis. *Pediatrics* 2014;134:e444–453 CrossRef Medline
- Spittle AJ, Boyd RN, Inder TE, et al. Predicting motor development in very preterm infants at 12 months' corrected age: the role of qualitative magnetic resonance imaging and general movements assessments. *Pediatrics* 2009;123:512–17 CrossRef Medline
- Spittle AJ, Cheong J, Doyle LW, et al. Neonatal white matter abnormality predicts childhood motor impairment in very preterm children. *Dev Med Child Neurol* 2011;53:1000–06 CrossRef Medline
- Volpe JJ. The encephalopathy of prematurity—brain injury and impaired brain development inextricably intertwined. *Semin Pediatr Neurol* 2009;16:167–78 CrossRef Medline
- Miller SP, Ferriero DM, Leonard C, et al. Early brain injury in premature newborns detected with magnetic resonance imaging is associated with adverse early neurodevelopmental outcome. *J Pediatr* 2005;147:609–16 CrossRef Medline
- Inder TE, Wells SJ, Mogridge NB, et al. Defining the nature of the cerebral abnormalities in the premature infant: a qualitative magnetic resonance imaging study. *J Pediatr* 2003;143:171–79 CrossRef Medline
- Sie LT, Hart AA, van Hof J, et al. Predictive value of neonatal MRI with respect to late MRI findings and clinical outcome: a study in infants with periventricular densities on neonatal ultrasound. *Neuropediatrics* 2005;36:78–89 CrossRef Medline
- Spittle AJ, Brown NC, Doyle LW, et al. Quality of general movements is related to white matter pathology in very preterm infants. *Pediatrics* 2008;121:e1184–1189 CrossRef Medline
- Peyton C, Yang E, Kocherginsky M, et al. Relationship between white matter pathology and performance on the General Movement Assessment and the Test of Infant Motor Performance in very preterm infants. *Early Hum Dev* 2016;95:23–27 CrossRef Medline
- Brown NC, Inder TE, Bear MJ, et al. Neurobehavior at term and white and gray matter abnormalities in very preterm infants. *J Pediatr* 2009;155:32–38, 38.e1 CrossRef Medline
- Pineda RG, Neil J, Dierker D, et al. Alterations in brain structure and neurodevelopmental outcome in preterm infants hospitalized in different neonatal intensive care unit environments. *J Pediatr* 2014;164:52–60.e2 CrossRef Medline
- Iwata S, Nakamura T, Hizume E, et al. Qualitative brain MRI at term and cognitive outcomes at 9 years after very preterm birth. *Pediatrics* 2012;129:e1138–47 CrossRef Medline
- Hintz SR, Barnes PD, Bulas D, et al; SUPPORT Study Group of the Eunice Kennedy Shriver National Institute of Child Health and Human Development Neonatal Research Network. Neuroimaging and neurodevelopmental outcome in extremely preterm infants. *Pediatrics* 2015;135:e32–42 CrossRef Medline
- Skjold B, Vollmer B, Bohm B, et al. Neonatal magnetic resonance imaging and outcome at age 30 months in extremely preterm infants. *J Pediatr* 2012;160:559–66.e551 CrossRef Medline
- Nguyen The Tich S, Anderson PJ, Shimony JS, et al. A novel quantitative simple brain metric using MR imaging for preterm infants. *AJNR Am J Neuroradiol* 2009;30:125–31 Medline
- Spittle AJ, Doyle LW, Anderson PJ, et al. Reduced cerebellar diameter in very preterm infants with abnormal general movements. *Early Hum Dev* 2010;86:1–5 CrossRef Medline
- Melbourne L, Murnick J, Chang T, et al. Regional brain biometrics at term-equivalent age and developmental outcome in extremely low-birth-weight infants. *Am J Perinatol* 2015;32:1177–84 CrossRef Medline
- Park H, Yoon H-K, Han S, et al. Brain MRI measurements at a term-equivalent age and their relationship to neurodevelopmental outcomes. *AJNR Am J Neuroradiol* 2014;35:599–603 CrossRef Medline
- Tich SN, Anderson PJ, Hunt RW, et al. Neurodevelopmental and perinatal correlates of simple brain metrics in very preterm infants. *Arch Pediatr Adolesc Med* 2011;165:216–22 CrossRef Medline
- Kidokoro H, Neil JJ, Inder TE. New MR imaging assessment tool to define brain abnormalities in very preterm infants at term. *AJNR Am J Neuroradiol* 2013;34:2208–14 CrossRef Medline
- Brouwer MJ, van Kooij BJ, van Haastert IC, et al. Sequential cranial ultrasound and cerebellar diffusion weighted imaging contribute to the early prognosis of neurodevelopmental outcome in preterm infants. *PLoS One* 2014;9:e109556 CrossRef Medline
- Murray AL, Scratch SE, Thompson DK, et al. Neonatal brain pathology predicts adverse attention and processing speed outcomes in very preterm and/or very low birth weight children. *Neuropsychology* 2014;28:552–62 CrossRef Medline
- Omizzolo C, Scratch SE, Stargatt R, et al. Neonatal brain abnormalities and memory and learning outcomes at 7 years in children born very preterm. *Memory* 2014;22:605–15 CrossRef Medline
- George JM, Boyd RN, Colditz PB, et al. PPREMO: a prospective cohort study of preterm infant brain structure and function to predict neurodevelopmental outcome. *BMC Pediatr* 2015;15:123 CrossRef Medline
- Walsh JM, Doyle LW, Anderson PJ, et al. Moderate and late preterm birth: effect on brain size and maturation at term-equivalent age. *Radiology* 2014;273:232–40 CrossRef Medline
- Olsen JE, Brown NC, Eeles AL, et al. Early general movements and brain magnetic resonance imaging at term-equivalent age in infants born <30 weeks' gestation. *Early Hum Dev* 2016;101:63–68 CrossRef Medline
- Martin JA, Osterman MJ, Kirmeyer SE, et al. Measuring gestational age in vital statistics data: transitioning to the obstetric estimate. *Natl Vital Stat Rep* 2015;64:1–20 Medline
- Bayley N. *Bayley Scales of Infant and Toddler Development*. 3rd ed. San Antonio: Harcourt Assessment; 2006
- Burns YR, Ensby RM, Norrie MA. The Neuro-Sensory Motor Developmental Assessment, Part I: development and administration of the test. *Aust J Physiother* 1989;35:141–49 CrossRef Medline
- Burns YR, Ensby RM, Norrie MA. The Neuro Sensory Motor Developmental Assessment, Part II: predictive and concurrent validity. *Aust J Physiother* 1989;35:151–57 CrossRef Medline
- Burns Y, O'Callaghan M, McDonnell B, et al. Movement and motor development in ELBW infants at 1 year is related to cognitive and motor abilities at 4 years. *Early Hum Dev* 2004;80:19–29 CrossRef Medline
- Spittle AJ, Lee KJ, Spencer-Smith M, et al. Accuracy of two motor assessments during the first year of life in preterm infants for predicting motor outcome at preschool age. *PLoS One* 2015;10:e0125854 CrossRef Medline
- MacDonald J, Burns Y. Performance on the NSMDA during the first

- and second year of life to predict functional ability at the age of 4 in children with cerebral palsy. *Hong Kong Physiotherapy J* 2005;23: 40–45 [CrossRef](#)
36. Hack M, Breslau N, Aram D, et al. The effect of very low birth weight and social risk on neurocognitive abilities at school age. *J Dev Behav Pediatr* 1992;13:412–20 [Medline](#)
 37. Roberts G, Howard K, Spittle AJ, et al. Rates of early intervention services in very preterm children with developmental disabilities at age 2 years. *J Paediatr Child Health* 2008;44:276–80 [CrossRef Medline](#)
 38. Treyvaud K, Ure A, Doyle LW, et al. Psychiatric outcomes at age seven for very preterm children: rates and predictors. *J Child Psychol Psychiatry* 2013;54:772–79 [CrossRef Medline](#)
 39. Solaski M, Majnemer A, Oskoui M. Contribution of socio-economic status on the prevalence of cerebral palsy: a systematic search and review. *Dev Med Child Neurol* 2014;56:1043–51 [CrossRef Medline](#)
 40. Ward K. Perceived needs of parents of critically ill infants in a neonatal intensive care unit (NICU). *Pediatr Nurs* 2001;27:281–86 [Medline](#)
 41. Pearce R, Baardsnes J. Term MRI for small preterm babies: do parents really want to know and why has nobody asked them? *Acta Paediatr* 2012;101:1013–15 [CrossRef Medline](#)
 42. Janvier A, Barrington K. Trying to predict the future of ex-preterm infants: who benefits from a brain MRI at term? *Acta Paediatr* 2012; 101:1016–17 [CrossRef Medline](#)
 43. Skiöld B1, Eriksson C, Eliasson AC, et al. General movements and magnetic resonance imaging in the prediction of neuromotor outcome in children born extremely preterm. *Early Hum Dev* 2013;89: 467–72 [CrossRef Medline](#)
 44. Bosanquet M, Copeland L, Ware R, et al. A systematic review of tests to predict cerebral palsy in young children. *Dev Med Child Neurol* 2013;55:418–26 [CrossRef Medline](#)
 45. Setänen S, Lahti K, Lehtonen L, et al. Neurological examination combined with brain MRI or cranial US improves prediction of neurological outcome in preterm infants. *Early Hum Dev* 2014;90: 851–56 [CrossRef Medline](#)

The authors of “Validation of an MRI Brain Injury and Growth Scoring System in Very Preterm Infants Scanned at 29- to 35-Week Postmenstrual Age” (*AJNR Am J Neuroradiol* 2017;38:1435–42, <https://doi.org/10.3174/ajnr.A5191>) wish to clarify for the reader that the image in On-line Fig 2 shows bilateral connatal cysts. The figure, along with its amended legend, is displayed below.

<http://dx.doi.org/10.3174/ajnr.A5448>



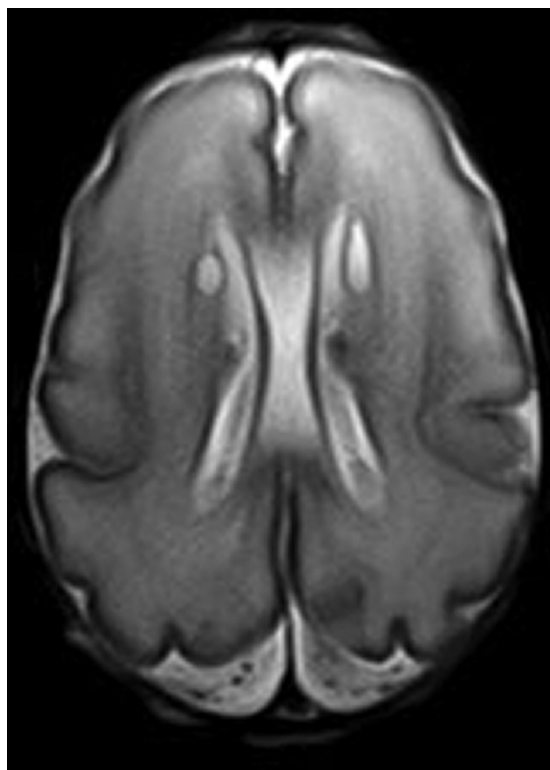

ON-LINE FIG 2. Bilateral connatal cysts, classified as cerebral WM, cystic lesion, focal bilateral, score 2 (axial T2).