



Get Clarity On Generics

Cost-Effective CT & MRI Contrast Agents



FRESENIUS
KABI

WATCH VIDEO

AJNR

In Vivo Correlation of Tumor Blood Volume and Permeability with Histologic and Molecular Angiogenic Markers in Gliomas

R. Jain, J. Gutierrez, J. Narang, L. Scarpace, L.R. Schultz, N. Lemke, S.C. Patel, T. Mikkelsen and J.P. Rock

This information is current as of August 11, 2025.

AJNR Am J Neuroradiol 2011, 32 (2) 388-394

doi: <https://doi.org/10.3174/ajnr.A2280>

<http://www.ajnr.org/content/32/2/388>

ORIGINAL
RESEARCH

R. Jain
J. Gutierrez
J. Narang
L. Scarpace
L.R. Schultz
N. Lemke
S.C. Patel
T. Mikkelsen
J.P. Rock



In Vivo Correlation of Tumor Blood Volume and Permeability with Histologic and Molecular Angiogenic Markers in Gliomas

BACKGROUND AND PURPOSE: Tumor angiogenesis is very heterogeneous and in vivo correlation of perfusion imaging parameters with angiogenic markers can help in better understanding the role of perfusion imaging as an imaging biomarker. The purpose of this study was to correlate PCT parameters such as CBV and PS with histologic and molecular angiogenic markers in gliomas.

MATERIALS AND METHODS: Thirty-six image-guided biopsy specimens in 23 patients with treatment-naive gliomas underwent PCT examinations. We correlated MVD, MVCP, VEGFR-2 expression, tumor cellularity, and WHO grade of the image-guided biopsy specimens with the PCT parameters. Histologic sections were stained with hematoxylin-eosin, CD34, and VEGFR-2 and examined under a light microscope. These histologic and molecular angiogenic markers were correlated with perfusion parameters of the region of interest corresponding to the biopsy specimen. Pearson correlation coefficients and multiple regression analyses by using clustering methods were performed to assess these correlations.

RESULTS: CBV showed a significant positive correlation with MVD ($r = 0.596$, $P < .001$), whereas PS showed a significant positive correlation with MVCP ($r = 0.546$, $P = .001$). Both CBV ($r = 0.373$, $P = .031$) and PS ($r = 0.452$, $P = .039$) also showed a significant correlation with WHO grade. VEGFR-2 positive specimens showed higher PS and CBV; however, neither was statistically significant at the .05 level.

CONCLUSIONS: CBV showed a significant positive correlation with MVD, whereas PS showed a significant positive correlation with MVCP, suggesting that these 2 perfusion parameters represent different aspects of tumor vessels; hence, in vivo evaluation of these could be important in a better understanding of tumor angiogenesis.

ABBREVIATIONS: CBF = cerebral blood flow; CBV = cerebral blood volume; Flk-1 = fetal liver kinase-1; Flk-2 = fetal liver kinase-2; HIPAA = Health Insurance Portability and Accountability Act; K^{trans} = volume transfer coefficient; MVCP = microvascular cellular proliferation; MVD = microvascular density; MTT = mean transit time; PCT = perfusion CT; PS = permeability surface area product; rCBV = relative CBV; SE = standard error; TVA = total microvascular area; VEGF = vascular endothelial growth factor; VEGFR-2 = vascular endothelial growth factor receptor-2; WHO = World Health Organization

Tumor angiogenesis is the biologic process by which new capillaries are formed from pre-existing vessels; it is a critical process for adequate tumor tissue oxygenation and nutritional supply and also tumor invasion and metastasis.^{1,2} Histologic methods to evaluate angiogenesis include both quantitative and qualitative assessment of the tumor vessels, mostly based on MVD, TVA, and MVCP as well as VEGF expression. MVD has been used in quantifying tumor angiogenesis and also has been found to be an important independent prognostic indicator for survival in several human cancers.^{3,4} Similarly, MVCP^{5,6} and VEGF expression⁷⁻⁹ have been

shown to correlate with tumor grade, aggressiveness, metastatic potential, and, hence, patient prognosis.

Postsurgery histologic analysis of the resected specimen is usually limited to parts of the tumor, with the aim of obtaining a diagnosis of the highest grade of the tumor, whereas an in vivo technique assessing the tumor angiogenesis may provide similar information about the whole tumor. More important, an in vivo assessment can be repeated, and this could be particularly useful in considering the evolving nature of the tumors as well as in helping monitor treatment response. However, most of the clinically available in vivo imaging techniques are limited, due to the resolution of the techniques and the complexity of the tumor microvasculature. Brain tumor perfusion imaging by using MR imaging¹⁰⁻¹⁴ and PCT^{15,16} techniques can provide an insight into the tumor vasculature and angiogenesis. Tumor blood volume and permeability are the 2 important vascular parameters that have been shown to correlate with glioma grade, prognosis, and histologic angiogenesis markers. However, no correlation with image-guided biopsy specimens has been performed to establish a histologic basis for the individual vascular parameters by using a single perfusion experiment. Both of these vascular parameters probably represent different aspects of

Received May 27, 2010; accepted after revision June 27.

From the Division of Neuroradiology, Department of Radiology (R.J., J.N., S.C.P.), Department of Neurosurgery (R.J., J.P.R., L.S., N.L., T.M.), Department of Biostatistics and Research Epidemiology (L.R.S.), and Department of Pathology (J.G.), Henry Ford Health System, Detroit, Michigan.

This project was supported by first author's (R.J.) GE-AUR Radiology Research Academic Fellowship grant.

Please address correspondence to: Rajan Jain, MD, Division of Neuroradiology, Department of Radiology and Neurosurgery, Henry Ford Health System, 2799 West Grand Blvd, Detroit MI 48202; e-mail: rajanj@rad.hfh.edu

Indicates article with supplemental on-line table.

DOI 10.3174/ajnr.A2280

tumor angiogenesis, because different regions within a heterogeneous glioma may have discordant levels of blood volume and permeability.

PCT can assess tumor blood volume and permeability with 1 single acquisition and, hence, could potentially help with in vivo evaluation of the heterogeneity of tumor angiogenesis. The purpose of our study was to correlate tumor blood volume and permeability obtained by using PCT of gliomas with histologic and molecular angiogenic markers. We obtained image-guided biopsy specimens and correlated CBV and PS with MVD, MVCP, VEGFR-2 expression, and WHO grade obtained from the biopsy specimen. Our hypothesis was that CBV would correlate better with MVD and indicate a more mature tumor vasculature, whereas PS would correlate better with MVCP and VEGFR-2 expression and hence indicate more immature and leaky tumor vasculature.

Materials and Methods

Study Population

The HIPAA-compliant study was approved by the institutional review board. A total of 43 patients with previously untreated gliomas underwent preoperative PCT for this study. However, only 23 patients (14 men and 9 women with an age range from 21 to 68 years; mean age, 44 years) who underwent preoperative PCT and image-guided biopsies (performed within 12–72 hours of PCT) were included in this prospective analysis. A total of 36 biopsy specimens obtained from 23 patients (1 specimen each from 12 patients, 2 specimens from 9 patients, and 3 specimens from 2 patients) underwent detailed histopathologic examination and were correlated with PCT perfusion parameters. Six of these 23 patients had oligodendrogliomas (grade II = 4, grade III = 2), whereas the remaining 17 were diagnosed with astrocytic gliomas (grade I = 1, grade II = 4, grade III = 2, grade IV = 10) as the final histologic WHO grade. Another 20 patients underwent PCT examination but were not included in the present analysis due to multiple factors. In 9 patients (all with high-grade gliomas), biopsy specimens could not be obtained due to marked brain shift and edema and poor coregistration after craniotomy. Four patients were excluded because of failure/poor coregistration of the image-guided surgical navigation system at the time of surgery. The remaining 7 patients were excluded because of either a very small biopsy specimen ($n = 5$, all cases with stereotactic biopsy procedures) or a diagnosis other than a glioma ($n = 2$ metastases).

PCT Technique

Perfusion studies were performed by using 64-section (VCT; GE Healthcare, Milwaukee, Wisconsin) multidetector row CT scanners in all the patients. A noncontrast CT head study was performed to localize the region of interest before obtaining a perfusion scan. For the perfusion scan, 50 mL of nonionic contrast (ioversol, Optiray, 350 mg/mL; Mallinckrodt, St. Louis, Missouri) was injected at a rate of 4 mL/s through a 20-ga intravenous line by using an automatic power injector. At 5 seconds into the injection, a cine (continuous) scan was initiated with the following technique: 80 kV(peak), 120 mA, and 1 second per rotation for a duration of 50 seconds. After the initial 50-second cine scan, 8 more axial images were acquired, 1 image every 15 seconds for an additional 2 minutes, thus giving a total acquisition time of 199 seconds.¹⁶ Eight 5-mm-thick axial sections were acquired, resulting in a total coverage area of 4 cm. PCT studies were performed with the same FOV (24 cm) and the same plane of axial imaging as the

preoperative MR imaging studies to make sure that both the studies matched well.

Image-Guided Biopsy

At the time of surgery, MR image—guided biopsy specimens were obtained from each patient. Before obtaining the biopsy specimen, we saved a multiplanar MR image of the origin of the biopsy by using the surgical navigation system, which was correlated with PCT maps. Each tissue sample was obtained by using small surgical forceps or stereotactic core biopsy needles and labeled. Biopsy samples were fixed in formalin after removal and were submitted for routine hematoxylin-eosin, CD34-related antigen staining in all specimens, and VEGFR-2 antibody staining in 26 specimens (17 patients). Twenty-four biopsy specimens (13 patients) were obtained by using an open surgical procedure and craniotomy performed for tumor debulking, but before starting any significant dissection or resection to obtain good correlation with the biopsy site; 12 specimens (10 patients) were obtained by using stereotactic brain biopsy procedures. The volume of the biopsy specimens ranged from 0.5–1.5 mL (stereotactic biopsy needle, 0.57 mL/core) to 1.0–1.5 mL for the ones obtained with surgical forceps (depth of the forceps cup, 7 mm; volume, 1.46 mL). The first author (R.J.) was always present at the time of registration of the surgical navigation system before starting the surgery and at the time of obtaining a biopsy, to make sure the biopsy sites were properly matched and recorded.

PCT Map Analysis

Perfusion maps of CBV, CBF, MTT, and PS were generated at an Advantage Windows workstation by using PCT 3.0 software (GE Healthcare) and a 2-compartment model in all patients by a neuro-radiologist (R.J.) with at least 9 years' experience. We used the superior sagittal sinus as the venous output function in all patients and the artery with the greatest peak and slope on time-attenuation curves as the arterial input function. A region of interest was drawn within the confines of a large vessel, and the automatic function of the software picked the pixels with the greatest peak and slope on the time-attenuation curve for analysis. Multiplanar MR images used for image-guided biopsy samples were matched with the corresponding perfusion CT maps by visual inspection in consensus by 2 authors (R.J., J.N.), and a small single region of interest (5–20 mm²) for each biopsy site was drawn manually to match the site and size/volume of the biopsy specimen. CBV, PS, CBF, and MTT values obtained from the perfusion maps were used for final analysis and correlated with the histologic assessment.

Neuropathologic Analysis

All biopsy specimens were examined using a light microscope by a neuropathologist (J.G., with >20 years' experience) who was blinded to the imaging results. Formalin-fixed paraffin-embedded samples were cut and placed on charged slides. Sections for VEGFR-2/Flk-1 (Santa Cruz Biotechnology, Santa Cruz, California) were heated in a citrate buffer, pH 6.0, for antigen retrieval. Sections for CD34 (Thermo-Lab Vision, Fremont, California) needed no antigen retrieval. All other reagents were from Biocare Medical (Concord, California). Sections for VEGFR-2/Flk-1 and CD34 were incubated for 30 minutes in 1:1500 and 1:400, respectively. Visualization was with a streptavidin-biotin-horseradish peroxidase system and diaminobenzidine as a chromogen. Sections were counterstained in hematoxylin.

Tissue sections were analyzed for tumor MVD, MVCP, tumor

grading based on the WHO grading, and tumor cellularity as described below.

Each specimen was also stained with CD34-related antigen to highlight the blood vessels for evaluating MVD. Microvessels that were included for counting were capillaries and small venules within the tumor; extratumoral leptomeningeal blood vessels were excluded. Although the tumors were heterogeneous in the MVD, areas of highest vascularization could be found by scanning the tumor sections at low magnification. For each tumor section, 2–4 areas with the highest concentration of microvessels (hot spots) were identified at $\times 20$ magnification. MVD was determined by counting the total number of stained vessel walls. Criteria for counting a vessel were those established by Weidner.¹⁷ The areas of highest vascularization were graded on a scale of 1–3 (grade 1, <60 vessels/original magnification $\times 20$; grade 2, 60 – 120 vessels/original magnification $\times 20$; grade 3, >120 vessels/original magnification $\times 20$).

MVCP was graded into 4 categories based on the degree of hyperplasia of cells in the microvascular walls on the hematoxylin-eosin-stained slides: 0 = no microvascular cellular proliferation, 1 = mild proliferation and hyperplasia of cells in the vessel wall with <2 continuous layers of hypertrophic cells around the vessel lumen; 2 = moderate proliferation and hyperplasia of cells in the vessel wall with ≥ 2 continuous layers of hypertrophic cells around the vessel lumen; 3 = glomeruloid/marked proliferation, hyperplasia, and hypertrophy of cells in the vessel wall with formation of glomerulus-like structures containing ≥ 3 vessel lumina.

For tumor cellularity, we used the following grading system: 0 = normal brain parenchyma, 1 = slight cellularity, 2 = mild cellularity, 3 = moderate cellularity, 4 = heavy cellularity.

VEGFR-2/Flk-1 staining was also performed for 26 specimens (17 patients). VEGFR-2 immunoreactivity was classified as positive or negative on the basis of the staining of endothelial cells of tumor blood vessels.

Statistical Analysis

To assess the association between histopathology measurements of MVD, MVCP, tumor cellularity, and WHO grade and PCT parameters of CBV, CBF, MTT, and PS, we computed Pearson correlation coefficients. The P values for these correlation coefficients were computed by using clustering methods that take into account the possibility of multiple biopsies from the same patient. Clustering methods were also used to do the multiple regression analyses. In these models, the PCT parameters of CBV and PS were considered simultaneously as the predictors for the histopathology measurements, with partial correlation coefficients for CBV and PS being computed from these results. Because of the high correlation between CBV and CBF, only CBV was considered in the multiple regression analyses. The results were similar if CBF and PS were considered. To reduce variability, we used log transformations for the PCT parameters. P values $< .05$ were considered statistically significant, and no adjustments were made for multiple comparisons. All statistical analyses were performed by using SAS, Version 9.2 (SAS Institute, Cary, North Carolina).

Results

Of these 36 biopsy specimens, 14 were diagnosed as high-grade gliomas (WHO grade III, $n = 5$; grade IV, $n = 9$), and 21 biopsy specimens were diagnosed as low-grade (WHO grade II, $n = 20$; grade I, $n = 1$). One biopsy specimen could not be graded.

Absolute values of CBV, PS, CBF, and MTT obtained from

Table 1: Associations between histopathology and PCT parameters

Histopathology Parameter	PCT Parameter	Correlation Coefficient	P Value ^a
MVCP	CBV	0.414	.095
	CBF	0.477	.051
	MTT	−0.170	.392
	PS	0.647	.001 ^b
MVD	CBV	0.649	.002 ^b
	CBF	0.527	.016 ^b
	MTT	−0.233	.227
	PS	0.332	.073
Tumor cellularity	CBV	0.482	.012 ^b
	CBF	0.498	.014 ^b
	MTT	−0.110	.572
	PS	0.409	.016 ^b
WHO grade	CBV	0.623	.008 ^b
	CBF	0.672	.002 ^b
	MTT	−0.291	.142
	PS	0.659	$<.001$ ^b

^a P value from clustering methods, which take into account multiple samples from the same patient.

^b Statistically significant.

the regions corresponding to the image-guided biopsies with histologic assessment of biopsy specimens are given in the Online Table.

MVD versus Perfusion Parameters

MVD was positively correlated with CBV ($r = 0.649$, $P = .002$), CBF ($r = 0.527$, $P = .016$), and PS ($r = 0.332$, $P = .073$), with only CBV and CBF being significant (Table 1). These results were also seen in the multiple regression analysis, with CBV being significant ($r = 0.596$, $P < .001$), but not PS ($r = -0.101$, $P = .394$).

MVCP versus Perfusion Parameters

As with MVD, MVCP was positively correlated with CBV ($r = 0.414$, $P = .095$), CBF ($r = 0.477$, $P = .051$), and PS ($r = 0.647$, $P = .001$) (Table 1). However, only the correlation with PS was significant. Multiple regression analysis confirmed these findings, with PS being statistically significant ($r = 0.546$, $P = .001$), but not CBV ($r = 0.037$, $P = .846$).

Tumor Cellularity and WHO Grade versus Perfusion Parameters

Our results showed a positive correlation of tumor cellularity with CBV ($r = 0.482$, $P = .012$), CBF ($r = 0.498$, $P = .014$), and PS ($r = 0.409$, $P = .016$) (Table 1). In the multiple regression analysis, only the association with CBV was significant ($r = 0.323$, $P = .048$). After adjusting for CBV, the association with PS was no longer significant ($r = 0.168$, $P = .247$). Similar individual results were noted for WHO grade (Table 1). However, in the multiple regression analysis, the associations of WHO grade with both CBV ($r = 0.373$, $P = .031$) and PS ($r = 0.452$, $P = .039$) remained significant. Low-grade (Figs 1 and 2) specimens showed lower CBV (1.15 ± 0.14 mL/100 g) and lower PS values (0.65 ± 0.13 mL/100 g/min) compared with high-grade (Figs 2 and 3) specimens (CBV, 3.53 ± 0.94 mL/100 g; PS, 3.85 ± 1.18 mL/100 g/min).

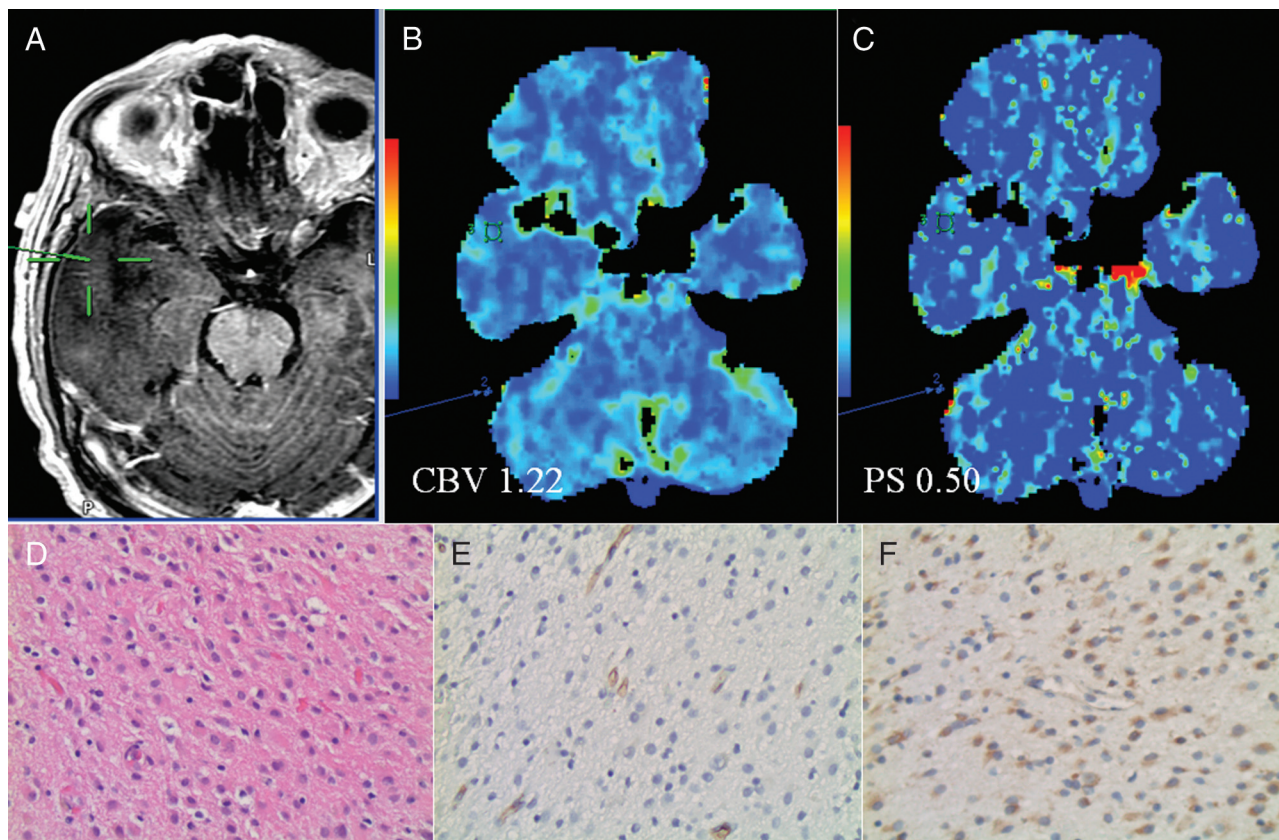

Fig 1. A, Postcontrast T1-weighted MR image shows a biopsy site from a nonenhancing WHO grade II glioma. CBV (B) and PS maps (C) with regions of interest corresponding to the biopsy site show low CBV and PS. Hematoxylin-eosin (original magnification, $\times 20$) (D), CD34 (E), and VEGFR-2 (F) stains show moderate cellularity (score 2), low MVD (score 1; 55 vessels/original magnification, $\times 20$), MVCP (score 0), and negative VEGFR-2 immunoreactivity of the endothelial cells.

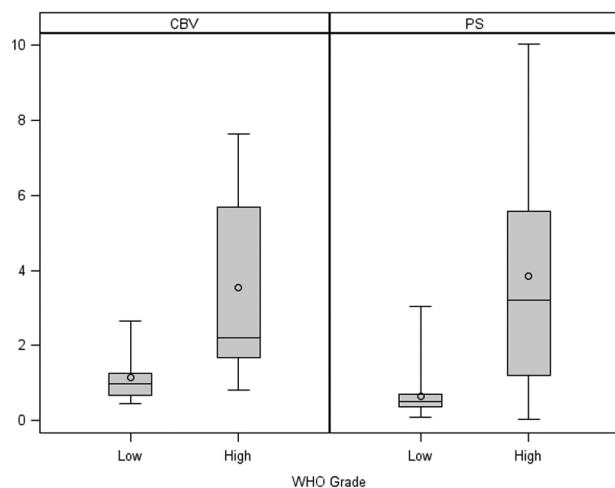

Fig 2. Box-and-whisker chart shows CBV and PS comparison of low- and high-grade glioma specimens.

VEGFR-2 Expression versus Perfusion Parameters

VEGFR-2-positive specimens ($n = 17$) showed higher PS, CBV, and CBF and lower MTT compared VEGFR-2-negative specimens ($n = 9$) (Fig 4); however, none of these were statistically significant, though PS values showed a slight positive trend (Table 2). All 7 (100%) grade IV specimens and only 1 (33%) grade III specimen showed VEGFR-2 positivity, whereas 8 of 14 (57%) grade II specimens showed VEGFR-2 positivity.

Discussion

Tumor Angiogenesis, Morphology of Angiogenesis, and Its Importance

Tumor angiogenesis is a complex multistep process and is characterized morphologically by an increase in the number of blood vessels, endothelial cell proliferation, and development of abnormal tumor vessels. Histologic criteria used by WHO for glioma grading include tumor cellularity, cellular pleomorphism, mitosis, necrosis, and endothelial hyperplasia.^{18,19} Morphologic assessment of angiogenesis does not form the basis of histologic glioma grading under the present WHO classification. However, the degree of angiogenesis is critical in assessing tumor grade, predicting tumor progression and recurrence, and hence patient prognosis.²⁰⁻²³ Various quantitative histologic markers such as MVD, TVA, and MVCP have been found to correlate with patient survival.^{8,20-23} Apart from these quantitative measures, qualitative assessment of the morphology of angiogenesis based on angiogenic patterns has also been performed to evaluate the tumor angiogenesis.

The association between MVD and tumor aggressiveness can be explained by the following: 1) Solid tumors are composed of 2 interdependent components, which include the malignant cells and the stroma that they induce, and MVD could be a measure of the success of a tumor in forming this stromal component. 2) Endothelial cells in this stromal component stimulate the growth of tumor cells; thus, the more intratumoral vessels there are, the more endothelial cells and

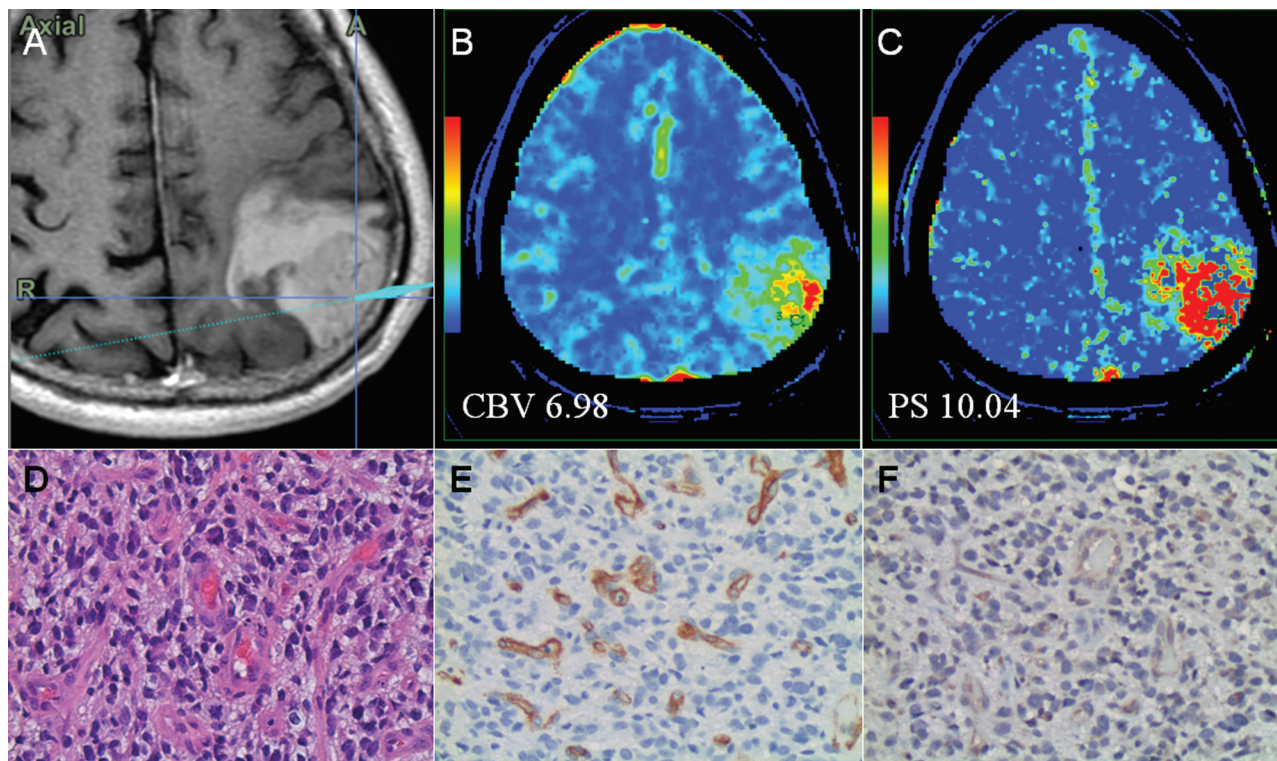

Fig 3. A, Postcontrast T1-weighted MR image shows a biopsy site from a WHO grade IV glioma. CBV (B) and PS (C) maps with regions of interest corresponding to the biopsy site show very high CBV and PS. Hematoxylin-eosin, original magnification $\times 20$ (D), CD34 (E), and VEGFR-2 (F) stains show high cellularity (score 3), high MVD (score 3, 263 vessels/original magnification $\times 20$), MVCP (score 2), and VEGFR-2 staining of the endothelial cells in the vessel lumen.

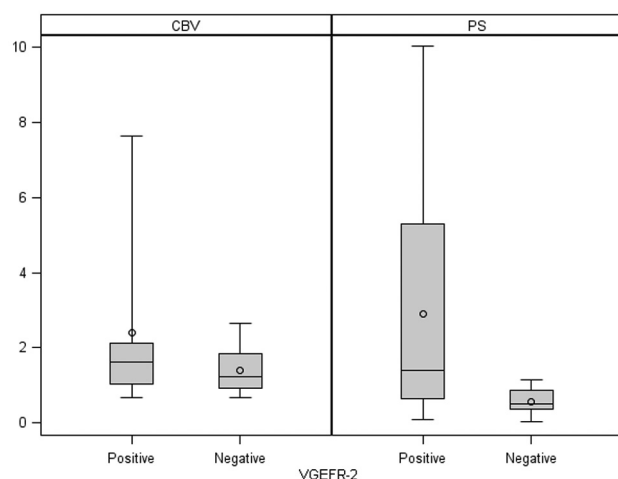

Fig 4. Box-and-whisker chart shows CBV and PS comparison of VEGFR-2-positive and -negative glioma specimens.

PCT Parameter	VEGFR-2-Positive (mean $\pm$ SE)	VEGFR-2-Negative (mean $\pm$ SE)	P Value
CBV (mL/100 g)	2.39 $\pm$ 0.94	1.39 $\pm$ 0.22	.316
CBF (mL/100 g/min)	70.69 $\pm$ 34.99	26.17 $\pm$ 5.25	.197
MTT (second)	3.86 $\pm$ 0.75	5.19 $\pm$ 1.11	.402
PS (mL/100 g/min)	2.90 $\pm$ 1.22	0.56 $\pm$ 0.12	.071

paracrine growth stimulation will occur. 3) Intratumoral MVD is a direct measure of the vascular window through which tumor cells pass to spread to distant sites.²³ Tumoral

MVD, however, does not distinguish new blood vessels from the native ones, does not mark actively proliferating endothelial cells, and does not correlate with the degree of endothelial cell proliferation. However, these do not seem to diminish the clinical value of this measure.

“MVCP” is defined as hyperplasia of cells in the wall of capillaries, small arterioles, and small veins and is a well-known feature of high-grade gliomas, especially glioblastomas. MVCP in glial tumors has been attributed to exuberant proliferation of endothelial cells; however, the precise origin and composition of the cellular components contributing to MVCP remain unclear. A marked form of MVCP is glomeruloid proliferation, which represents an accelerated form of angiogenesis with a dysfunctional and abortive type of proliferation and is mostly seen in high-grade neoplasms like glioblastoma multiforme.⁸ It has been hypothesized that brain microenvironment allows endothelial sprouts to proliferate but does not foster their directional migration, resulting in a glomeruloid pattern in glioblastomas.^{8,24}

Various angiogenic factors have been described in brain tumors, of which VEGF has a major role in the induction of tumor angiogenesis.²⁵⁻²⁷ In the short term, VEGF acts directly on local capillaries to increase endothelial permeability to plasma macromolecules with a potency of approximately 50,000 times that of histamine,²⁸ whereas in the long term, it has been shown to stimulate endothelial cell mitosis to develop a new vascular infrastructure to bring in the nourishment to the tumor cells.^{29,30} Expression of VEGF and its receptors correlates to the degree of tumor vascularization and has been proposed as a prognostic factor for assessing patient survival.⁹

VEGFR-1/Flk-1 and VEGFR-2/Flk-2 are high-affinity cognate VEGF endothelial receptors, and both have been shown to be important regulatory factors for vasculogenesis and physiologic angiogenesis.³¹ However, interaction of VEGF with VEGFR-2/Flk-1 is thought to be more important for tumor angiogenesis because it is essential for induction of the full spectrum of VEGF functions.³²

Correlation of Histologic Angiogenesis Markers with Perfusion Parameters

Tumors larger than 1–2 mm³ cannot grow by relying on passive transport of nutrients and oxygen. Further growth is supported by angiogenesis promoted by proangiogenic factors; the most important among those is VEGF. VEGF initially leads to formation of immature and leaky blood vessels, which result in increased permeability, leading to extravasation of plasma, plasma proteins, and deposition of proangiogenic matrix proteins. Later as these pericyte-poor new vessels called “mother” vessels enlarge and give rise to “daughter” vessels through a complex series of endothelial rearrangements, MVD and TVA increase with continued increase in permeability. Finally with vessel maturation, the total number and area of blood vessels continue to increase more than the vessel leakiness.

The information provided by CBV and PS is probably complementary, with CBV revealing information about the amount of total vessels in that part of the tumor, whereas PS provides information about the degree of abnormality of the blood-brain barrier, which in turn could potentially correlate with proangiogenic cytokine activity⁸ within the tumor. rCBV and K^{trans} measurements have been correlated with glioma grade in the past by using dynamic susceptibility contrast-enhanced MR imaging. In that study, rCBV showed a stronger correlation with glioma grade than K^{trans} and rCBV, and K^{trans} showed a weak positive correlation, suggesting that these parameters probably represent different aspects of tumor vasculature.³³ Similarly, another study showed that CBV relates to histologic grade but does not provide any independent prognostic information over and above that provided by grade, whereas the authors showed an unexpected and counterintuitive direct relationship between K^{trans} and the length of survival in high-grade gliomas.³⁴ However in this study, high-grade gliomas with higher K^{trans} showed better survival, which could not be clearly explained by the authors.³⁴ Hence, it becomes important to understand the histologic basis for tumor blood volume and permeability, to better understand their impact on patient survival.

In vivo measurement of CBV has been shown to be a good surrogate marker for MVD and has shown good correlation with both grade and prognosis in various tumors.^{10,12,14} The present study also showed a strong correlation of MVD with CBV and not with PS. However, MVD measurements do not differentiate neovessels from native vessels; hence, CBV estimates, even though an indicator of total vascularity, may not be a true indicator of angiogenesis. CBV measurements have also been shown to correlate with VEGF expression in nonenhancing gliomas.³⁵ However, this study never included any measures of vascular permeability; hence, we question whether CBV correlation with VEGF was confounded. In the

present study, VEGFR-2 expression showed a better correlation with PS than with CBV (Table 2), even though it was not statistically significant, suggesting that a bigger sample size might enhance this difference.

Similarly, measurement of tumor permeability has also shown a relationship to glioma grading^{13,16} as well as to tumor aggressiveness³⁶ and patient survival.³⁴ However, direct in vivo correlation of PS estimates with molecular angiogenic markers has not been obtained in the past in human subjects. Tumor vascular permeability has been shown to correlate with VEGF, VEGFR-2 expression, and tumor growth in a breast cancer tumor model in rats.³⁷ In the present study, MVCP showed a statistically significant correlation with PS and not with CBV, suggesting that MVCP is associated with leakier tumor vessels and regions of increased PS within a heterogeneous tumor might indicate more immature vasculature, whereas higher CBV regions might indicate hyperperfusion and more mature vasculature. In the present study, even though correlation of PS with VEGFR-2 expression did not reach statistical significance but showed a positive trend, the correlation suggested that regions with higher VEGFR-2 expression and higher MVCP could be localized by using PS parametric maps. These regions of hyperpermeability have been shown to be associated with insufficient blood flow and oxygen transport, resulting in tumor hypoxia³⁸; hence, identifying these in vivo could potentially help target and monitor treatment.

Limitations of the Study

One of the major limitations of any study involving image-guided biopsy specimens is correlation of imaging with surgical biopsy sites. We used a surgical navigation system and MR imaging for biopsy guidance and then matched the biopsy site with PCT maps as diligently as possible. To minimize this error, we excluded a significant number of patients (46.5%), mainly due to brain shift or poor coregistration/localization of the biopsy site during surgery. Placement of region of interest matching the biopsy site is also operator-dependent; thus, it is another limitation of the methodology. We also included 6 cases of oligodendrogliomas, which are known to have different biologic characteristics and higher CBV compared with astroglial tumors.³⁹ An additional limitation due to the small sample size is the possibility of low power to detect significant associations in the multiple regression analyses. However, given the very low correlation values (<0.20) found in these models, this would be of little concern.

Conclusions

Gliomas have complex and heterogeneous tumor vasculature; thus, different regions within a tumor may show different grades, aggressiveness, and treatment response based on heterogeneity of tumor angiogenesis. Perfusion imaging techniques including PCT can be used as a noninvasive in vivo alternative/adjunct to histologic evaluation and may be used to assess regional heterogeneity of tumor angiogenesis. Our study showed a strong correlation of tumor blood volume with MVD and of tumor vascular permeability with MVCP, suggesting that these vascular parameters may represent different aspects of tumor angiogenesis. Tumor blood volume could be a better predictor of mature tumor vessels, whereas

tumor permeability could be a better predictor of immature or leaky blood vessels and a more aggressive angiogenic phenotype that has a higher VEGF expression, as shown by correlation of VEGFR-2 immunoreactivity with PS estimates ($P = .071$) in the present study, which does not quite meet the statistical significance of .05. This in vivo correlation of various histologic angiogenesis markers with PCT parameters could be implemented in any perfusion imaging technique, including MR perfusion techniques, which can provide information about tumor blood volume and permeability. A better understanding of the immune-histologic basis for these imaging perfusion parameters will help improve their utility as quantitative imaging biomarkers, which is of utmost clinical importance, considering the increasing use of imaging in oncology and also increasing use of cytotoxic and antiangiogenic agents. Identifying tumors or regions within tumor with more aggressive angiogenic phenotypes either before treatment or during treatment could help alter the treatment for a better response. In the future, some of this information could also be translated into providing “compartmentalized therapy” (ie, treating different regions within a tumor with targeted combinations and dosages of therapy rather than treating the tumor as a whole).

References

- Folkman J. The role of angiogenesis in tumor growth. *Semin Cancer Biol* 1992;3:65–71
- Weidner N, Semple JP, Welch WR, et al. Tumor angiogenesis and metastasis: correlation in invasive breast carcinoma. *N Engl J Med* 1991;324:1–8
- Weidner N. Tumour vascularity as a prognostic factor in cancer patients: the evidence continues to grow. *J Pathol* 1998;184:119–22
- Fox SB. Tumour angiogenesis and prognosis. *Histopathology* 1997;30:294–301
- Tanaka F, Oyanagi H, Takenaka K, et al. Glomeruloid microvascular proliferation is superior to intratumoral microvessel density as a prognostic marker in non-small cell lung cancer. *Cancer Res* 2003;63:6791–94
- Wesseling P, Vandersteenhoven JJ, Downey BT, et al. Cellular components of microvascular proliferation in human glial and metastatic brain neoplasms: a light microscopic and immunohistochemical study of formalin-fixed, routinely processed material. *Acta Neuropathol* 1993;85:508–14
- Chaudhry IH, O'Donovan DG, Brenchley PE, et al. Vascular endothelial growth factor expression correlates with tumour grade and vascularity in gliomas. *Histopathology* 2001;39:409–15
- Brat DJ, Van Meir EG. Glomeruloid microvascular proliferation orchestrated by VPF/VEGF: a new world of angiogenesis research. *Am J Pathol* 2001;158:789–96
- Turetschek K, Preda A, Floyd E, et al. MRI monitoring of tumor response following angiogenesis inhibition in an experimental human breast cancer model. *Eur J Nucl Med Mol Imaging* 2003;30:448–55
- Aronen HJ, Gazit IE, Louis DN, et al. Cerebral blood volume maps of gliomas: comparison with tumor grade and histologic findings. *Radiology* 1994;191:41–51
- Griebel J, Mayr NA, de Vries A, et al. Assessment of tumor microcirculation: a new role of dynamic contrast MR imaging. *J Magn Reson Imaging* 1997;7:111–19
- Aronen HJ, Glass J, Pardo FS, et al. Echo-planar MR cerebral blood volume mapping of gliomas: clinical utility. *Acta Radiol* 1995;36:520–28
- Roberts HC, Roberts TP, Brasch RC, et al. Quantitative measurement of microvascular permeability in human brain tumors achieved using dynamic contrast-enhanced MR imaging: correlation with histologic grade. *AJNR Am J Neuroradiol* 2000;21:891–99
- Jackson A, Kassner A, Annesley-Williams D, et al. Abnormalities in the recirculation phase of contrast agent bolus passage in cerebral gliomas: comparison with relative blood volume and tumor grade. *AJNR Am J Neuroradiol* 2002;23:7–14
- Ellika SK, Jain R, Patel SC, et al. Role of perfusion CT in glioma grading and comparison with conventional MR imaging features. *AJNR Am J Neuroradiol* 2007;28:1981–87
- Jain R, Ellika SK, Scarpace L, et al. Quantitative estimation of permeability surface-area product in astroglial brain tumors using perfusion CT and correlation with histopathologic grade. *AJNR Am J Neuroradiol* 2008;29:694–700
- Weidner N. Current pathologic methods for measuring intratumoral microvessel density within breast carcinoma and other solid tumors. *Breast Cancer Res Treat* 1995;36:169–80
- Giangaspero F, Bigner SH, Kleihues P, et al. Pathology and genetics of tumors of the nervous system. In: Kleihues P, Cavenee WK, eds. *World Health Organization Classification of Tumours*. Lyon, France: IARC; 2000:10–54
- Kleihues P, Burger PC, Scheithauer BW. The new WHO classification of brain tumors. *Brain Pathol* 1993;3:255–68
- Leon SP, Folkert RD, Black PM. Microvessel density is a prognostic indicator for patients with astroglial brain tumors. *Cancer* 1996;77:362–72
- Assimakopoulou M, Sotiropoulou-Bonikou G, Maraziotis T, et al. Microvessel density in brain tumors. *Anticancer Res* 1997;17:4747–53
- Kleihues P, Soylemezoglu F, Schauble B, et al. Histopathology, classification, and grading of gliomas. *Glia* 1995;15:211–21
- Weidner N. Intratumor microvessel density as a prognostic factor in cancer. *Am J Pathol* 1995;147:9–19
- Kleihues P, Burger PC, Plate KH, et al. Glioblastoma. In: Kleihues P, Cavenee WK, eds. *Pathology and Genetics: Tumors of the Nervous System*. 2nd ed. Lyon, France: IARC; 2000:88–89
- Ferrara N. Vascular endothelial growth factor: molecular and biological aspects. *Curr Top Microbiol Immunol* 1999;237:1–30
- Ferrara N, Davis-Smyth T. The biology of vascular endothelial growth factor. *Endocr Rev* 1997;18:4–25
- Veikkola T, Alitalo K. VEGFs, receptors and angiogenesis. *Semin Cancer Biol* 1999;9:211–20
- Dvorak HF, Brown LF, Detmar M, et al. Vascular permeability factor/vascular endothelial growth factor, microvascular hyperpermeability, and angiogenesis. *Am J Pathol* 1995;146:1029–39
- Shweiki D, Neeman M, Itin A, et al. Induction of vascular endothelial growth factor expression by hypoxia and by glucose deficiency in multicell spheroids: implications for tumor angiogenesis. *Proc Natl Acad Sci U S A* 1995;92:768–72
- Jackson A. Imaging microvascular structure with contrast enhanced MRI. *Br J Radiol* 2003;76(spec no 2):S159–73
- Risau W. Mechanisms of angiogenesis. *Nature* 1997;386:671–74
- Bicknell RJ, Lewis CE, Ferrara N. The role of vascular endothelial growth factor in the regulation of blood vessel growth. In: Bicknell RJ, Lewis CE, Ferrara N, eds. *Tumour Angiogenesis*. Oxford, UK: Oxford University Press; 1997:185–99
- Law M, Yang S, Babb JS, et al. Comparison of cerebral blood volume and vascular permeability from dynamic susceptibility contrast-enhanced perfusion MR imaging with glioma grade. *AJNR Am J Neuroradiol* 2004;25:746–55
- Mills SJ, Patankar TA, Haroon HA, et al. Do cerebral blood volume and contrast transfer coefficient predict prognosis in human glioma? *AJNR Am J Neuroradiol* 2006;27:853–58
- Maia AC Jr, Malheiros SM, da Rocha AJ, et al. MR cerebral blood volume maps correlated with vascular endothelial growth factor expression and tumor grade in nonenhancing gliomas. *AJNR Am J Neuroradiol* 2005;26:777–83
- Cao Y, Nagesh V, Hamstra D, et al. The extent and severity of vascular leakage as evidence of tumor aggressiveness in high-grade gliomas. *Cancer Res* 2006;66:8912–17
- Karathanasis E, Chan L, Karumbaiah L, et al. Tumor vascular permeability to a nanoprobe correlates to tumor-specific expression levels of angiogenic markers. *PLoS One* 2009;4:e5843
- Matsumoto S, Yasui H, Batra S, et al. Simultaneous imaging of tumor oxygenation and microvascular permeability using Overhauser enhanced MRI. *Proc Natl Acad Sci U S A* 2009;106:17898–903. Epub 2009 Oct 6
- Lev MH, Ozsunar Y, Henson JW, et al. Glial tumor grading and outcome prediction using dynamic spin-echo MR susceptibility mapping compared with conventional contrast-enhanced MR: confounding effect of elevated rCBV of oligodendrogliomas [corrected]. *AJNR Am J Neuroradiol* 2004;25:214–21