



Get Clarity On Generics

Cost-Effective CT & MRI Contrast Agents

**FRESENIUS
KABI**

[WATCH VIDEO](#)

AJNR

Nodular fasciitis as a vascular neck mass.

R A Koenigsberg, S Faro, X Chen and F Marlowe

AJNR Am J Neuroradiol 1996, 17 (3) 567-569

<http://www.ajnr.org/content/17/3/567>

This information is current as
of August 22, 2025.

Nodular Fasciitis as a Vascular Neck Mass

Robert A. Koenigsberg, Scott Faro, Xiaoli Chen, and Frank Marlowe

Summary: Nodular fasciitis falls within the benign spectrum of fibrous soft-tissue tumors. We present a case of nodular fasciitis in the supraclavicular fossa in which an unusual angiographic presence of neovascularity is shown.

Index term: Neck, abnormalities and anomalies

Nodular fasciitis is a common, benign, soft-tissue abnormality of fibrous tissue origin. A few reports in the literature have described the cross-sectional imaging characteristics of this entity (1, 2). Previous descriptions of the imaging characteristics of this process suggest that it is avascular (1). We report a case of nodular fasciitis that had the appearance of a vascular supraclavicular mass.

Case Report

A 28-year-old man had a soft-tissue mass in the right supraclavicular region. It was firm, nontender, and mobile. The mass had reportedly been present for approximately 1 month, and was progressively enlarging. A contrast-enhanced computed tomography scan through the level of the thoracic inlet showed a rounded, hyperdense mass adjacent to and poorly distinguished from the scalene musculature (Fig 1A). A coronal T1-weighted magnetic resonance (MR) image showed the rounded mass to be isointense with skeletal muscle (Fig 1B). The mass showed heterogeneous but increased signal on a T2-weighted image (Fig 1C), similar to regional venous structures, which prompted evaluation with Doppler sonography. This study showed low-level vascularity within a solid, echogenic mass (Fig 1D). Angiography confirmed intense vascularity within the lesion supplied by a single-branch vessel from the thyrocervical trunk, which was not embolized (Fig 1E). The mass was completely excised surgically. A pathologic specimen showed a loose array of spindly cells with a tissue culture quality accompanied by a small number of scattered lymphocytes, macrophages,

and red blood cells (Fig 1F), consistent with the pathologic diagnosis of nodular fasciitis.

Discussion

Nodular fasciitis is a soft-tissue mass that is a benign tumorlike fibroblastic proliferation (3–5). This entity is also known as subcutaneous pseudosarcomatous fibromatosis, infiltrative fasciitis, or proliferative fasciitis, and histologically it consists of a noncapsulated, relatively well circumscribed mass composed of plump immature fibroblasts. It represents the benign form of a spectrum of lesions of fibroblast origin. Other benign lesions of fibroblastic origin include congenital generalized fibromatosis, fibrous hamartoma of infancy, palmar and plantar fibromatosis, and musculoaponeurotic fibromatosis (6). These benign lesions may be reactive or inflammatory processes, but their pathogenesis is unknown. The intermediate, well-differentiated, low-grade nonmetastasizing fibrosarcoma, also known as aggressive fibromatosis, and the most aggressive poorly differentiated fibrosarcomas represent the malignant end of the spectrum of fibrous lesions (4–6).

Imaging of benign fibrous lesions typically reveals a smoothly margined soft-tissue mass that may enhance with contrast material. The MR imaging features may help delineate the extent of the lesion, but the signal characteristics generally are nonspecific. In this case, the increased T2 signal was most likely caused by the fluid-filled mucoid spaces. The premise that high T2 signal was due to flow-related enhancement was thought to be less likely, owing to the relative paucity of vascular channels, as shown

Received January 5, 1995; accepted after revision August 1.

From the Departments of Radiological Sciences (R.A.K., S.F.), Pathology (X.C.), and Otorhinolaryngology, The Medical College of Pennsylvania, Philadelphia.

Address reprint requests to Robert A. Koenigsberg, DO, Department of Radiological Sciences, The Medical College of Pennsylvania, 3300 Henry Ave, Philadelphia, PA 19129.

AJNR 17:567–569, Mar 1996 0195-6108/96/1703-0567 © American Society of Neuroradiology

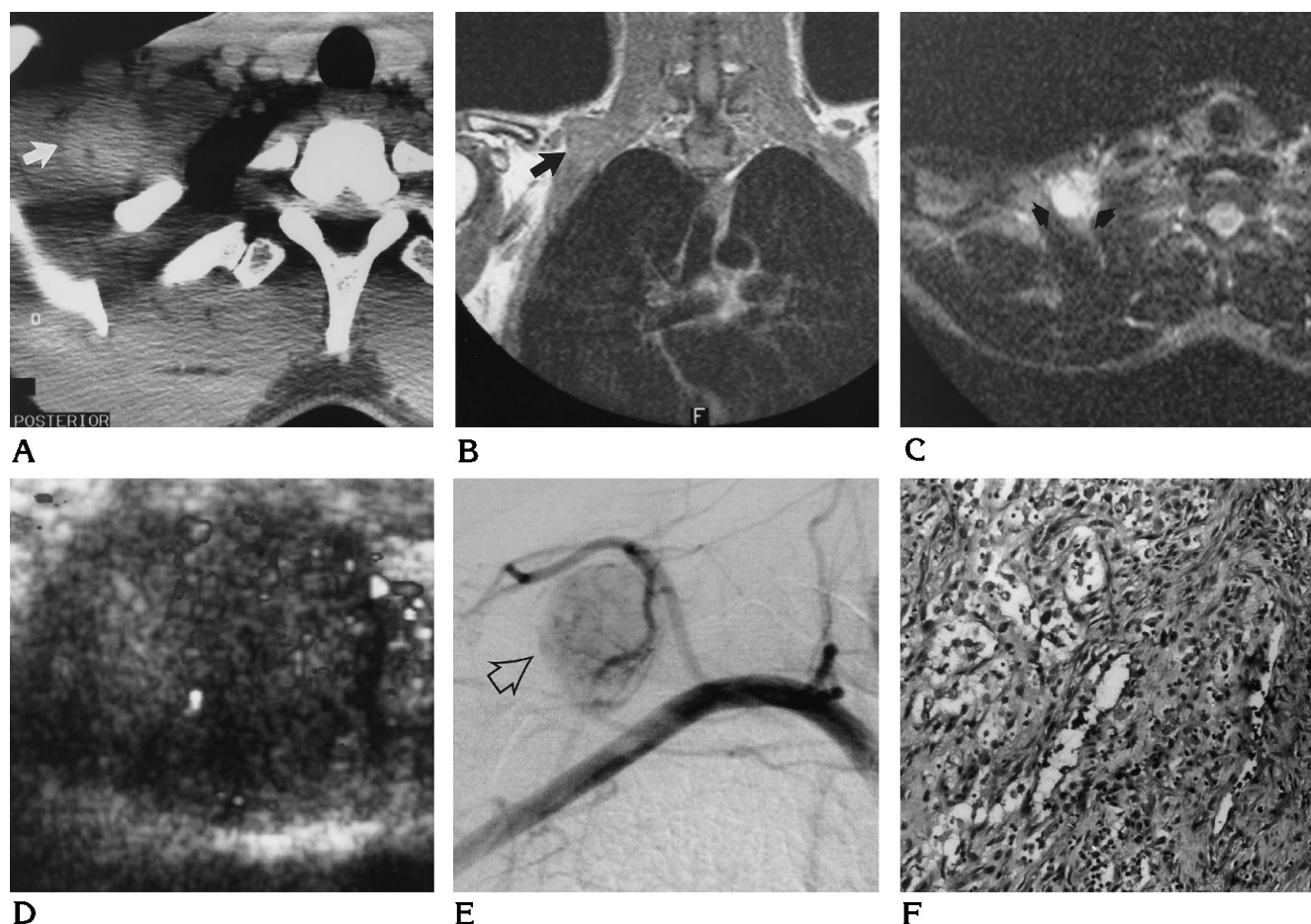

Fig 1. A 28-year-old man with a soft-tissue mass in the right supraclavicular region.

A, Contrast-enhanced computed tomography scan at the level of the thoracic inlet shows a rounded, hyperdense mass (arrow) adjacent to the scalene musculature.

B, Coronal T1-weighted MR image (733/20 [repetition time/echo time]) shows a rounded mass (arrow) isointense with skeletal muscle.

C, Axial T2-weighted MR image (2550/100) reveals a rounded mass (arrows) with hyperintensity similar to regional venous structures.

D, Black-and-white print of a color Doppler sonogram shows low-level vascularity within a solid, hypoechoic mass.

E, Digital subtraction subclavian angiogram reveals neovascularity within a rounded tumor blush (arrow).

F, Photomicrograph shows a loose array of spindle cells, mucoid pools, scattered inflammatory cells, and microhemorrhage (hematoxylin-eosin; magnification $\times 125$).

histologically. Tumor margin irregularity may suggest a more aggressive lesion. Clinically, complete surgical cure is frequently obtained in the benign lesions, whereas there is a high post-operative recurrence rate in aggressive fibromatosis. Rarely do these lesions metastasize.

Nodular fasciitis is most commonly found in the subcutaneous tissues, although it may be located intramuscularly or within the fascial soft-tissue planes. Nodular fasciitis is most commonly encountered in the upper extremities and trunk; it is less frequently seen in the head

and neck, lower extremities, or other locations (1). As demonstrated in this case, neovascularity encountered in these fibrous lesions is non-specific and does not necessarily suggest malignancy.

References

1. Meyer CA, Kransdorf MJ, Jelinek JS, Moser RP. MR and CT appearance of nodular fasciitis. *J Comput Assist Tomogr* 1991;15: 276-279

2. Frei S, de Lange E, Fechner RE. Case report 690: nodular fasciitis of the elbow. *Skeletal Radiol* 1991;20:468-471
3. Van Royen C, Wackens G, Goossens A. Nodular fasciitis in a temporomandibular joint. *Int J Oral Maxillofac Surg* 1993;22:168-170
4. Montgomery EA, Meis JM. Nodular fasciitis: its morphologic spectrum and immunohistochemical profile. *Am J Surg Pathol* 1991;10:942-948
5. Oshiro Y, Fukuda T, Tsuneyoshi M. Fibrosarcoma versus fibromatoses and cellular nodular fasciitis: a comparative study of their proliferative activity using proliferating cell nuclear antigen, DNA flow cytometry, and p53. *Am J Surg Pathol* 1994;18:712-719
6. Kyriakos M. Tumors and tumorlike conditions of the soft tissue. In: Kissane J, ed. *Anderson's Pathology*, 9th ed. St. Louis: Mosby, 1990;1838-1860